Color Atlas the Laparoscopy

Chapter | History of Laparoscopy

Chapter | History of Laparoscopy

Editor: Dr. Hiwa Omer Ahmed Assistant Professor, Department of Surgery College of Medicine , University of Sulemani Copyright © 2008 University of Sulemani-Sulemani city –Kurdistan Iraq All rights preserved for University of Sulemani. This book is protected by copyright, No part of this book may be reproduced in any form or by any means, including photocopy or utilized by any information storage and retrieval system without written permission from the University of Sulemani Printed in Sulemani-Kurdistan-Iraq

Ahmed, Hiwa Omer Color Atlas of Laparoscopy Includes key references and index ISBN

Color Atlas Of Laparoscopy

Hiwa Omer Ahmed

Clinical Assistant Professor of Surgery ,Department of Surgery, Member of European Association of Endoscopic Surgery College of Medicine ,University of Sulemani, Sulemani,Kurdistan, Iraq

First Edition 2008

Printed on the Expense of the University of Sulaimani

Chapter | History of Laparoscopy

Preface

The sphere of surgery is ever changing, one of the major changes at the end of thetIntieth century was minimally invasive surgery, especially endocopic surgery, including laparoscopy.

Now endocopic procedures enter most fields of surgery, both in urgent and elective conditions. Generally, over the last few decades, it gained international acceptance, and became a point of interest for surgeons and gynecologists .It helped in improving patient care, with shorter stay in hospital, shorter period of absence from family and work. I thought of an illustrated manual of Laparoscopy to make understanding of the procedure easier for the students and doctors, made them more familiar with laparoscopic equipments and instruments. The result was this colored atlas of laparoscopy, I hope that itwill be beneficial for our students and colleagues.

Color Atlas the Laparoscopy

Chapter | History of Laparoscopy

Chapter | History of Laparoscopy

1. History & Development	1
2. Laparoscopic Equipments &	
Instruments	31
3. Anesthesia	141
4. Laparoscopy in general	161
5. Diagnostic Laparoscopy	183
6. Laparoscopic procedures	213
7. Complications	343
CONTENTS	

Index

Chapter | History of Laparoscopy

Color Atlas the Laparoscopy

VII

AKNOWLEDGMENTS

I am indebted to two of the pioneers of laparoscopy from France, who passed on their experience of laparoscopy and gave advice and help. They are Dr. G.F. Begin (Chirurgie generale et eshetique Dijon / France) and Dr. David Nocca (CHU) de Montepellier St. Eloi / France) ,who taught me the basic techniques of minimally invasive surgery specially laparoscopy for obesity, at European Surgical Institute in 2006.

I would like to thank Stortz Company for kindly allowing me to use the pictures of their products for illustration in this Atlas.

I would have never been able to publish this atlas without help and funding of university of Sulemani -Committee of Edition ad Translation.

I appreciate the help of our anesthetic colleague Dr.Aamir Murad Xudadad, who contributed the chapter on preoperative preparation and anesthesia

Chapter | History of Laparoscopy

Chapter | History of Laparoscopy

laparoscopy may help in better imagination and perception of the procedures. This book is the result; I hope that it will be of value to students and to our colleagues learning laparoscopy.

Assistant Professor Dr. Hiwa Omer Ahmed

IX

INTRODUCTION

Early in 2002 I started Laparoscopic surgery in Sulemani city in Sulemani Teaching Hospital, next year gynecologists started laparoscopic surgery in Sulemni Maternity hospital.It is worthy to mention that Dr Dler Nuri Rashid was practicing diagnostic gynecological laparoscopy using old system without aVideo or an automatic insufflators, many years before above mentioned date.

The first Private Laparoscopic Hospital in Sulemani was Hatwan Private Hospital opened on 14th July 2004.

Presence of laparoscopic facilities, in these hospitals, increasing awareness of patients of their wellbeing and good results of laparoscopic surgery changes the attitude of both surgeons and patients from open to laparoscopic surgery: specially for cholecystectomy, appendectomy, liver and pancreatic biopsy, explorative laparoscopy for undiagnosed abdominal pain , ovarian pathology and investigation for infertility.

All the knowledge of laparoscopy could not be gained from one text book that adds to the difficulties for beginners in the field, especially in the imagination of the procedure; therefore, we felt that a colored atlas of

Chapter | History of Laparoscopy

1

Chapter | History of Laparoscopy

Color Atlas the Laparoscopy

HISTORY



Chapter | History of Laparoscopy

Access to body cavities in order to undertake surgical procedures by other means than making a large incisions has been a technique waiting for its time. Laparoscopy is the technique of the new millennium

3

erations. This is a for doing most of abdc form of Minimally Invariance and gery and it is one of the most significant advancement of Surgery which took place in the 20th century. Currently, Minimal Access Surgery is the broad umbrella under which all endoscopic surgeries are placed.

Laparoscopic surgical techniques are being applied to a growing number of surgical procedures. Patients are attracted to the reduced pain and faster recovery associated with the procedures, and surgeons are finding that laparoscopic surgery matches traditional open procedures in terms of effectiveness

Translated from the Greek, "Laparoscopy" means examination of the abdomen with a scope, which is also known as an Endoscope. An Endoscope in the bladder is cystoscopy and in the uterus is hysteroscopy and so on. The other terms loosely used are key-hole surgery and laser surgery.

HISTORY

2

Surgery is the first and the highest division of the healing art, pure in itself, perpetual in its applicability, a working product of heaven and sure of fame on earth" - Sushruta (400 B.C.)



Chapter | History of Laparoscopy Chapter | History of Laparoscopy

1806, Philip Bozzini, built an instrument that could be introduced in the human body to visualize the internal organs. He called this instrument "LICHTLEITER"



5

. Bozzini used an alun ibe to visualize the genitourinary tract. The, ...uminated by a wax candle, had fitted mirrors to reflect images.

1853, Antoine Jean Desormeaux, a French surgeon first introduced the 'Lichtleiter" of Bozzini to a patient. For many surgeons he is considered as the "Father of Endoscopy".

1867, Desormeaux, used an open tube to examine the genitourinary tract, combining alcohol and turpentine with a flame in order to generate a brighter, more condensable beam of light.



Explaining laparoscopic surgery is best accomplished by comparing it to traditional surgery. With traditional or 'open' surgery, the surgeon must make an incision that exposes the area of the body to be operated on. Until a few years ago, opening up the body was the only way a surgeon could perform the procedure. Now, laparoscopy eliminates the need for a large incision. Instead, the surgeon uses a

4

laparoscope, a thin to ike instrument that provides interior view.... body. The earliest recorded references to endoscopy date to ancient times with Hippocrates.

In his description there is explanation of rectum examination with a speculum. Moreover, Hippocrates treated these life-threatening conditions with minimally invasive approaches.

1585, Aranzi was the first to use a light source for an endoscopic procedure, focusing sunlight through a flask of water and projecting the light into the nasal cavity

1706, The term "trocar," was coined in 1706, and is thought to be derived from trochartor troise-quarts, a three-faced instrument consisting of a perforator enclosed in a metal cannula.

Chapter | History of Laparoscopy

1869, Commander Pantaleoni used a modified cystoscope to cauterize a hemorrhagic uterine growth. Pantaleoni thus performed the first diagnostic and therapeutic hysteroscopy

1901, Dimitri Ott, a Petrograd gynecologist wore head mirrors to reflect light and augment visualization and used access technique in which a speculum was

7

introduced through an ir the prior fornix in a pregnant woman.

1901, The first experimental laparoscopy was performed in Berlin in 1901

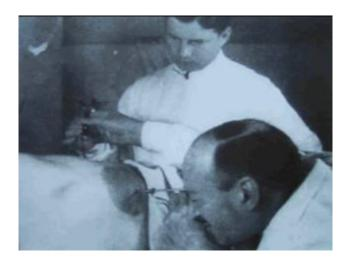

6

1868, Kussmaul first ied the esophagogastroscopy un a professional sword swalloIr, initiating efforts at instrumentation of the gastrointestinal tract. Mikulicz and Schindler, hoIver, are credited with the advancement of gastroscopy



Chapter | History of Laparoscopy

1911, Bertram M. Bernheim, from Johns Hopkins Hospital introduced first laparoscopic surgery to the United States. He named the procedure of minimal access surgery as "organoscopy". The instrument used

9

was a proctoscope of inch diameter and ordinary light for illumin used.

1911, H.C. Jacobaeus, again coined the term "laparothorakoskopie" after using this procedure on the thorax and abdomen. He used to introduce the trocar inside the body cavity directly without employing a pneumoperitoneum.

1918, O. Goetze, developed an automatic pneumoperitoneum needle characterized for its safe

by German surgeon Georg Kelling, who used a cystoscope to peer into the abdomen of a dog after first insufflating it with air. Kelling also used filtered atmospheric air to create a pneumoperitoneum, with the goal of stopping intra-abdominal bleeding (Ectopic pregnancy, bleeding ulcers, and pancreatitis) but these studies did not find any response or

8

supporters. Kelling a high-pressure ed insufflation of the abusining cavity, a technique he called the "Luft-tamponade" or "air-tamponade".

1910, H.C. Jacobaeus of Stockholm published a discussion of the inspection of the peritoneal, pleural and pericardial cavity.



Chapter | History of Laparoscopy Chapter | History of Laparoscopy

approach. He used laparoscopy as a diagnostic method for liver and gallbladder disease.

11



1934, John C. Ruddock, an American surgeon described laparoscopy as a good diagnostic method, many times, superior than laparotomy. John C. Ruddock used the instrument for diagnostic laparoscopy which consisted a built-in forceps with electro coagulation capacity.



10

introduction to the per

vity.

The next decade and a half saw an interruption of technological advances and a lack of any substantial development in endoscopy due to World War I.

1920, Zollikofer of Switzerland discovered the benefit of CO2 gas to use for insufflation, rather than filtered atmospheric air or nitrogen.

1929, Heinz Kalk, a German gastroenterologist developed a 135 degree lens system and a dual trocar.



Chapter | History of Laparoscopy

1938, Janos Veress of Hungary developed a specially designed spring-loaded needle. Interestingly, Veress did not promote the use of his Veress needle for laparoscopy purposes. He used veress needle for the induction of pneumothorax. Veress needle is the most important instrument today to create pneumoperitoneum. Veress needle consists of an outer cannula with a beveled needle point for cutting through tissues. Inside the cannula of verses needle is an inner stylet, stylet is loaded with a spring that spring forward in response to the sudden decrease in pressure encountered upon crossing the abdominal wall and entering the peritoneal cavity.

13



1936, Boesch of Switz first laparoscopic tubal

credited for doing the tion



12

Chapter | History of Laparoscopy

1944, Raoul Palmer, of Paris performed gynaecological examinations using laparoscopy and placing the patients in the Trendelenberg position, so air could fill the pelvis. He also stressed the importance of continuous intra-abdominal pressure monitoring during a laparoscopic procedure.

1953, The rigid rod lens system was discovered by Professor Hopkins. The credit of videoscopic surgery goes to this surgeon who has revolutionized the concept by making this instrument.

15

1960, Kurt Semm, a (gynaecologist, who invented the automatic mountaior. His experience with this new device was published in 1966. Although not recognized in his own land, on the other side of the Atlantic, both American physicians and instrument makers valued the Semm's insufflator for its simple application, clinical value, and safety.



1939, Richard W. Telinde, tried to perform an endoscopic procedure by a culdoscopic approach, in the lithotomy position. This method was rapidly abandoned because of the presence of small intestine.

1939, Heinz Kalk published his experience of 2000 liver biopsies performed using local anaesthesia without mortality.

14



Chapter | History of Laparoscopy

17

1973, Gaylord D. Alexal loped techniques of safe local and general anacsthesia sitable for laparoscopy.



1960, British Gynaecologist Patrick Steptoe adapted the techniques of sterilization by two puncture technique.

1966, Kurt Semm introduced an automatic insufflation device capable of monitoring intraabdominal pressures. This reduced the dangers

16

associated with insul safer laparoscopy.

the abdomen and alloId

1970, Gynaecologists had embraced laparoscopy and thoroughly incorporated the technique into their practice. General surgeons, despite their exposure to laparoscopy remained confined to traditional open surgery.

1972, H.Coutnay Clarke first time shold laparoscopic suturing technique for hemostasis.



Chapter | History of Laparoscopy Chapter | History of Laparoscopy

device of similar design to a standard cannula but attached to an olive-shaped sleeve was developed by Hasson. This sleeve would slide up and down the shaft of the cannula and would form an airtight seal at the fascial opening. In addition, the sharp trocar was replaced by a blunt obturator. This cannula is held in place by the use of stay sutures passed through the fascial edges and attached to the body of the cannula.

1980, In United Kingdom Patrick Steptoe, started to perform laparoscopic procedures.

19

1983, Semm, a German gist, performed the first laparoscopic append.

1985, The first documented laparoscopic cholecystectomy was performed by Erich Mühe in Germany in 1985.

1987, Ger reported first laparoscopic repair of inguinal hernia using prototype stapeler.

1987, Phillipe Mouret, has got the credit to perform the first laparoscopic cholecystectomy in Lyons, France using video technique. Cholecystectomy is the laparoscopic procedure which revolutionized the general surgery.



1977, First Laparoscopic assisted appendicectomy was performed by Dekok. Appendix was exteriorized and ligated outside.

1977, Kurt Semm first time demonstrated endoloop suturing technique in laparoscopic surgery.

18



1978, Hasson introduced an alternative method of trocar placement. He proposed a blunt minilaparotomy which permits direct visualization of trocar entrance into the peritoneal cavity. A reusable

Chapter | History of Laparoscopy Chapter | History of Laparoscopy

1989, Reddick and Olsen reported that CBD injury after laparoscopic cholecystectomy is 5 times that with conventional cholecystectomy. As a result of this report USA government announced that surgeons should do at least15 laparoscopic cholecystectomy

21

under supervision befc alloId to do this procedure on their own.

1990, Bailey and Zucker in USA popularized laparoscopic anterior highly selective vagotomy combined with posterior truncal vagotomy.

1988, Harry Reich performed laparoscopic lymphadenectomy for treatment of ovarian cancer.

20

1989, Harry Reich hysterectomy using demonstrated staples laparoscopic hysterectomy.

d first laparoscopic dessication; later he finally sutures for



Chapter | History of Laparoscopy

23

REFERENCES

* Guthrie D. A History of Medicine. Philadelphia: JB Lippincott Co., 1946; 57.

* Kutumbiah P. The Evolution of Scientific Medicine. Madras, India: Orient Longman, 1971; 111.

* Stubbs SGB, Bligh EW. Sixty Centuries of Health and Physick. London: Sampson, Low, Marston & Co, Ltd., ND; 58.

* Cullen W. First Lines of the Practice of Physic. Edinburgh: William Creech, 1777; #XXXVII: 28.

* Hippocrates (Coar T, trans). The Aphorisms of Hippocrates: with a Translation into Latin and English. London: AJ Valpy, 1822; 223-24.

22

1994, A robotic a designed to hold the telescope with the improving safety and reducing the need of source camera operator.

1996, First live telecast of laparoscopic surgery performed remotely via the Internet.

Chapter | History of Laparoscopy

Chapter | History of Laparoscopy

Endoscopic Surgery. Boston: Mosby Year Book, Inc., 1991;1-9.

* Saleh JW. Laparoscopy. Philadelphia: WB Saunders Co., 1988; vii-viii.

* Lanfranco AR, Castellanos AE, Jaydev MD, Desai P, Meyers MD. Robotic surgery: a current perspective

25

* Philipi CJ, Fitzgibbons no GM. Historical Review: Diagnostic Lapa..., o Laparoscopic Cholecystectomy and Beyond. In: Zucker KA, ed. Surgical Laparoscopy. St.Louis, MO: Quality Medical Publishing, Inc., 1991; 3-21.

* Berci G. History of Endoscopy. In: Berci G, ed., Endoscopy. NY: Appleton-Century-Crofts, 1976; xixxxiii.

* Coakley D. The Irish School of Medicine: Outstanding Practitioners of the 19th Century. Dublin, Ireland: Townhouse Pub., 1988; 112-14.

*. Haubrich WS. History of Endoscopy. In: Sivak MV, ed. Gastroenterologic Endoscopy. Philadelphia, PA: WB Saunders Co., 1987; 2-19.

* Celsus (Spencer WG, trans). De Medicina. London: Harvard University Press 1979; Book VII, Chap.15. * Galen (Green RM, trans). A Translation of Galen's Hygiene (De Sanitate Tuenda). Springfield, Illinois: Charles C. Thomas, 1951; Book I, Chap. III,:9-10.

* Michael Servetus (O'Malley CD, trans).Christianismi Restitutio and Other Writings.Birmingham: The Classics of Medicine Library, 1989; 115.

* Hippocrates Adam of Hippocrates. Lond 1849; 820-21.

). The Genuine Works Sydenham Society.

* Benton P, Hewlett JH. Surgery Through the Ages: A Pictorial Chronical. NY: Hastings House Pub., 1944; 31.

* RassIiler J, Zeeman O, Schulze M, Tebr D, Hatzinger M, Frede T. Laparoscopic versus open radical prostatectomy: a comparative study at a single institution

* Organ CH. Historical Contributions to Gasless Laparoscopy. In Smith RS and Organ CH, eds., Gasless Laparoscopy with Conventional Instruments: The Next Phase in Minimally Invasive Surgery. San Francisco: Norman Pub., 1933; 1-10.

* Gunning JE, RosenzIig BA. Evolution of Endoscopic Surgery, In White RA, Klein SR (eds.):

Chapter | History of Laparoscopy

Chapter | History of Laparoscopy

* Dubois F, Icard P, Berthelot G et al. Celioscopic cholecystectomy: preliminary report of 36 cases. Ann Surg 1990; 211:60-2.

* Reddick EJ, Olsen DO. Laparoscopic laser cholecystectomy: a comparison with nonlaparoscopic cholecystectomy. Surg Endosc 1989; 3:131-3.

* Soper NJ. Laparoscopic cholecystectomy. Curr Prob Surgery 1991; 28:583-655.

27

* Altemeier WA, Giuseffi J, Hoxworth PI. Treatment of extensive prolapse of rectum in aged and debilitated patients. Arch Surg 1952; 65:72.

* Altemeier WA, Cuthbertson, WR, SchoIngerdt C, Hunt J. Nineteen years' experience with the one-stage perineal repair of rectal prolapse. Ann Surg 1971; 173:993-1001.

* DeKok H. A new technique for resecting the noninflamed not-adhesive appendix through a minilaparotomy with the aid of a laparoscope. Arch Chir Neerl 1977; 29:195-7. * Thompson CJ. The History and Evolution of Surgical Instruments. NY: Schuman's,1942; 89-93.

* Bernheim BM. Organoscopy. Ann Surg 1911; 53:764.

* Nadeau OE, Kampmeier OF. Endoscopy of the abdomen: Abdominoscopy. A Preliminary study,

26

including a summa literature and description of the technique. $S_{u_{5}} \sim_{J} \dots col$ Obstet 1925; 41:259.

* Semm K (Friederich ER, trans). Operative Manual for Endoscopic Abdominal Surgery. Chicago: Year Book Medical Pub., Inc., 1987; 5-15, 61-75.

* Hasson HM. Open laparoscopy vs. closed laparoscopy: A comparison of complication rates. Adv Planned Parenthood 1978; 13:41-50.

* Lightdale CJ. Laparoscopy and biopsy in malignant liver disease. Cancer 1982 (Suppl11):2672-5.

* Warshaw AC, Tepper JE, Shipley WU. Laparoscopy in staging and planning therapy for pancreatic cancer. Am J Surg 1986; 151:76-80.

Chapter | History of Laparoscopy

* Senagore AJ, Luchtfeld MA, Mackeigan JM, Mazier WP. Open colectomy vs. laparoscopic colectomy: Are there differences? Am Surgeon 1993; 59:549-53.

* Falk PM, Beart RW, Ixner SD, et al. Laparoscopic colectomy: A critical appraisal. Dis Colon Rectum 1993; 36:28-34.

* Society of Gastrointestinal Endoscopic Surgeons Committee on Credentialing. Granting of Privileges for Laparoscopic (Peritoneoscopic) General Surgery, January 1992.

29

* Dent TL, Forde KA, G Training and Credentialing: Who Should represent the Quality of Endoscopic Surgery? In Schrock TR, ed., Insights Today: Endosurgery for the 90's. Little Falls, NJ: Health Learning Systems, Inc., 1992; 1-8.

* Herrell SD, Smith JA. Laparoscopic and robotic radical prostatectomy: what are the real advantages? BJU Int 2005; 95: 3-4

* Forde KA. Hospital Credentialing. In: Ballantyne GH, Leahy PF, Modlin IM. Laparoscopic Surgery. Philadelphia: WB Saunders Company, 1994; 686-690. * Semm K. Endoscopic appendicectomy . Endoscopy 1983; 15:59-64.

* Schreiber J. Early experience with laparoscopic appendectomy in women. Surg Endosc 1987;1:211-16.

* Whitworth CM, Whitworth PW, Sanfillipo J, Polk HC. Value of diagnostic laparoscopy in young women with possible appendicitis. Surg Gynecol Obstet 1988;107:187-90.

28

* Fowler DC, White SA. Brief clinical report:Laparoscopic-assisted sigmoid resection. Surg Laparosc Endosc 1991; 1:183-8.

* Corbitt JD. Preliminary experience with laparoscopic-guided colectomy. Surg Laparosc Endosc 1992; 2:79-81.

* Phillips EH, Franklin M, Carroll BJ et al. Laparoscopic colectomy. Ann Surg 1992; 216(6): 703-7.

Color Atlas the Laparoscopy

Chapter | History of Laparoscopy

Chapter | History of Laparoscopy

30

Chapter || Equipments and Instruments.doc

Chapter || Equipments and Instruments.doc

31



33

۲, ۱: Equipme

In the Operative room (OK), we need the following equipments;

- Solution Control Co
- laparoscopic equipments, in a trolley, composing of;
 *Monitor and Video System
 *Camera receiver
 - *Light Source
 - * Coagulation, cutting machine.
 - * CO, insufflators
 - * Suction, Irrigation unit

۲,۱,۱: Video system

۲, ۱, ۱, ۱: Camera



Laparoscopic trolley

Chapter || Equipments and Instruments.doc

۲,۱,۱,۲: Camera receiver

A sophisticated a 35 colored pictures t lored or colored near normal pictu 1 the trolley, o which the camera will be connected



۲,۱,۲: Light source

A high intensity cold light source such as xenon or a halide is required to provide sufficient light, which gives near normal colors and abolishes the shadow of the instruments



Camera receives the images from the telescope and displays it via the video system on both monitors'. It attaches over the laparoscope eyepiece and in some cases it is an integral part of the scope. Cameras vary in sensitivity and image identification according to the number of 34 ups; a single chip camera has a rese to lines per inch.



While a three chip resolves images to **v**•• lines per inch.



Chapter || Equipments and Instruments.doc

Chapter || Equipments and Instruments.doc

۲,۱,۳: Telescope

It is a slender multi rigid lens system, either • or \•mm in diameter and *• cm in length with different angle. Usually we use either • or *• angle scope.

۲, ۱, ۳: Light cable 36

A sheath containing of fiber optics to transmit the light from the light source to the telescope

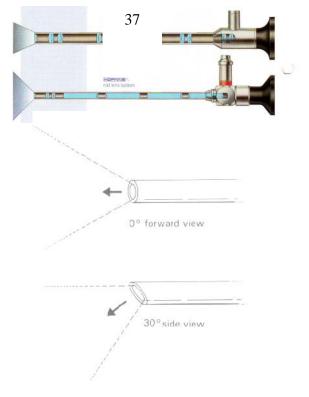



Chapter || Equipments and Instruments.doc

۲,۱,٤: Monitors

A light resolution monitor should be compatible with the camera, for single chip camera a standard $\leq \infty$ line

per inch monitor is adequate. The larger the monitor, the clearer the image

39

front of the surge unnecessary effor the assistant. er to save time and of the surgeon or



We need two monitors first in front of the camera man and or assistant and second in



Chapter || Equipments and Instruments.doc

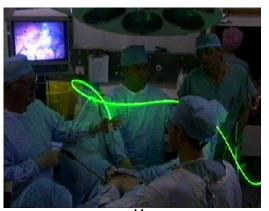

3. Ultrasonic coagulation, cutting machine called Harmonic



۲, ۱, ٥: Coagu¹

This party may be of are;

be, chronologically they

1. Electric coaganation, cutting machine



2. Laser coagulation, cutting machine

Chapter || Equipments and Instruments.doc

Chapter || Equipments and Instruments.doc

4. Ligasure coa 42 cutting machine which is just electr ation, cutting machine, with special range h and special hand instruments which is merino- regulating negatively feed backing the machine to stop in certain temperature



43

Chapter || Equipments and Instruments.doc

Controlled pressure insufflation of the peritoneal cavity is used to achieve the necessary work space for laparoscopic surgery by distending the antero-lateral abdominal wall and depressing the hollow organs and soft tissues. Carbon dioxide is the preferred gas because it does not support combustion, it is very soluble which reduces the risk of gas embolism, and is cheap.

Automatic insufflators allow the surgeon to preset the insufflating pressure, and the device supplies gas until the required intra-abdominal

pressure is reached. Th itor activates and 45 delivers gas automatic the intra-abdominal pressure falls because ape or leakage from the ports. The required or pressure and flow can be set exactly using jog keys and digital displays. Insufflation pressure can be continuously varied from 0 to 30 mm Hg; total gas flow volumes can be set to any value in the range 0-9.9 Patient safety is ensured by optical and acoustic alarms as well as several mutually independent safety circuits. The detail function and quadro-manometric indicators of insufflator is important to understand safety point of view. The important indicators of insufflators are preset pressure, actual pressure, flow rate and total gas used.

44

$Y, Y, T : CO_{Y}$ is ators

The Electronic CO2 Laproflattor is a general purpose insufflation unit for use in laparoscopic examinations and operations.



Chapter || Equipments and Instruments.doc

Chapter || Equipments and Instruments.doc

This is a unite which enable the surgeon to use both irrigation and suction via same hand instrument



47

It is used for flushing the all cavity and cleaning during end perations. It has been designed for use with the 26173 AR suction /instillation tube. Its electrically driven pressure/suction pump is protected against entry of bodily secretions. The suction irrigation machine is used frequently at the time of laparoscopy to make the field of vision clear. Most of the surgeons use normal saline or ringer lactate for irrigation purposes. Sometime heparinized saline is used to dissolve blood clot to facilitate proper suction in case of excessive intra-abdominal bleeding.

. . : Suction ⁴⁶ 'rigation unit



Chapter || Equipments and Instruments.doc

Chapter || Equipments and Instruments.doc

In developing countries, disposable nstruments are very rarely used because labour cost is low compare to the cost of disposable instrument. In Europe and USA, surgeons often choose to use disposable instrument in order to save high labour cost. The main advantage of disposable instrument is high performance due to its sharpness and reduced chance of disease transmission due to certified highend factory sterilization. However, once discarded, environment concerns are raised about disposal and biodegrability of disposable instruments. Ideally disposable instrument should not be used repeatedly because handling, sorting, storing and sterilization make these instrument questionable. The disposable instruments are not sterilized properly by dipping in gluteraldehyde because they are not dismountable. Insulation of disposable instrument also can be torn easily which can lead to electrosurgical injuries.

2.2.1: Veress ⁴⁹ lle

Veress needle was invented by a chest physician for aspiration of pleural effusion keeping in mind that its spring mechanism and blunt tip will prevent the injury of lung tissue. Veress needle consists of an outer cannula with a beveled needle point for cutting through tissues. Inside the cannula is an inner stylet, which is loaded with a spring that spring forward in response to the sudden decrease in pressure encountered upon crossing the abdominal wall and entering the peritoneal cavity. The lateral hole on this

: INSTRU 48 ITS

Several factors should lered at the time of choosing laparoscopic instrument, including cost, availability and reliability. Reusable instruments are expensive initially but in long rum they are cost effective. The disposable instrument cost is less compared to re-usable but patient cost is increased. In many countries re-use of disposable instrument is seen.

Chapter || Equipments and Instruments.doc

Veress needle is used for creating initial pneumoperitoneum so that the trocar can enter safely and the distance of abdominal wall from the abdominal viscera should increase. Veress needle technique is the most widely practiced way of access. Before using veress needle every time it should be checked for its potency and spring action. Veress needle is available in three length 80mm, 100mm, 120mm. In obese patient 120mm and in very thin patient with scaphoid abdomen 80mm veress needle

should be used. Veress n 51 uld be held like a dart at the time of i stylet enables CO_2 gas to be delivered intraabdominally.

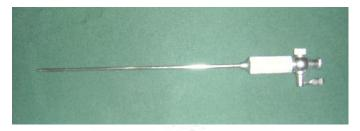

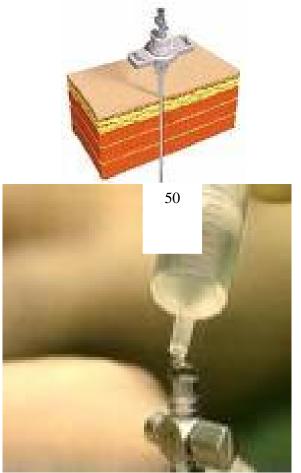

Chapter || Equipments and Instruments.doc

Chapter || Equipments and Instruments.doc



Conical tipped trocars are supposed to be less traumatic to the tissue.



2.2.2: TROC ⁵² nd CANNULA

The word "trocar" is usually used to refer to the entire assembly but actual trocar is a stylet which is introduced through the cannula. The trocars are available with different type of tips. The cutting tips of these trocars are either in the shape of a three edged pyramid or a flat two edged blade.



Chapter || Equipments and Instruments.doc

The tip can be penetrated through the parietal wall without cutting and decreased risk of herniation or haemorrhage is reported.



Cannulas are in general made from plastic or metal. Plastic devices whether they are transparent or opaque, need to be designed in such a way as to minimize the reflection of light from the telescope.

Reusable and disposal constructed by a comb The tip of disposable t These are very effective

54 s are

metal and plastic. a two edged blade. trating the

These are very effective at penetrating the abdominal wall by cutting the tissue as they pass through.



Most of the disposable plastic trocar has a spring loaded mechanism that withdraws the sharp tip immediately after it passes through the abdominal wall to reduce the incidence of injury of viscera. Trocar and cannula are of different sizes and diameter depending upon the instrument for which it is used. The diameter of cannula ranges from 3 mm to 30 mm; the most common size is 5mm and 10 mm. The metal trocar has different type of tips i.e. pyramidal tip, Eccentric tip, conical tip or blunt tip depending on the surgeon's experience.

All the cannula has valve Valves of cannula provid 55 sm at the top. air seals,



Chapter || Equipments and Instruments.doc

Surgeon should remember that sharp trocars although looking dangerous are actually better than blunt one because they need less force to introduce inside the abdominal cavity and chances of inadvertent forceful entry of full length of trocar is less..

There is always a difference in the marked exterior diameter of the cannula and the interior usable diameter. The end of the cannula is either straight or oblique. An oblique tip is felt to facilitate the easy passage of the trocar through the abdominal wall.

Trocar and cannula should be held in proper way in hand so that head of the trocar should rest on the thenar eminence, the middle finger should rest over the gas inlet and index finger is pointed towards the sharp end of the trocar.

57 ..: REDU(

Mot of the time the pot of the reusable clip applier ,which is 10mm ,used for introduction of other hand instruments like grasper, dissecting forceps, suction irrigation tip or for coagulation hand piece which are 5mm in girth. To prevent loss of insufflated CO_2

which allow instruments to move in and out within cannula without the loss of pneumoperitoneum. These valves can be oblique, transverse, or in piston configuration.

These valves can be manually or automatically retractable during instrument passage.



Trumpet type valves ε provide excellent seals some of the other syste

esent which are not as practical as *r* require both hands

during instrument insertion, which may explain why they are less often used in advanced laparoscopic cases.

56

The flexible valves limit the carbon dioxide leaks during work whatever the diameter of the instrument used.

Chapter || Equipments and Instruments.doc

Chapter || Equipments and Instruments.doc



from 10mm cannula, we will be obliged to use reducer to seal the defect and allow 5mm instrument we could call the reducer 10mm to 5 mm adapters. There are two types of reducers, the old one is as long as the cannula needs to be put and on change to 10mm instruments like clip appliers to be removed which takes up to one minute of the time at each insertion.

While the new type of reducer is a piece attached to the base of the cannula, needs seconds to be put and removed each time.



Chapter || Equipments and Instruments.doc

2.2.4; Laparoscopic Hand Instruments

Laparoscopic hand instruments vary in diameter from 1.8 to 12mm but majority of instruments are designed to pass through 5 to 10mm of cannula. The hand instrument used in laparoscopic surgery are of different length (varies company to company and length of laparoscopic instrument varies from 18 to 45cm) but they are ergonomically convenient to work if they have the same length of approximately 36 cm in adult and 28 cm in pediatric practice. Shorter instruments 18 to 25cm are adapted for cervical and pediatric surgery. Certain procedures for adult can also be performed with shorter instrument where the space is constricted. 45cm instruments are used in obese or very tall patients. For better ergonomics half of the instruments should be inside the abdomen and half outside. If half of the instrument is in and half out, it behaves like class 1 lever and it stabilizes the port nicely so the surgery will be convenient. Most of the laparoscopic procedures require a mixture of sharp and blunt dissection techniques, often using the same instrument in a number of different ways. Many laparoscopic instruments are available in both re-usable and disposable version. Most re-usable instruments are partially dismountable so that it can

Chapter || Equipments and Instruments.doc

Different Handles of Hand instrument

Certain instruments handle are designed to allow locking of the jaw.



This can be very useful when the tissue needs to be grasped firmly for long period of time preventing the surgeons hand from getting fatigue. The locking mechanism is usually incorporated into the handle so that surgeon can easily lock or release the jaws. These systems usually have a ratchet so that the jaws can be closed in different position and to different pressure. be cleaned and washes properly. Some manufacturer have produced modular system where part of the instrument can be changed to suit the surgeon favorite attachment like handle or working tip.

Most laparoscopic instruments like graspers and scissors has basic opening and closing function. Many instrument manufacturers during past few years are able to rotate at 360 degree angle which increases the degree of freedom of these instruments. Certain types of instrument offer angulations at their tip in addition to usual 4 degree of freedom. These instruments are used to avoid obstacles and for the lateral grasping when the instrument is placed outside of the visual field. This feature is available for both re-usable as well as disposable instrument. The complex mechanism of such instrument makes their sterilization very difficult.

A variety of instruments, especially retractors have been developed with multiple articulations along the shaft. When these are fixed with the tightened cable the instrument assumes a rigid shape which could not have been introduced through the cannula. Most of the hand instrument has three detachable parts.

- 1. Handle,
- 2. Insulated outer tube and

3. Insert which makes the tip of the instrument.

Chapter || Equipments and Instruments.doc

Chapter || Equipments and Instruments.doc

Some multifunctional Laparoscopic handle has attachment for suction and irrigation and some time hand switch for cutting and coagulation switch of electrosurgery.

Cuschieri Ball Handle is invented by Prof. Sir Alfred Cuschieri. This handle lies comfortably in surgeon's palm.

This design reduces the fatigue of surgeon and eases rotation of the instrument by allowing rotation within the palm rather than using wrist rotation. Squeezing the front of the handle between the thumb and the first fingers increases the jaw

closing force; squeezing the rear of the handle between the thenar eminence of the thumb and last fingers opens the jaws. Cuschieri pencil handle also has great ergonomic value specially when used with needle holder.

This handle allows the angle between the handle and the instrument to be altered to suit the surgeon's wrist angle. The conveniently placed lever of this pencil handle when pressed can change the angle. Just like ball handle, pressure at the front increases the jaw closing force while pressure at the rear opens the jaw. Most of the Laparoscopic instruments handle has attachments for unipolar electrosurgical lead



and many have rotator mechanism to rotate the tip of the instrument.



Chapter || Equipments and Instruments.doc

Most of the instruments are composed of

Handle Insert or the shaft Tip

66

All are different in the tinn handle So we try to show you the ne instrument in each group to make easy for recognition 65

Outer Sheath of Hai ument

The insulation covering of outer sheath of hand instrument should be of good quality in hand instrument to prevent accidental electric burn to bowel or other viscera.

Insulation covering may be of silicon or plastic, at the time of cleaning the hand instrument, utmost care should be taken so that insulation should not be scratched with any sharp contact. A pin hole breach in insulation is not easily seen by naked eye but may be dangerous at the time of electro surgery.

Insert of Hand Instrument

Insert of hand instrument varies only at tip. It may be grasper, scissors, or forceps. This grasper may have single action jaw or double action jaw. Single action jaw open less than double action jaw but close with greater force thus, most of the needle holders are single action jaw. The necessary wider opening in double action jaw is present in grasper and dissecting forceps. Single action graspers and dissectors are used where more force is required.

ECOMOLAS 2 DE TO

CHOISS

Chapter || Equipments and Instruments.doc

67

2.2.4.1: GRAS_____J DISSECTING FORCEPS

Used to grasp, hold, retract and rotate the intraabdominal viscera;





68

*single jaw







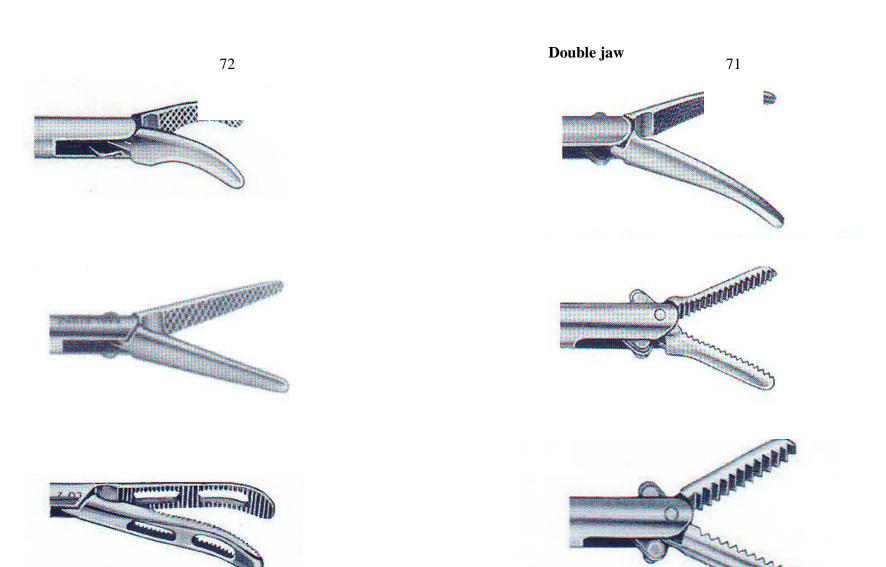

Gynecology grasper

Color Atlas of Laparoscopy Color Atlas of Laparoscopy

Chapter || Equipments and Instruments.doc

Chapter || Equipments and Instruments.doc



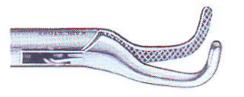









Color Atlas of Lapa	тоѕсору	\langle	olor Atla	; of Laparosc	юру			

Chapter || Equipments and Instruments.doc

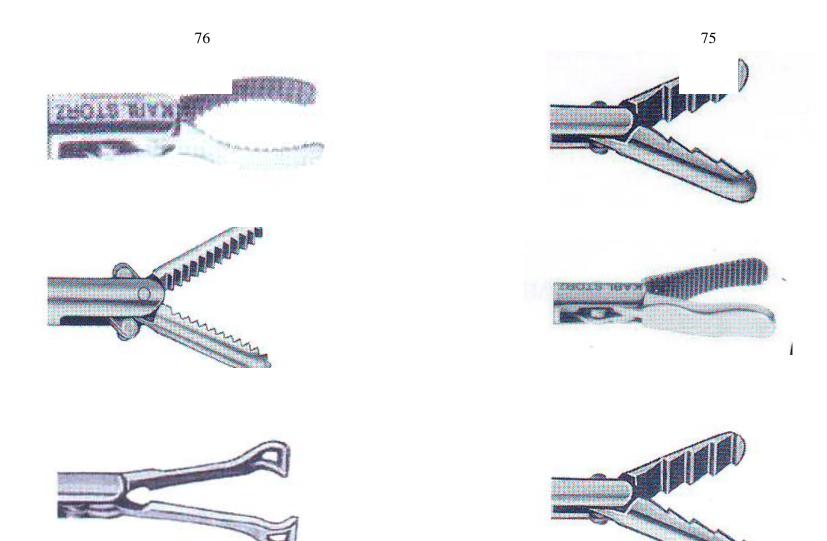

Chapter || Equipments and Instruments.doc

2.2.4.2; Dissec 78 Biopsy forceps

It also composed of three parts the handle either ordinary



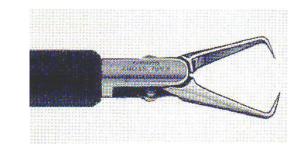

Spring-loaded handle



The shaft is same in all types, while the tips are different

77

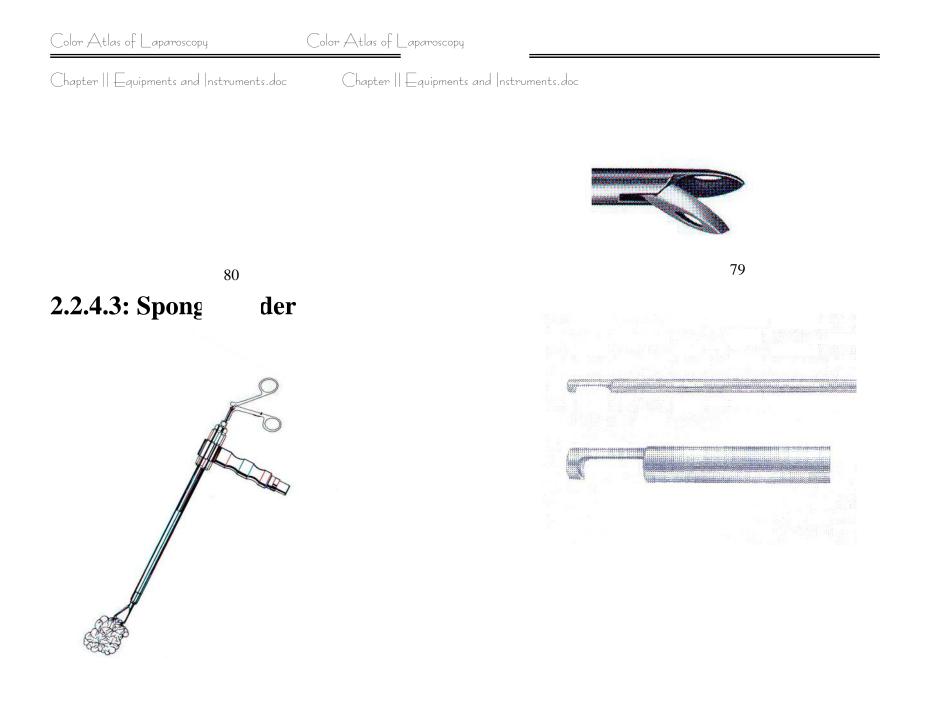

Chapter || Equipments and Instruments.doc

Chapter || Equipments and Instruments.doc

2.2.4.4: Sciss 82

It also has three parts;

Handle may be ordinary



Or it may be slender



While the tip is of different type and sizes

81







Chapter || Equipments and Instruments.doc

Chapter || Equipments and Instruments.doc



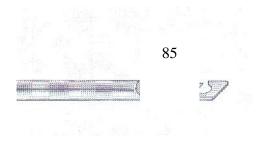





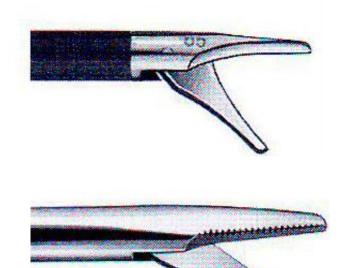

Chapter || Equipments and Instruments.doc

Chapter || Equipments and Instruments.doc

2.2.4.5: Coagi ₈₈ g instruments

Also it consists of three part handle which is either slender



Or ordinary as other laparoscopic hand instruments,

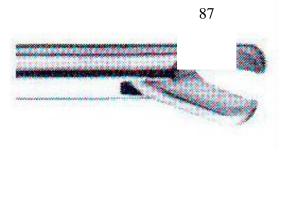





Chapter || Equipments and Instruments.doc

Chapter || Equipments and Instruments.doc

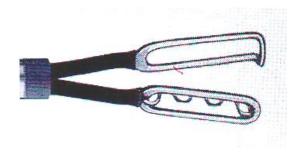

90

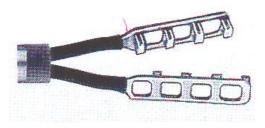

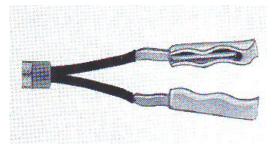

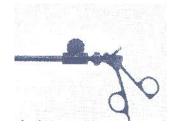

While the shaft in same89of different type and size

s, but the tips are

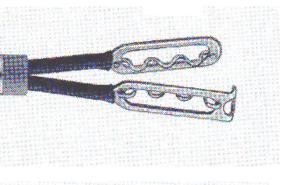



Color Atlas of Laparoscopy

Chapter || Equipments and Instruments.doc

Chapter || Equipments and Instruments.doc



92









91





Color Atlas of Laparoscopy

Chapter || Equipments and Instruments.doc

Chapter || Equipments and Instruments.doc

Some type hooked in the especially fine dissection pass under and coagulate

94 h used for dissection ate structures or to vessels

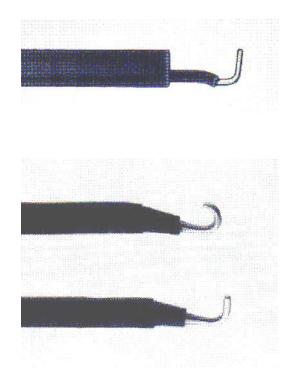

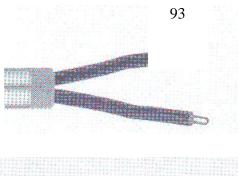

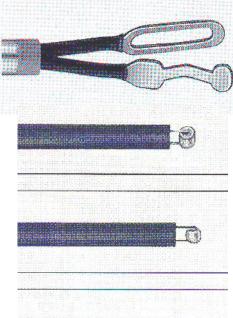

Chapter || Equipments and Instruments.doc

⁹⁶ **2.2.4.6: Clip a lip Applier**

The application of small clip is adequate to completely occlude both artery and ducts like cystic duct. Two types of clip are available, one metal



The other manufactured from polydioxanone(PDS) ,which are 6 or 9 mm in length.



One type has a channel for irrigation which used for dissection and coagulation at same time

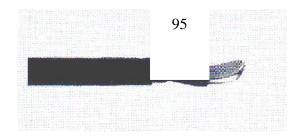

Some other has straight tip which used for puncturing cysts or tough capsules



Color Atlas of Laparoscopy

Chapter || Equipments and Instruments.doc

Chapter || Equipments and Instruments.doc



2.2.4.7: Nee ₉₈ **older**

It composes of three dle is elongated with strong locking system and confortable grip,



The metal clip appliers are 10mm instruments which introduce the clip into the abdomen in the open position,



the jaws are placed around the vessel or the duct to be occluded and brought together by squeezing the instrument's handle, thus crushing the clip. They are either single reusable instruments which are reloaded after each application or disposable multiload appliers.

Chapter || Equipments and Instruments.doc

Chapter || Equipments and Instruments.doc

New generation needle holders are angulated, could be rotated to any wanted angle



Another type of needle holder has integrated scissors which saves the time of changing the needle holder to scissors.

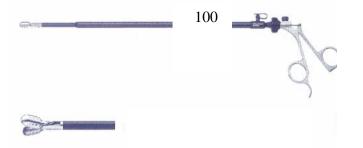

The needles are special and have different shape which is like a spoon

Shaft is same in all types while the tip is either curved or straight



Usually thy are sed in pairs one for rasping the eye end of the special laparocopic needle the other to grasp the tip of the needle after piercing the tissue

Some new needle holders also capable on grasping of the sutures





Chapter || Equipments and Instruments.doc

Chapter || Equipments and Instruments.doc

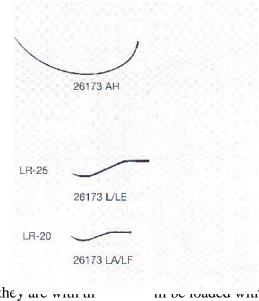

2.2.4.8: Knots 102

Different types of Knots abdominally

ised itra-

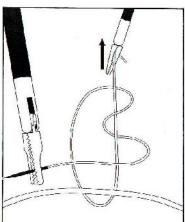

Either they are with an in or roaded with a thread after each use 101



Chapter || Equipments and Instruments.doc



And we need knot tier for secure knots

<u>b)</u>	NEW	26596 SK	KOECKERLING Knot Tier size 5 mm, for extracorporeal knotting, length 36
	1	26596 R	SCARFI Knot Tier, size 5 mm, for extra- corporeal knotting, length 35 cm.
2.4.10:]			104

Ready threads in the form of prepared knot used for

legation of a pedicle like appendicular stump





2.2.4.9: Knot halder

Ligatures inside the body instruments for holding t

eds special d knot holders



Also we need some instrument to push the knot to the desired point called knot pusher

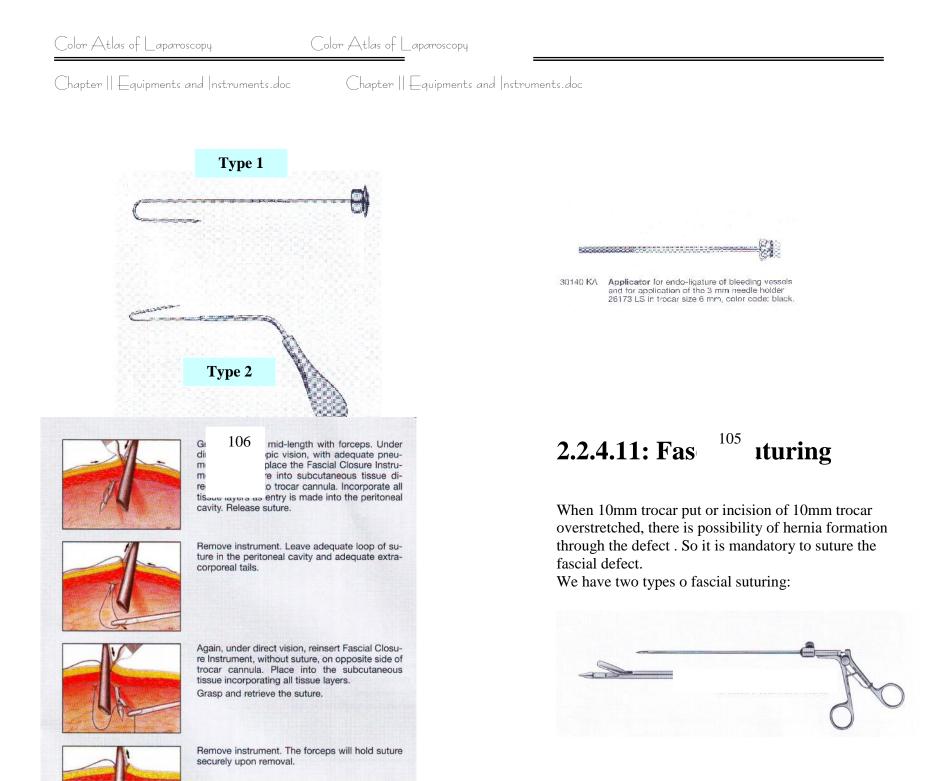

Chapter || Equipments and Instruments.doc

2.2:The trocar tube is removed and the J-needle is inserted through the incision under endoscopic guidance. Gentle pressure is applied to the fascia as the needle is withdrawn, angling the needle so that it catches only the fascia and none of the subcutaneous tissue or skin

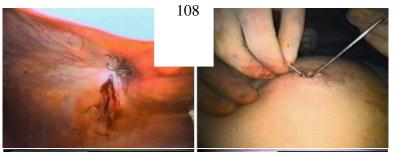

2.3: After withdrawing the needle, which has now engaged the fascia, the eye of the needle is threaded with a suture.

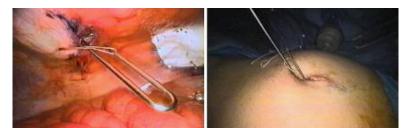

2.1: Fascial suturing with Type 1

The followin107:tures areshowing sutuwith Type 2

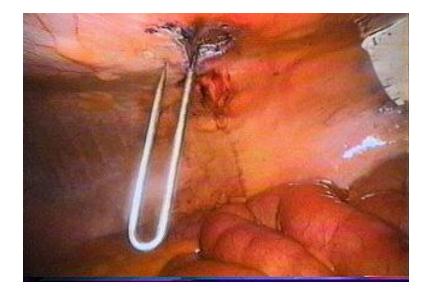

Chapter || Equipments and Instruments.doc

2.6: The only thing that now remains is to remove the J-needle. It is returned to the abdomen, and carefully positioned for removal, which can be the trickiest and sometimes most frustrating part of the procedure. By applying pressure to the back side of the "J," the needle can usually be freed from the incision 2.2.4.12: STAP ¹¹⁰ RS

In some operation we need ure ends or sides of bowel, may needs 30 or more stitches, needs experience and long time.

. Medical technology solved this problem by emerging of new instrument called staplers which cut and suture the tissue on shooting of the instrument after insertion. The tip of the staplers must be loaded by staples after each use

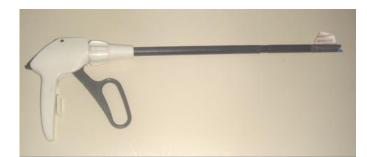

2.4: The threaded J-needle is then pushed back into the abdomen and rotated 180 degrees. The surgeon momentarily looks at the video screen to verify safe positioning of the needle. The rotated needle is then delivered back out of the incision, catching the other side of the fascia.

109

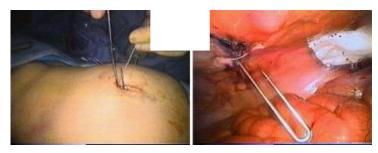

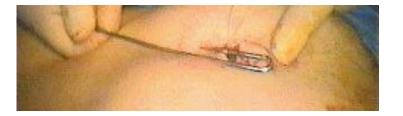

Color Atlas of Laparoscopy Color Atlas of Laparoscopy

Chapter || Equipments and Instruments.doc

Chapter || Equipments and Instruments.doc





2.3: LAPROS¹¹² PL CHOLANGI(APHY

During some laparoscopic cholecystectomy, the surgeon needs to gain an idea about extrahepatic biliary tree. This done by what is called laparoscopic operative cholangiography.

The water soluble dye could be injected in to the common bile duct(CBD) by two ways ;

- 1. Direct injection of the dye into the CBD
- 2. Via cystic duct.



Blunt instruments to real nd restrain part of viscera in order to provetter access to the surgical site. Most of them have several fingerlike projections .could be inserted either via 5 or 10mm trocars

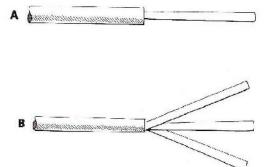

Chapter || Equipments and Instruments.doc

Chapter || Equipments and Instruments.doc

cannula and second camera fitted to the eyepiece of the endoscope, helps in taking biopsy from inside the ducts

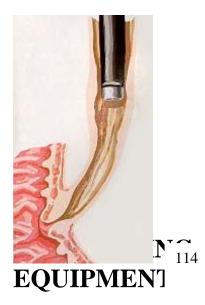

Laparoscopy is an art to do great things through small openings



The preferable way is to use Oslon clamp with a size 6G Chevaseau catheters. the clamp consist of hollow lightweight aluminum cylinder approximately 30 cm long with a caliber which fits a 5mm port snugly. The distal end of the clamp consists of pair of opposing U-shaped jaw parallel to the long axis of the instrument which are controlled using a finely graduated ratchet mechanism the handle of the clamp

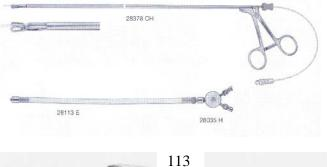



Some time the surgeon needs to look inside of the bile ducts by special flexible endoscope called cholangioscope, could be introduced via 5mm



Chapter || Equipments and Instruments.doc

Chapter || Equipments and Instruments.doc

It has been shown that complication rates decreases sharply as more laparo 116 procedures are performed. Similarly t ation time is longer during the learning phase decreases with experience.

Thus, it is of prime importance to ensure that a surgeon introduced to this particular operation is taught a correct technique. Few studies have focused on the actual learning process of a certain operation, although it is generally accepted that each procedure involves a specific learning curve, which is defined as the period before which acceptable quality is reached. For all surgical procedures, a surgeon's learning curve can be anticipated. It has been proposed that the first 50 laparoscopic surgeries performed in a center Surgical competence entails a combination of knowledge, technical skills, decision making, communication skills, at skill consists of dexterity knowledge. Laparoscopi skills in hand-eye co-ord manual contact with the tissue and the restricted instrument mobility, the need for specific training is obvious.



Chapter || Equipments and Instruments.doc



118



and the first 20 performed by an individual surgeon present the highest risk for complications. In the developed world training equipments became apart of any laparoscopic center. The idea is to help beginners to pass the learning curve and period safely. This period considered to be the first 13 to 30 laparoscopy for any surgeons in which the morbidity may occur.

There are two types of laparoscopy trainers

2.4.1: Box trainers

Training involves the use of box trainers with either innate models or animal tissues; it lacks objective assessment of skill acquisition.

It is simple as shown in the following pictures, it is a container resembling the abd 117 and you could put any animal viscera in it. Three dynamics with a dy



Chapter || Equipments and Instruments.doc

Chapter || Equipments and Instruments.doc

clear that practice on simulators improves performance on that simulator



2.7: Programmed Simulator machine

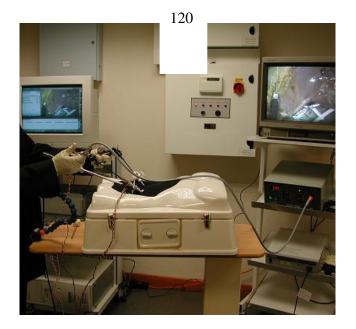

2.4.2: Simulator- based training

Second training equipment is sophisticated digital computerized system called laparoscopic simulator, which programmed in a way contains different operations,. When you train on it, the program will give you feedback and scores your job. Simulator defined as "a task environment with sufficient realism to serve a desired purpose " Undergoing structured training of basic skills training on the Minimally Invasive Surgical Trainer simulator (Mentice AB, Gothenburg, Sweden) followed by knot tying training on the LapSim simulator (Surgical Science, Gothenburg, Swe 119 The advanced Dundee end : psychomotor

trainer (ADEPT) was orig....., cesigned as a tool for the selection of trainees for endoscopic surgery, based on the ability of psychomotor tests to predict innate ability to perform relevant tasks. Surgical simulators are convenient, flexible, and easier to standardize than their real-life counterparts.

Simulators claiming to be effective in the acquisition and evaluation of laparoscopic skill are not lacking. For minimally invasive surgery, they range from mirrored boxes to costly virtual reality interfaces, It is

Chapter || Equipments and Instruments.doc

Chapter || Equipments and Instruments.doc

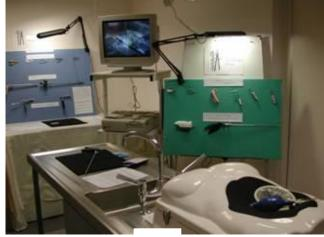

122

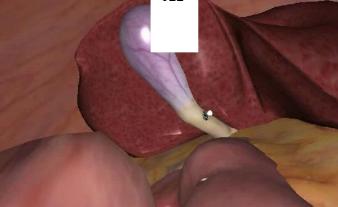

2.8: Simulating Gall bladder and liver

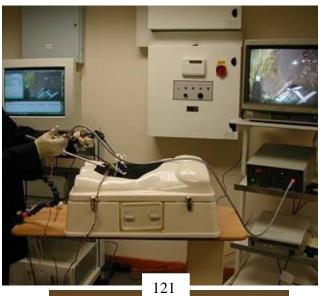

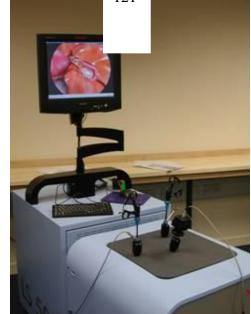

Chapter || Equipments and Instruments.doc

Chapter || Equipments and Instruments.doc

2.10: Simulating cystic duct and artery clipping with scoring

2.4.3: Virtual ¹²⁴

²⁴ **ity**:

Virtual reality is defined llection of technologies that allow 1 o interact efficiently with three dimensional computerized databases in real time by using their natural senses and skills. Surgical virtual reality systems allow interaction to occur through an interface, such as a laparoscopic frame with modified laparoscopic instruments. The minimally invasive surgical trainer-virtual reality (MIST-VR) system was one of the first virtual reality laparoscopic simulators developed as a task trainer.



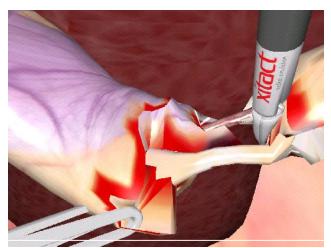

2.9: Simulating hepato-duodenal ligament dissecting cystic duct

123



50



Second medial clip is OK

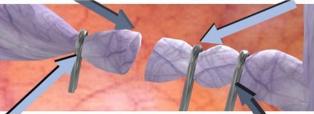

Lateral clip is OK

First medial clip is OK

Cystic artery Complete 50



Chapter || Equipments and Instruments.doc

Chapter || Equipments and Instruments.doc

is rib resection responsible for pain related donor morbidity. J Urol 2003;170: 738-40

* Metcalfe MS, Bridgewater FHG, Mullin EF, Maddern GJ. Useless and dangerous—fine needle aspiration of hepatic colorectal metastases. *BMJ* 2004;328: 507-8.

* Jones OM, Rees M, John TG, Bygrave S, Plant G. Resectable colorectal liver metastases: to biopsy or not to biopsy? *Colorect Dis* 2004;6: 1-34.

* Rodgers MS, Collinson R, Desai S, Stubbs RS, McCall JL. Risk of dissemination with biopsy of colorectal liver metastases. *Dis Colon Rectum* 2003;46: 454-8.

* Ohlsson B, Nilsson J, Stenram U, Akerman M, Tranberg KG. Perc 126 Is fine-needle aspiration cytology in the dia Ind management of liver tumours. Br J Surg 9: 757-62.

* Jones OM, Rees M, John TG, Bygrave S, Plant G. Biopsy of colorectal metastases causes tumour dissemination and adversely affects survival following liver resection. *Br J Surg* 2004.

* Niels F M Kok, research fellow 1, May Y Lind, Comparison of laparoscopic and mini incision open donor nephrectomy, BMJ 2006;333:221 (29 July), One of the main advantages of virtual reality systems, in comparison to dexterity analysis systems, is that they provide real time feedback about skill based errors.

KEY REFERE ¹²⁵ ES

* Ingelfinger JR. Risks and benefits to the living donor. N Engl J Med 2005;353: 447-9.

* Ratner LE, Ciseck LJ, Moore RG, Cigarroa FG, Kaufman HS, Kavoussi LR. Laparoscopic live donor nephrectomy. Transplantation 1995;60: 1047-9

* Srivastava A, Tripathi DM, Zaman W, Kumar A. Subcostal versus transcostal mini donor nephrectomy:

Chapter || Equipments and Instruments.doc

Chapter || Equipments and Instruments.doc

* Ohlsson B, Nilsson J, Stenram U, Akerman M, Tranberg KG. Percutaneous fine-needle aspiration cytology in the diagnosis and management of liver tumours. *Br J Surg* 2002;89: 757-62.

* Jones OM, Rees M, John TG, Bygrave S, Plant G. Biopsy of colorectal metastases causes tumour dissemination and adversely affects survival following liver resection. *Br J Surg* 2004.

* John C Hall , A Tarala , a Jeff Tapper , Prevention of respiratory complications after abdominal surgery: a randomised clinical trial BMJ 1996;312:148-152 (20 January)

* Hall JC, Tarala R, Harris J, Tapper J, Christiansen K. Incentive spirometry versus routine chest

physiotherapy for prevertion of respiratory complications after abdc ¹²⁸ urgery. Lancet 1991;337:953-6

* Hall JC, Tarala RA, Hall JL, Mander J. A multivariate analysis of the risk of respiratory complications after laparotomy. Chest 1991;99:923-7.

* Medical Research Council Committee on the Aetiology of Chronic Bronchitis. Definition and classification of chronic bronchitis for clinical and epidemiological purposes. Lancet 1965;i:775-9. * Douglas , Stephen Attwood ,Ultrasonography in diagnosis of acute appendicitis. *BMJ* 2001; 322:615 (10 March)

* Hilary Bower, Laparoscopic hernia surgery linked to increased complications, *BMJ* 1999;319:211 (24 July)

* Mark Sculpher, professor 1, Andrea Manca, Cost effectiveness analysis of laparoscopic hysterectomy compared with standard hysterectomy ,BMJ 2004;328:134 (17 January).

* Oliver M Jones ,Myrddin Rees ,Biopsy of potentially operable hepatic colorectal metastases is not useless but dangerous, BMJ 2004;329:1045-1046 (30 October)

* Metcalfe MS, Bridgewate ¹²⁷ Mullin EF, Maddern GJ. Useless and da spiration of hepatic colorec ¹²⁷ s—fine needle ¹²⁷ stases. *BMJ* ^{2004;328: 507-8.}

* Jones OM, Rees M, John TG, Bygrave S, Plant G. Resectable colorectal liver metastases: to biopsy or not to biopsy? *Colorect Dis* 2004;6: 1-34.

* Rodgers MS, Collinson R, Desai S, Stubbs RS, McCall JL. Risk of dissemination with biopsy of colorectal liver metastases. *Dis Colon Rectum* 2003;46: 454-8.

Chapter || Equipments and Instruments.doc

Chapter || Equipments and Instruments.doc

* Jones JG. Anaesthesia and atelectasis: the role of V(sub TAB) and the chest wall. Br J Anaesth 1987:59:949-53.

* Ford GT, Rosenal TW, Clergue FC, Whitelaw WA. Respiratory physiology in upper abdominal surgery. Clin Chest Med 1993;14:237-52.

* Dureuil B, Cantineau P, Desmonts JM. Effects of upper or lower abdominal surgery on diaphragmatic function. Br J Anaesth 1987;59:1230-5.

*. Stiller KR, Munday RM. Chest physiotherapy for the surgical patient. Br J Surg 1992;79:745-9.

* Selsby DS. Chest physiotherapy may be harmful in some patients. BMJ 1989;298:541-2

* Chuter TAM, Weissman C, Starker PM, Gump FE. Effect of incentive spirometry on diaphragmatic function after surgery. Surgery 1989;105:488-93.

130

* Chuter TAM, Weissma [athews DM, Starker PM. Diaphragmatic breatning maneuvers and movement of the diaphragm after cholecystectomy. Chest 1990;97:1110-4.

* Baker WL, Lamb VJ, Marini JJ. Breath-stacking increases the depth and duration of chest expansion * Jackson CV. Preoperative respiratory evaluation. Arch Intern Med 1988;148:2120-7.

* Hall JC, Hall JL, Christiansen K. The role of ceftriaxone and cephamandole in patients undergoing abdominal surgery: a clinical trial. Arch Surg 1991;126 512-6.

* Vacanti CJ, Vanhouten RJ, Hill RC. A statistical analysis of the relationship of physical status to postoperative mortality in 68,388 cases. Anesth Analg 1970;49:564-6.

*American Pain Society. Principles of analgesic use in the treatment of acute pain and chronic cancer pain. Chicago: American Pain Society, 1989:10.

129

* Fleiss JL. Statistical meth proportions. 2nd ed. New Y 1981:178-80.

rates and In Wiley,

* Strandberg A, Tokics L, Brismar B, Lundquist H, Hedenstiena G. Constitutional factors promoting development of atelectasis during anaesthesia. Acta Anaesthesiol Scand 1987;31:21-4.

Chapter || Equipments and Instruments.doc

Chapter || Equipments and Instruments.doc

* Hall JC, Tapper J, Tarala R. The cost-efficiency of incentive spirometry after abdominal surgery. Aust NZ J Surg 1993;63:356-9. [Medline] (Accepted 5 October 1995)

* Bunout, D., Barrera, G., de la Maza, P., Avendano, M., Gattas, V., Petermann, M., Hirsch, S. (2001). The Impact of Nutritional Supplementation and Resistance Training on the Health Functioning of Free-Living Chilean Elders: Results of 18 Months of Follow-up. J. Nutr. 131: 2441S-2446

* Weindler, J., Kiefer, R.-T. (2001). The Efficacy of Postoperative Incentive Spirometry Is Influenced by the Device-Specific Imposed Work of Breathing. Chest 119: 1858-1864

* Denehy, L., Berney, S. (2001). The use of positive pressure devices by physiotherapists. Eur Respir J 17: 821-829

* Kollef, M. H., Shapiro, S. D., Clinkscale, D., Cracchiolo, L., Clayton, D., Wilner, R., Hossin, L. (2000). The Effect of Respiratory Therapist-Initiated Treatment Protocols on Patient Outcomes and Resource Utilization. Chast 117: 467-475

132

* Kollef, M. H. (1999). ' Associated Pneumonia. vention of Ventilator-340: 627-634

* Higgs, A. (1996). Obesity, pain, and sedation are important. BMJ 312: 1159-1159

by incentive spirometry. Am Rev Respir Dis 1990;141:343-6.

* Celli BR, Rodriguez KS, Snider GL. A controlled trial of intermittent positive pressure breathing, incentive spirometry, and deep breathing exercises in preventing respiratory complications after abdominal surgery. Am Rev Resp Dis 1984;130:12-5.

* Roukema JA, Carol EJ, Prins JG. The prevention of respiratory complications after upper abdominal surgery in patients with noncompromised respiratory status. Arch Surg 1988;123:30-4.

* Schweiger I, Gamulin Z, Forster A, Meyer P, Gemperle M, Suter PM. Absence of benefit of incentive spirometry in low-risk patients undergoing elective cholecystectomy: a controlled randomised study. Chest 1986;89:652-6.

* Levy PS, Rutherford HG, Shepard BM. Usefulness of preoperative screening tests in perioperative respiratory therapy. Respir Care 1979;24:701-9.

131

* Torrington KG, Henderson rioperative respiratory therapy (PORT): a program of postoperative risk assessment and individualised postoperative care. Chest 1988;93:946-51.

Color Atlas of Laparoscopy

Chapter || Equipments and Instruments.doc

Chapter || Equipments and Instruments.doc

* Downs SH, Black NA, Devlin HB, Royston CMS, Russell RCG. A systematic review of the effectiveness and safety of laparoscopic cholecystectomy . Annals of the Royal College of Surgery of Engl and 1996; 78:241-323

* Majeed AW, Brown S, Williams N, Hannay DR, Johnson AG. Variations in medical attitudes to postoperative recovery period. BMJ 1995;311:296.

* Macintyre IMC, Wilson RG. Laparoscopic cholecystectomy . Br J Surg 1993;80:552-9.

* Gouma DJ, Go PM. Bile duct injury during laparoscopic and conventional cholecystectomy . J Am Coll Surg 1994;178:229-33.

* The Southern Surgeons Club, Moore MJ, Bennett CL. The learning curve for laparoscopic cholecystectomy . Am J Surg 1995;170:55-9.

*Cohen MM, Young W, Theriault ME, Hern and ez R. Has laparoscopic cholecystectomy changed patterns of practice and patient outcome in Ontario? .Can Med Assoc J 1996 154 491-500 134

*. Menon VS, Mansol axter JN. Laparoscopic fundoplication: learning curve and patient satisfaction. Ann R Coll Surg Engl 2003;85:10 –3. * Sabanathan, S., Shah, R., Richardson, J. (1996). Postoperative pulmonary complications. BMJ 312: 1158b-1159

* Quinn, A. C, Mallick, A (1996). Adequate pain relief is also necessary. BMJ 312: 1159a- 1159

* Haigh, A., Eden, C. (1996). Laparoscopic surgery leads to better postoperative pulmonary function. BMJ 312: 1159b-1159

* Barkun SB, Barkun AN, Sampalis JS, Fried G, Taylor B, Wexler MJ,et al. R and omised controlled trial of laparoscopic versus mini cholecystectomy . Lancet 1992;340:1116-9.

* McMahon AJ, Russell IT, Baxter JN, Ross S, And erson JR, Moran CJ, et al. Laparoscopic versus minilaparotomy cholecystectomy : a r and omised trial. Lancet 1994;343:135-8.

* McGinn FP, Miles AJG, Uglow M, Ozmen M, Terzi C, Humby M. R and omized trial of laparoscopic cholecystectomy and mini cholecystectomy. Br J S 133)5;82:1374-7.

* Majeed AW, Troy G, J JP, Smythe A, Reed MWR, Stoddard CJ,et al. K and omised, prospective, single-blind comparison of laparoscopic versus smallincision cholecystectomy . Lancet 1996;347:989-94.

Chapter || Equipments and Instruments.doc

Chapter || Equipments and Instruments.doc

*. Booth MI, Jones L, Stratford J, et al. Results of laparoscopic Nissen fundoplication at 2-8 years after surgery. Br J Surg 2002; 89:476 – 81.

*. Cuschieri A, Francis n, Crosby J, Hanna GB what do master surgeons think of surgical competence and revalidation? AMJ surg. 2001,182.

*. Aharoni, A., Guyot, B., and Salat-Baroux, J. (1993) Operative laparoscopy for ectopic pregnancy: how experienced should the surgeon be? *Hum.Reprod.*, *8*, 2227–2230.

*. Airan, M.C. (1990) Letter to the editor. *Am. J. Surg.*, 159, 619.

*. Altman, L.K. (1992a) When patient's life is the price of learning new kind of surgery. *New York Times*, June 23, Section C: 3

*. Derossis AM, Fried GM (1998) Development of amodel for training and evaluation of laproscopic skill. AM J, p175.

*. R.Aggarwal, K.Moorthy (2004).laproscopic skill training and assessment. BJsurgery, vol.91, p1549-1558.

136

*. James R .Korndorffer simulator training for laproscopic suturing usin rmance goals translates to the operating room.AMJ P23_29 *. Soot SJ, Eshraghi N, Farahmand M, et al. Transition from open to laparoscopic fundoplication: the learning curve. Arch Surg 1999;134: 278–82.

*. Voitk A, Joffe J, Alvarez C, et al. Factors contributing to laparoscopic failure during the learning curve for laparoscopic Nissen fundoplication in a community hospital. J Laparoendosc Adv Surg Tech A 1999;9:243–48.

*. Nissen V. Eine einfache operation zur beeinflussung der refluxoesophagitis. Schweiz Med Wochenschrift 1956;86:590 –92.

*. Dallemagne B, Weerts JM, Jehaes C, et al. Laparoscopic Nissen fundoplication: preliminary report. Surg Laparosc Endosc 1991;1: 138–43.

*. Laine S, Rantala A, Gullichsen R, et al. Laparoscopic vs conventional Nissen fundoplication. A prospective randomized study. Surg Endosc 1997;11:441–44.

*. Allal H, Captier G, Lonez M, et al. Evaluation of 142 consecutive lapare 135 fundoplications in children: effects of the g curve and technical choice. J Pediatr Surg 5:921–26.

Chapter || Equipments and Instruments.doc

Chapter || Equipments and Instruments.doc

*. Bann S, Datta V, Khan M, et al. The surgical error examination: a novel method for objective analysis of technical skills. Am J Surg 2003;185:507–511.

*. Ribeiro BF, Chaplin S, Peel AL, et al. Surgery in the United Kingdom. Arch Surg 2001;136:1076 –1081.

*. Mackay, S, Datta V, Chang A, et al. Multiple Objective Measures of Skill (MOMS): A new approach to the assessment of technical ability in surgical trainees. Ann Surg 2003;238:291–300.

*. Bann S, Kwok K, Chung-Lau L, et al. The objective assessment of technical skills in Hong Kong surgical trainees. Br J Surg 2003;90: 1294–1299.

*. Cauraugh J, Martin M, Martin K. Modeling surgical expertise for motor skill acquisition. Am I Surg 1999;177:331– 336. 138

*. Gallagher AG, Ritter El va RM. Fundamental principles of validation, and reliability: rigorous science for the assessment ofsurgical education and training. Surg Endosc 2003;17:1525–9. *. Munzy, Almoudaris Am (2007) curriculum based solo virtual reality training for laproscopic knot tying .AMJ surg. P 193.

*. James R. Korndorffer (2006) proficiency maintenance = Impact training on laproscopic. AMJ, p599_603

* .Fielding L, Stewart-Brown S, Dudley H. Surgeonrelated variables and the clinical trial. Lancet 1978;2:778–779.

*. Spencer F. Teaching and measuring surgical techniques—the technical evaluation of competence. Bull Am Coll Surg 1978;63:9–12.

*. Schueneman AL, Pickleman J, Freeark RJ. Age, gender, lateral dominance, and prediction of operative skill among general surgery residents. Surgery 1985;98:506–515.

*. Schueneman AL, Pickleman J, Hesslein R, et al. Neuropsychologic predictors of operative s¹³⁷ ng general surgery residents. Surgery 1984; –295.

* Reason J. Understanding auverse events: human factors. Qual Health Care 1995;4:80–89.

Chapter || Equipments and Instruments.doc

Chapter || Equipments and Instruments.doc

*. Rogers DA, Elstein AS, Bordage G. Improving continuing medical education for surgical techniques: applying the lessons learned in

the first decade of minimal access surgery. Ann Surg 2001;233:159 – 66.

*. Sidhu RS, Grober ED, Musselman LJ, et al. Assessing competency in surgery: where to begin? Surgery 2004;135:6–20 *. Moorthy K, Munz Y, Sarker SK, Darzi A. Objective assessment of technical skills in surgery. Br Med J 2003;327:1032–7.

*. Haluck RS, Krummel TM. Computers and virtual reality for surgical education in the 21st century. Arch Surg 2000;135:786 –92.

*. Bridges M, Diamond DL. The financial impact of teaching surgical residents in the operating room. Am J Surg 1999;177:28 –32.

*. Derossis AM, Fried GM, Abrahamowicz M, et al. Development of a model for training and evaluation of laparoscopic skills. Am J Surg 1998;175:482–7.

*. Gallagher AG, McClure N, McGuigan J, et al. Virtual reality training in laparoscopic surgery: a preliminary assessment of minimally invasive surgical trainer virtual reality (MIST VR). Endoscopy 1999; 31:310 – 3. 139

*. Scott DJ, Bergen PC, V, et al. Laparoscopic training on bench models. Detter and more cost effective than operating room experience? J Am Coll Surg 2000;191:272–83.

140

Color Atlas of Laparoscopy

Chapter ||| Anaesthesia.doc

Chapter ||| Anaesthesia.doc

ANESTHESIA

POSITIONING OF THE PATIENT POSOPERATIVE CARE

Chapter ||| Anaesthesia.doc

Chapter ||| Anaesthesia.doc

laparoscopic cholecystectomy FVC is reduced by approximately 30% and is normal at 24 h postoperatively.

- Reduced post operative ileus.
- Earlier mobilization.
- Shorter hospital stay which resulting in reduction overall medical cost.

3.2: The following monitoring device should be routinely used at laparoscopic surgery:

3.2.1: Electrocardiogram



3.2.2: Sphygmomanometer3.2.3: Airway pressure monitor3.2.4: Pulse-oximeter

3.1: Anesthesia for laparoscopic surgery

Anesthetic management for patients undergoing laparoscopic surgery must accommodate surgical requirements and allow for physiological changes during surgery. Monitoring devices are available for early detection of complications the possibility of the procedure being converted to open laparotomy needs to be considered

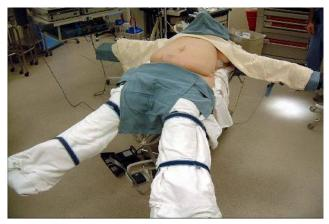

Compared to laparotomy the major advantages are:

- Reduced tissue trauma required for surgical exposure so better cosmetic.
- Reduced wound size and post operative pain
- Improved post operative respiratory function: following open cholecystectomy FVC is

Reduced by approximately 50% and changes are still evident up to 72 h postoperatively. Following

Chapter ||| Anaesthesia.doc

Chapter ||| Anaesthesia.doc

system for monitoring the concentration of exhaled CO₂, consisting of a sensor placed in the breathing circuit or a tube that carries part of the exhaled gases to the analyzing device, a mass spectrometer or an infrared spectrometer, and devices to provide continuous visual (cathode ray tube) and graphic (printer) displays.

Capnogram: a real-time waveform record of the concentration of CO_2 in the respiratory gases.

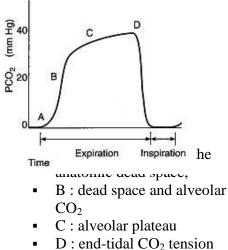

D : end-tidal CO_2 tens (PETCO₂)

3.2.6: Peripheral nerve stimulator





3.2.5: Capnography : End tidal CO2 concentration (PETCO2) monitor
: monitoring of the concentration of exhaled CO₂ in order to assess the physiologic status of patients with acute respiratory problems or who are receiving mechanical ventilation and to determine the adequacy of ventilation in anesthetized patients. Capnograph: a Chapter ||| Anaesthesia.doc

Chapter ||| Anaesthesia.doc



In patient with sever cardiopulmonary compromise use intra-arterial blood pressure and CVP monitoring.

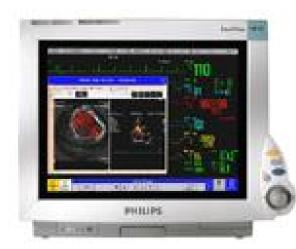



3.2.7: Body temperature probe



Chapter ||| Anaesthesia.doc

Chapter ||| Anaesthesia.doc

• Respiratory:

Diaphragmatic displacement, reduced lung volumes and compliance, increased airway resistance, increased ventilation/perfusion mismatch, hypoxia /hypercapnia from hypoventilation, increased risk of regurgitation.

• CVS:

Increased systemic vascular resistance raised mean arterial pressure, compression of inferior vena cava, reduced venous return, reduced cardiac output.

• Renal:

Reduced renal blood flow, reduced glomerular filtration rate, reduced urine output

3.4: Patient positioning .with upper abdominal procedures the patient is placed head up position .the usual tilt is 15-20 degrees .some left tilt is usual for cholecystectomy. This posture may further affect CVS.

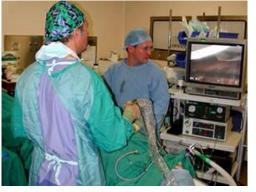

Systematic carbon dioxide absorption may produce Hypercarbia and acidosis.

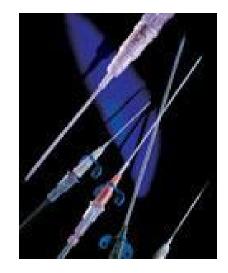

3.3: Intra-operative effects of laparoscopic surgery:

Pneumoperitoneum raises intra –abdominal pressure. Physiological changes are minimized if intraabdominal pressure <15mmHg. This value should be monitored on the insuflation equipment.



Physiological effects include:

Chapter ||| Anaesthesia.doc

Chapter ||| Anaesthesia.doc

preoperatively and have surgeon experienced in the procedure as the operator. Beware of patients being admitted on the day of surgery without the appropriate preoperative preparation. Prescribe paracetamol or diclofenac suppository preoperatively for post operative control. Be prepared to convert to an open procedure (1-3%).

3.5.2: Perioperative **3.5.2.1:** General anesthesia

Induction: intravenous induction with Propofol or barbiturate followed by intermediate acting non depolarizing muscle relaxant such as vecronium, atracurium or cisatracurium Maintenance: with inhalational agent like Isoflurane or with intravenous infusion of Propofol.

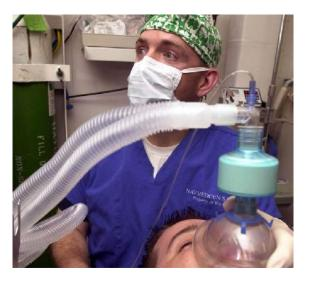

Extraperitoneal gas insuflation occurs through a misplaced trocar or when gas under pressure dissects through tissue defects. It may cause subcutaneous emphysema, pneumopericardium, or Pneumothorax. Venous gas embolism may occur when trocar is inadvertently positioned in a vessel. Presents as acute right heart failure, reduce ETCO, arrhythmias, myocardial ischaemia, hypotension, elevated CVP. Unintentional injuries to intra- abdominal structure – major vessels, viscera, liver and spleen. May not be detected during surgery but presents postoperatively with pain, hypotension, hypovolaemia, peritonitis, septicaemia.

3.5: Anaesthetic management 3.5.1: Preoperative

Contraindications to laparoscopic surgery are relative. Successful laparoscopic procedures have been carried out of patients who were anticoagulated, markedly obese, or pregnant.

Fit and young patients tolerate the physiological changes well.

Elderly patients and those with cardiac or pulmonary diseases have more marked and varied responses. Caution should be taken in patients who were

ASA>3, age>69years, those who had cardiac failure, and those with widespread ischaemic heart diseases. Patients with marked respiratory or cardiac disease must be thoroughly reviewed and optimized

Chapter ||| Anaesthesia.doc

Chapter ||| Anaesthesia.doc

Some discomfort may also still be felt during laparoscopy in spite of a high block due to stimulation of the vagus nerve from abdominal or intestinal distension.

3.5.3: Post operatively

Pain varies significantly and is worst in the first few hours postoperatively. It ranges from shoulder tip pain (diaphragmatic irritation) to deep seated pain from surgery.

Significant post operative pain extends beyond first day raises the possibility of intra-abdominal problems.

Prescribe regular paracetamol, diclofenac or ketorolac (with spamolytic in Cholecystectomy) to control post operative pain.

Nausea and vomiting give antiemetics intra operatively or post operatively.

3.6: Ten points to be kept in mind at time of laparoscopic surgery

1. All patients undergoing laparoscopy should have an empty bowel. In the unlikely event of bowel damage there is much less risk of contamination if the bowel is empty.

2. Good muscle relaxation reduces the intra abdominal pressure required for adequate working room in abdominal cavity.

3. The inflation of stomach should be avoided during artificial ventilation using mask as this increase the risk of gastric injury during trocar insertion or instrumentation.

4. Tracheal intubation and intermittent positive pressure ventilation should be routinely used.

Nasogastric tube: insert and aspirate. This deflates the stomach reducing the risk of gastric injury during trocar insertion and improves surgical exposure.

Nitrous oxide: Use of nitrous oxide is controversial because it may cause abdominal distension and predispose to nausea and vomiting

Opioids: Short acting opioids e.g. fentanyl, alfentanil can be used intraoperatively to cover what can be an intense but short-lived stimulus.

Fluids: avoid hypovolaemia as this exaggerates the CVS effects of the procedure At end of operation encourage the surgeon to expel as much CO_2 as possible to reduce pain. Injection of local anesthetic to the wound sites. Remove the nasogastric tube before taking the patient to recovery.

3.5.2.2: Local or regional anesthesia

Epidural anesthesia has been used for selected patients successfully for laparoscopy. Unfortunately many patients cannot tolerate the abdominal distention if local anesthesia used alone. If epidural anesthesia is to be used successfully a relatively high sensory block (T2-T4levels) is required.

A regional block to this level may impair the muscles of thorax which normally aid respiration, weakness of the respiratory muscles combined with the restrictive effect of Pneumoperitoneum and the absorption of carbon dioxide may result in hypercarbia. Chapter ||| Anaesthesia.doc

Chapter ||| Anaesthesia.doc

KEY REFERENCES

*. Clarke, K.W., 1999. Des.urane and sevo.urane. New volatile anesthetic agents. Vet. Clin. North Am. Small Anim. Pract. 29, 793–810.

*. Eger, E.I., 1974. Anesthetic uptake and action. Williams and Wilkins, Baltimore, pp. 1–25.

*. Eger, E.I., Johnson, B.H., Weiskopf, R.B., Holmes, M.A., Yasuda, N., Targ, A., Rampil, I.J., 1988. Minimum alveolar concentration of I-653 and iso.urane in pigs: de.nition of a supramaximal stimulus. Anesth.Analg. 67, 1174–1176.

*. Gallagher, T.M., Burrows, F.A., GA, M.K.V., 1987. Sevo.urane in newborn swine: anesthetic requirements (MAC) and circulatory responses. Anesthesiology 67, A503.

*. Hecker, K.E., Baumert, J.H., Horn, N., Reyle-Hahn, M., Heussen, N., Rossaint, R., 2003. Minimum anesthetic concentrations of sevo.urane with di.erent xenon concentrations in swine. Anesth. Analg. 97, 1364–1369. 5. The ventialtory pattern should be adjusted according to respiratory and haemodynamic performance of the individual patient.

6. Ventilation with large tidal volumes (12-15 ml/kg) prevents alveolar atelectasis and hypoxaemia and allows adequate alveolar ventilation and CO2 elimination.

7. Isoflurane is the preferred volatile anaesthetic agent in minimal access surgery as it has less arrhythmogenic and myocardial depressant effects also early recovery.

8. Excessive intravenous sedation should be avoided because it diminishes airways reflexes against pulmonary aspiration in the event of regurgitation.
9. Monitoring of PET CO2 is mandatory during laparoscopic surgery. The continuous monitoring of PET CO2 allows adjustment of the minute ventilation to maintain normal concentration of carbon dioxide and oxygen.

10. Airway pressure monitor is mandatory for anesthetized patients receiving intermittent positive pressure ventilation.

Chapter ||| Anaesthesia.doc

Chapter ||| Anaesthesia.doc

*. Rampil, I.J., Lockhart, S.H., Zwass, M.S., Peterson, N., Yasuda, N., Eger, E.I., Weiskopf, R.B., Damask,

M.C., 1991. Clinical clisic surgical patients: mini Anesthesiology 74, 42 157

istics of des.urane inveolar concentration.

*. Stevens, W.D., Dolan, W.M., Gibbons, R.T., White, A., Eger, E.I., Miller, R.D., DeJong, R.H., Elasho., R.M., 1975. Minimum alveolar concentrations (MAC) of iso.urande with and without nitrous oxide in patients of various ages. Anesthesiology 42, 197–200.

*. Tumbleson, M.E., Schook, L.B., 1996. Advances in swine in biomedical research. Plenum Press, New York, NY.

*. Tzannes, S., Govendir, M., Zaki, S., Miyake, Y., Packiarajah, P., Malik,

R., 2000. The use of sevo.urane in a 2:1 mixture of nitrous oxide and oxygen for rapid mask induction of anaesthesia in the cat. J. Feline. Med. Surg. 2, 83–90.

*. Bach S, Noreng MF, Tjellden NU. Phantom limb pain in amputees during the .rst 12 months following limb amputation after preoperative lumbar epidural blockade. Pain 1988;33:297–301.

*. Bell RF, Dahl JB, Moore RA, Kalso E. Perioperative ketamine for acute postoperative pain. Cochrane Database Syst Rev 2006. *. Holmstrom, A., Akeson, J., 2003. Cerebral blood .ow at 0.5 and 1.0 minimal alveolar concentrations of

des.urane or sevo.uran ared with iso.urane in normoventilated pigs. 156 osurg. Anesthesiol. 15, 90–97.

*. Johnson, C., 1999. Chemical restraint in the dog and cat. In Practice 21, 111–118.

*. Manohar, M., Parks, C.M., 1984. Porcine systemic and regional organ blood .ow during 1.0 and 1.5 minimum alveolar concentrations of sevo.urane anesthesia without and with 50% nitrous oxide. J. Pharmacol. Exp. Ther. 231, 640–648.

*. Patel, S.S., Goa, K.L., 1996. Sevo.urane. A review of its pharmacodynamic and pharmacokinetic properties and its clinical use in general anaesthesia. Drugs 51, 658–700.

*. Polis, I., Gasthuys, F., Van, H.L., Laevens, H., 2001. Recovery times and evaluation of clinical hemodynamic parameters of sevo.urane, iso.urane and halothane anaesthesia in mongrel dogs. J. Vet. Med. A.: Physiol Pathol. Clin. Med. 48, 401–411.

*. Quasha, A.L., Eger, E.I., Tinker, J.H., 1980. Determination and applications of MAC. Anesthesiology 53, 315–334. Chapter ||| Anaesthesia.doc

Chapter ||| Anaesthesia.doc

*. Christoph T, Schiene K, Englberger W, Parsons CG, Chizh BA. The antiallodynic e.ect of NMDA antagonists in neuropathic pain outlasts the duration

of the in vivo NMDA antagonism.Neurophai 159 gy 2006;51:12–7.

*. Clements JA, Nimmo WS, Grant IS. Bioavailabilty, pharmacokinetics and analgesic activity of ketamine in humans. J Pharm Sci

1982;71:539-42.

*. Dalens B. Some current controversies in paediatric regional anaesthesia. Curr Opin Anaesthesiol 2006;19:301–8.

*. Davies SN, Lodge D. Evidence for involvement of N-methyl-Daspartatic acid receptors in "wind up" of class 2 neurons in the dorsal horn of the rat. Brain Res 1987;424:402–6.

*. de Lima J, Beggs S, Howard R. Neural toxicity of ketamine and other NMDA antagonists. Pain 2000;88:311–2.

*, Duedahl TH, Romsing J, Moiniche S, Dahl JB. A qualitativesystematic review of peri-operative dextromethorphan in postoperative pain. Acta Anaesth Scand 2006;50:1–13. *.Berman RM, Cappiello A, Anand A, Oren DA, Heninger GR, Charney DS, Krystal JH.

Antidepressant e.ects (patients. Biol Psychiat 158 ;47:351–4.

*. Borgbjerg FM, Svennson BA, Frigast C, Gordh Jr T. Histopathology after repeated intrathecal injections of preservative-free ketamine in the rabbit: a light and electron microscopic examination. Anesth Analg 1994;79:105–11.

*. Brock-Utne JG, Kallichurum S, Mankowitz E, Maharaj RJ, Downing JW. Intrathecal ketamine with preservative-histological e.ects on spinal nerve roots of baboons. S Afr Med J 1982;61:440–1.

*. Bromage PR. A comparison of the hydrochloride and carbon dioxide salts of lidocaine and prilocaine in epidural analgesia. Acta Anaesthesiol Scand Suppl 1965;16:55–69.

*. Burton AW, Lee DH, Saab C, Chung JM. Preemptive intrathecal ketamine injection produces a long-lasting decrease in neuropathic pain behaviors in a rat model. Reg Anesth Pain Med 1999;24:208–13.

Color Atlas of Laparoscopy	Color Atlas of Laparoscopy	
Chapter Anaesthesia.doc	Chapter Anaesthesia.doc	*. Elia N, Tramer MR. Ketamine and postoperative pain – a quantitative systematic review of randomised trials. Pain 2005;113:61–70.

Chapter IV Laparoscopy in General.doc Chapter IV Laparoscopy in General

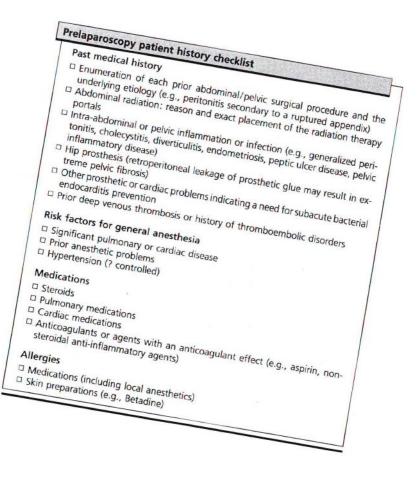

LAPAROSCOPY IN **GENERAL**

Chapter IV Laparoscopy in General.doc Chapter IV Laparoscopy in General

4.1: Pre laparoscopy Examination

163

We put well prepared patient in supine position, after general endotracheal anesthesia, giving perioperative antibiotics (Gentamicine 80mg-+Cefataxime 1000mg): e do the laparoscopy as following;

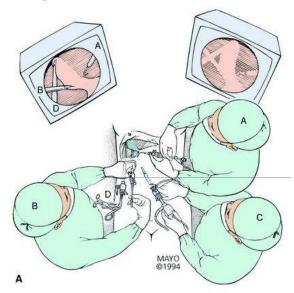

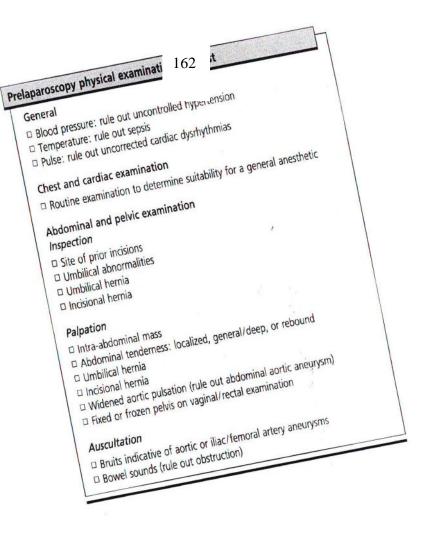

Color Atlas of Laparoscopy Color Atlas of Laparoscopy

Chapter |V Laparoscopy in General.doc Chapter |V Laparoscopy in General

entered peritoneal cavity, 10cc syringe with 5 cc of saline is connected to the Veress needle, aspirate, and inject the saline then aspirate, no fluid will be aspirated.

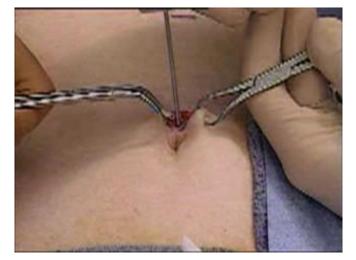

4.4: Insertion of Veress needle

Once we are sure that the tip is in the peritoneal cavity, needle connected to the CO_2 tube.

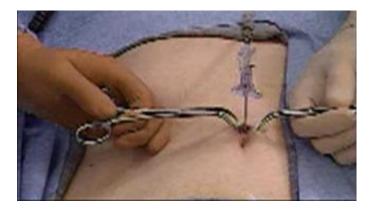

4.2n Operative and Disisterionfor the field of the surgery Laparoscopy in general

* Nasogastric tube (for not fully fasting patient: emergency and in upper abdominal procedures) will be inserted

* Urinary catheter in lower abdominal procedures * Pneumoperitonium

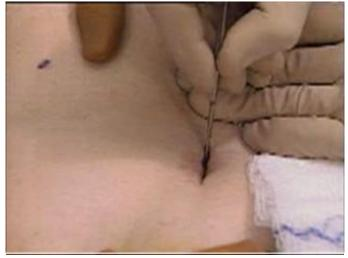

4.3: Small incision for insertion of Veress needle

Tiny stab incision by No.12 blade below or above or via umbilicus, 14-guageor 2mm in diameter (6 Fr) Veress needle pressed in the wound 45 degree caudal, in obese patients press perpendicularly. As the needle Chapter IV Laparoscopy in General.doc

Chapter |V Laparoscopy in General

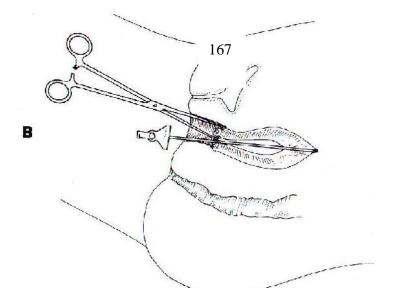

4.6: Insertion of Veress needle Through Uterus

POSITIONING

According t the procedure, the patient put in different position, for example: head up and turning the table to left. For Appendectomy headdown and turning the table to left...etc.

TROCARS;

The flow must be set t ian one liter per minute. and initially the intraal 166 al pressure must be less than 10mm Hg, then the intraabdominal pressure is to 6L/min, till the intraabdominal pressure is to 6L/min, till the means approximately 3-6L of CO₂ have been instilled into peritoneal cavity

Alternatives;

In selected female patients ,instillation done by passing the needle via posterior fornix of vagina, in the midline to depth of 3 cm, which both safe and effective .

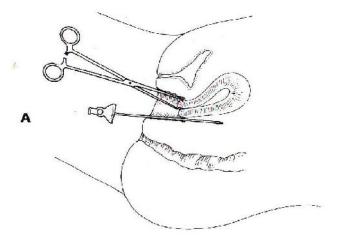

4.5: Insertion of Veress needle Through Fornix

Chapter | Laparoscopy in General.doc Chapter | Laparoscopy in General

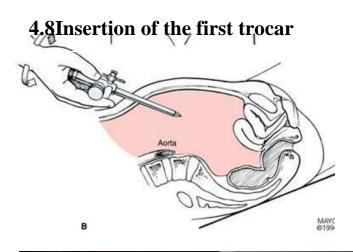

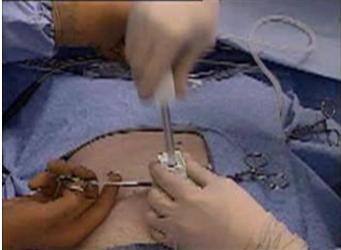

4.9: Then obturator of the trocar removed

Number and site of the trocars are different according to the type of the operation i.e.

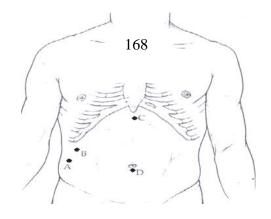

4.7: For laparoscopic cholcystectomy we put 4 trocars ,first above umbilicus via 1cm incision

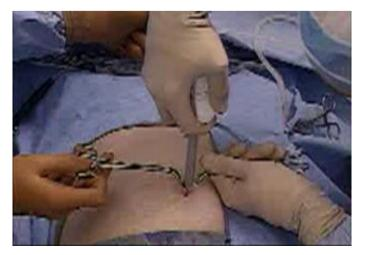

Chapter | Laparoscopy in General.doc Chapter | Laparoscopy in General

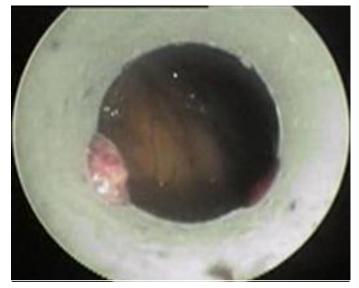

4.12: Inside view of the trocar

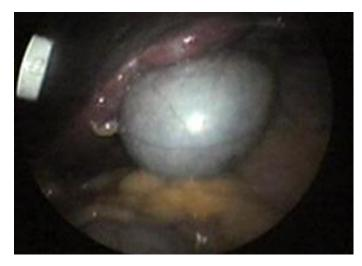

And the side of the trocar connecting with the insufflators

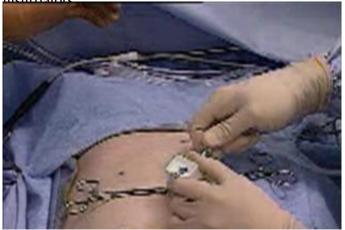

4.10: Now we introduce the telescope via the sheath first trocar

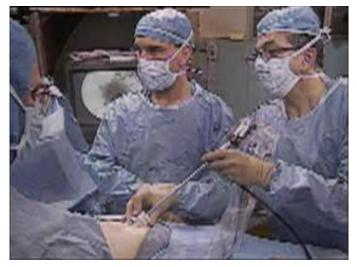

4.11: Insertion of the telescope via first trocar

Color Atlas of Laparoscopy Color Atlas of Laparoscopy

Chapter V | aparoscopy in General.doc

Chapter 🛛 🛛 aparoscopy in General

side arm for CO_2 insufflation, while others put under direct vision as long as we introduced the laparoscope via first trocar

The angle of insertion of periumbilical trocar is 90 degrees at the start, once the tip of the obturator passed skin and subcutaneous fat; it must be tilted to 60-70 degrees angle, It is better to direct all the port toward the site of the

operation

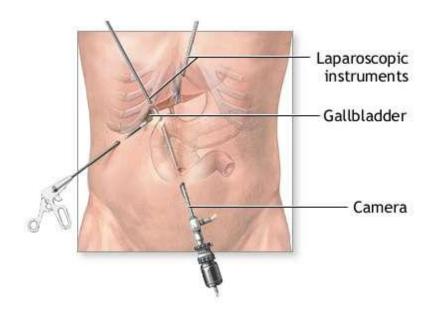

4.15: Diagram showing all the trocars in place

4.13: View of the liver and gall-Second trocar put via 10mm incision at point in the midline 6cm below xiphisternum,

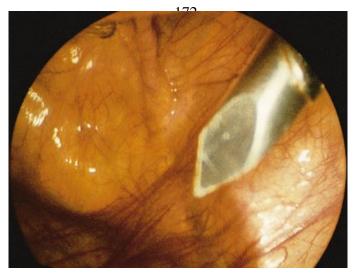

4.14: Insertion of 2nd trocar under direct vision

Third trocar put just below costal margin at right midclavicular line, fourth at midaxillary line at level of umbilicus. 3rd & 4th trocars are 5mm without sidearm for CO₂ insufflation. To avoid injury to any superficial abdominal wall vessels, the room light turned off, by help of the light of the scope the site transilluminated from inside the abdomen First trocar is usually put blindly after obtaining pneumoperitonium which is 10mm in diameter with

Chapter IV Laparoscopy in General.doc

Chapter IV Laparoscopy in General

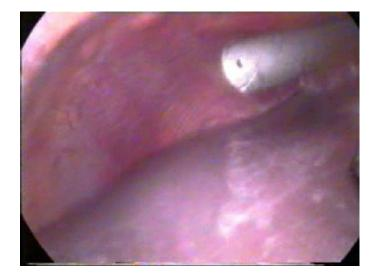

4.16: Removal of the trocars under direct vision and inspecting the ports

POST_OPERATIVE CARE

- the patient ambulated within 2-3hours
- after 2 hours oral fluid started, regular meal allowed after 6 hours
- completion of peri-operative antibiotics
- non-opiate Analgesia (spasmolytic for biliary surgery)
- Send home in few hour when fulfilling criteria of daycare discharge

Hasson open cannula insertion;

A transverse periumbilicat/incision made 2cm in length, under direct vision deepened to peritoneum, which must be grasped by hemostats and opened, then 0 absorbable suture placed on either side of the incised fascia and the trocar inserted .this give opportunity for faster pneumoperitonium.

FORMAL LAPAROSCOPY

After confirmation of right insertion of the rest of the trocars, we examine the viscera systematically, first lower abdomen then upper abdomen.

Exiting of the abdomen

At the en of the operation, second look of the surgical field is mandatory to find any bleeding or injuries, then intraabdominal pressure lowered to 5mmhg to allow any bleeding from injured veins .Now the peritoneum, particularly site of the operation irrigated by 500 to 2000cc of fluid, we examined area again for any features of injury and aspirate as much as possible from irrigated fluid

Withdrawal of the sheath of the trocars

We usually inspect the site of the trocars and withdraw them under direct vision, the last of the scope port withdrawed slowly with the telescope. The fascial defect of 10mm trocar not needs closure, on theoretical grounds alone we cannot see the closure of 1 cm defect Chapter V Laparoscopy in General.doc Chapter V Laparoscopy in General

*. Menghini G. One-second needle biopsy of the liver. Gastroenterology1958; 35:190

*. Lindner H. Grenzen und Gefahren der percutanen Leberbiopsie mit der Menghini Nadel. Dtsch Med Wochenschr 1967;92: 175177

*. Henning H, Lightdale CJ, Look D. Color atlas of diagnostic laparoscopy. New York. Thieme Medical Publishers, 1994: 23-8

*.Townsend CM, Beauchamp RD, Evers BM, Mattox KL, Sabiston Textbook of Surgery, 17th ed. St. Louis, Mo: WB Saunders; 2004:445-464

*. Jacob M, Verdeja J, Goldstein H. Minimally invasive colon resection. Surg. Laparosc. Endosc. 1991; 1: 144-55.

*. Berends FJ, Kazemier G, Bonjer HJ, Lange JF. Subcutaneous metastasis after laparoscopic colectomy. Lancet 1994; 344: 58.

*. Yamada H. Establishment of laparoscopic colectomy techinuqe and its short- and long-term outcome. J. Chiba Med. 2003; 7: 201-9.

*. Marusch F, Gastinger I, Schneider C et al. Experience as a factor influencing the indications for laparoscopic colorectal surgery and the results. Surg. Endosc. 2001; 15: 116-20

KEY REFERENCES

176

*. Linder H. Grenzen und gefahren der perkutanen leberbiopsie mit der Menghini nadel. Erfahrungen bei 80,000 leberbiopsien. Dtsch med Wochenschr. 1967;39:1751-1757

*. Boyce HW, Henning H. Diagnostic laparoscopy in1992: Time for a new look. Endoscopy 1992; 24:671-3

*. Jalan RJ, Hayes PC. Laparoscopy in the diagnosis of chronic liver disease. Br J Hosp Med 1995; 53:81-6

*. Helmreich-Becker I. Schirmacher P. Denzer U. Hensel A, Meyer zum Buschenfelde KH, Lohse AW. Minilaparoscopy in the Diagnosis of Cirrhosis: Superiority in Patients with Child-Pugh A and Macronodular Disease. Endoscopy.2003; 35: 55-60

*. Jalan RJ, Harrison DJ, Dillon JF, Elton RA, Finlayson NDC, Hayes PC. Laparoscopy and histology in the diagnosis of chronic liver disease. O J Med. 1995; 88:559-64

Chapter IV Laparoscopy in General.doc

Chapter IV Laparoscopy in General

*. Delgado S, Lacy AM, Filella X *et al*. Acute phase response in laparoscopic and open colectomy in colon cancer: randomized study. *Dis. Colon Rectum* 2001; **44**: 638–46.

*. Milsom JW, Bohm B,179ammerhofer KA, Fazio V, Steiger E, Elson P. A prospective, randomized trial comparing laparoscopic versus conventional technique in colorectal cancer surgery: a preliminary report. *J. Am. Coll. Surg.* 1998; **187**: 46–54.

*. Kockerling F, Scheidbach H. Current status of laparoscopic surgery. *Surgery* 2000; **14**: 777–8.

*. Kockerling F, Scheidbach H, Schneider C *et al.* Laparoscopic abdominoperitoneal resection: early postoperative results of a prospective study involving 116 patients. *Dis. Colon Rectum* 2000; **43**: 1503–11.

*. Scheidbach H, Schneider C, Baerlehner E. Laparoscopic anterior resection for rectal carcinoma: results of a registry. *Surg. Oncol. Clin. N. Am.* 2001; **10**: 599–609.

*. Zucker KA, Pitcher DE, Martin DT. Laparoscopicassisted colon resection. *Surg. Endosc.* 1994; **8**: 12– 18. *. Lord SA, Larach SW, Ferrara A. Laparoscopic resections for colorectal carcinoma: 3-year experience. *Dis. Colon Rectum* 1996; **39**: 148–54.

*. Dean PA, Beart RW, Nelson H. Laparoscopicassisted segmental colector as early Mayo Clinic experience. *Mayo Clin. Proc.* 1994; **69**: 834–40.

*. Patankar SK, Larach SW, Ferrara A *et al.* Prospective comparison of laparoscopic vs open resections for colorectal adenocarcinoma over a tenyear period. *Dis. Colon Rectum* 2003; **46**: 601–11.

*. Hasegawa H, Kabeshima Y, Watanabe M, Yamamoto S, Kitajima M. Randomized controlled trial of laparoscopic versus open colectomy for advanced colorectal cancer. *Surg. Endosc.* 2003; **17**: 636–40.

*. Tomita H, Marcello PW, Mislom JW. Laparoscopic surgery of the colon and rectum. *World*. *J. Surg*. 1999; **23**: 397–405.

*. Heihrich PC, Castell IV, Andus T. Interleukin-6 and the acute phase response. *Biochem. J.* 1990; **265**: 621–3.

*. Kehlet H. The surgical stress response: should it to be presented? *Can. J. Surg.* 1991; **34**: 565–7.

Chapter |V Laparoscopy in General.doc

Chapter IV Laparoscopy in General

*. Peters WR, Bartels TL. Minimally invasive colectomy: are the potential benefits realized? *Dis. Colon Rectum* 1993; **36**: 751–6.

*. Franklin ME, Ramos R, Rosenthal D. Laparoscopic colonic procedure. *World J. Surg.* 1993; **17**: 51–6.

*. Musser DJ, Boorse RC, Madera F. Laparoscopic colectomy: at what cost? *Subg. Laparosc. Endosc.* 1994; **4**: 1–5.

*. Vara-Thorbeck C, Garcia-Caballero M, Salvi M. Indications and advantages of laparoscopic-assisted colon rsection for carcinoma in elderly patients. *Surg. Laparosc. Endosc.* 1994; **4**: 110–18.

*. Leroy J, Jamali F, Forbes L *et al*. Laparoscopic total mesorectal excision (TME) for rectal cancer surgery: long term outcomes. *Surg. Endosc.* 2004; **18**: 281–9.

Chapter V Diagnostic Laparoscopy.doc

Chapter V Diagnostic Laparoscopy

DIAGNOSTIC LAPAROSCOPY 5.1: Finding of Formal Laparoscopy

Laparoscopy started by inserting the telescope via periumbilical port, inspecting all the abdominal viscera. Some time we need to put second trocar for insertion of holding and grasping forceps or retractor, biopsy forceps, irrigation or suction head. When changed to therapeutic another trocar may be inserted for completion of the procedure.

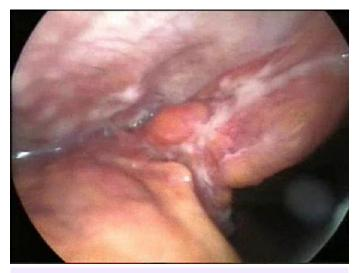

5.1; Showing carcinomatosis of the interior of the abdominal wall

DIAGNOSTIC LAPAROSCOPY

DIROMONIO 19002CORAGAL

Chapter V Diagnostic Laparoscopy.doc

Chapter V Diagnostic Laparoscopy

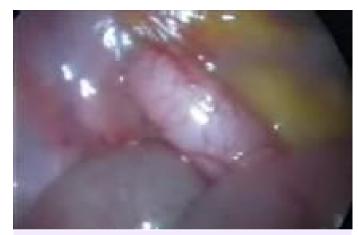

5.4: Showing carcinomatosis of the interior of the abdominal wall

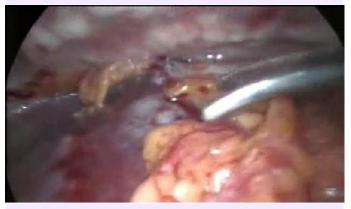

5.5: Showing carcinomatosis with adhesion of omentum to liver secondary

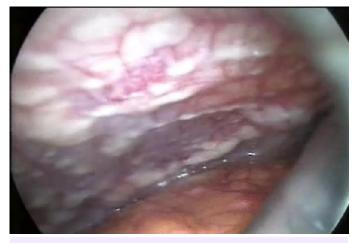

5.2: Showing carcinomatosis of the interior of the abdominal wall

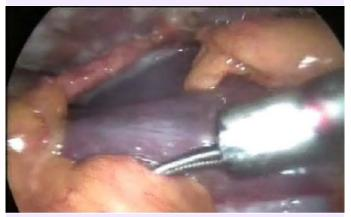

5.3: Showing adhesions of the omentum, with liver and parities

Chapter V Diagnostic Laparoscopy.doc

Chapter V Diagnostic Laparoscopy

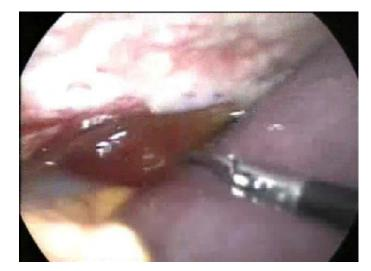

5.8: Showing ascites

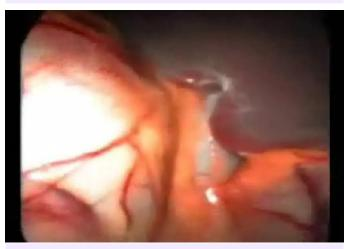

5.9: Showing dilated veins on the hepatic flexure

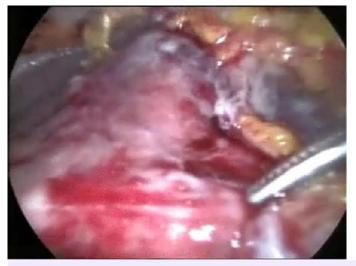

5.6: Showing secondary (metastasis) in the liver

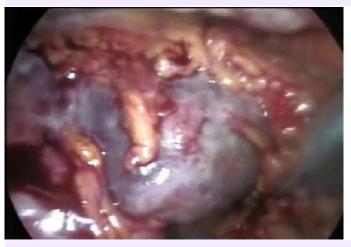

5.7: Showing secondary (metastasis) in the liver

Chapter V Diagnostic Laparoscopy.doc

Chapter V Diagnostic Laparoscopy

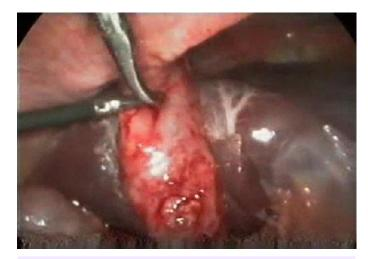

5.12: Showing acutely inflamed

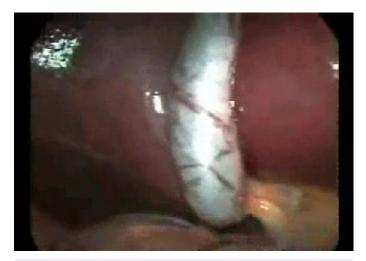

5.13: Showing varicose veins in the wall of the gallbladder

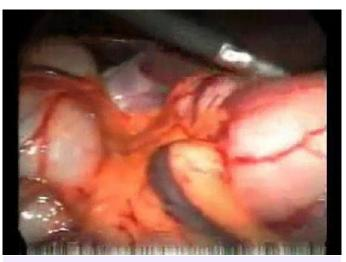

5.10: Showing dilated veins, one in the center 7mm in diameter (Portal Hypertension)

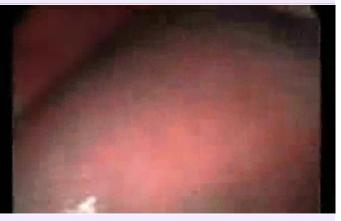

5.11: Showing normal liver

Chapter V Diagnostic Laparoscopy.doc

Chapter V Diagnostic Laparoscopy

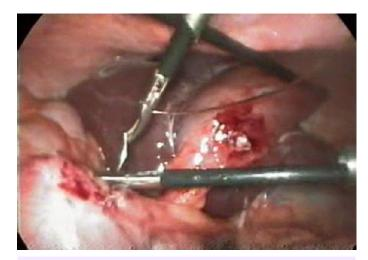

5.16: Showing plication with chromic catgut

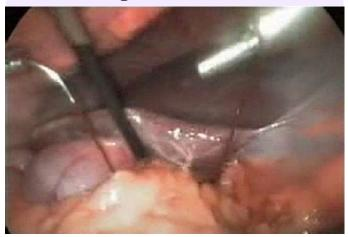

5.17: Showing Graham patch of omentum put on the perforated Ulcer

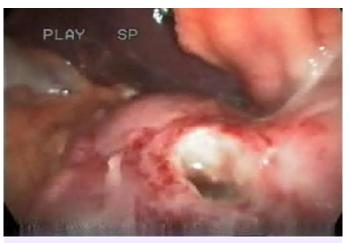

5.14: Showing perforated duodenal ulcer

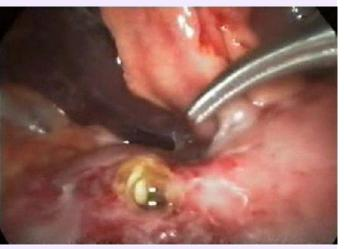

5.15: Showing bile coming out from perforated duodenal ulcer

Chapter V Diagnostic Laparoscopy.doc

Chapter V Diagnostic Laparoscopy

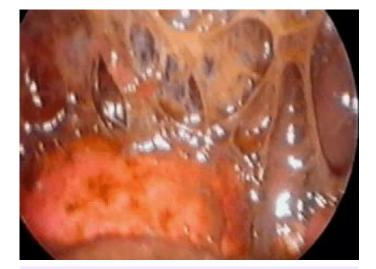

5.20: Showing severe adhesions

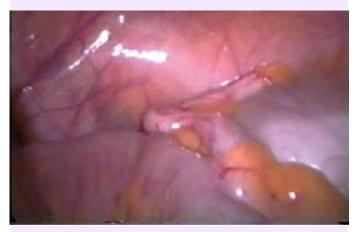

5.21: Showing inflamed appendix

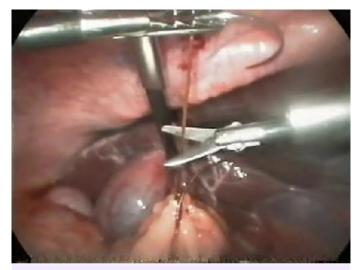

5.18: Showing completion of Graham patch and plication

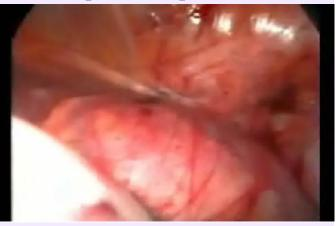

5.19: Showing severe adhesion between loops of bowel

Chapter V Diagnostic Laparoscopy.doc

Chapter V Diagnostic Laparoscopy

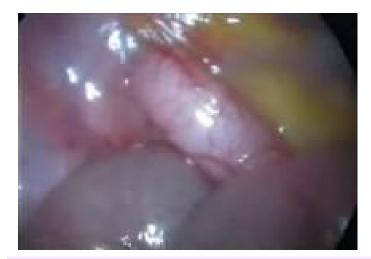

5.24: Showing suppurative appendicitis

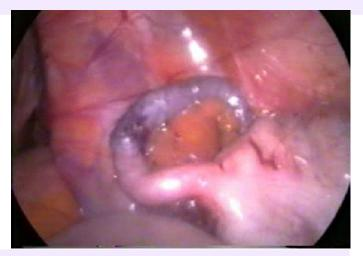

5.25: Showing gangrenous appendix

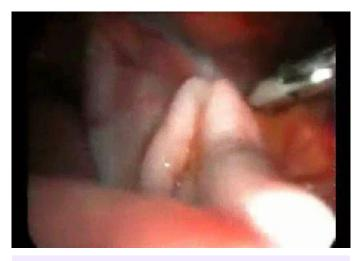

5.22: Showing inflamed appendix

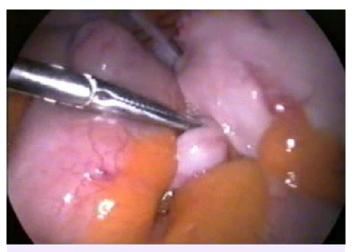

5.23: Showing normal appendix

Chapter V Diagnostic Laparoscopy.doc

Chapter V Diagnostic Laparoscopy

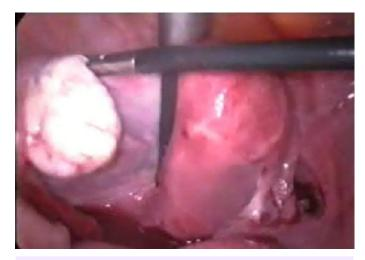

5.28: Showing normal left ovary

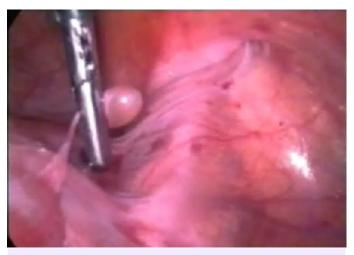

5.29: Showing Para-ovarian cyst

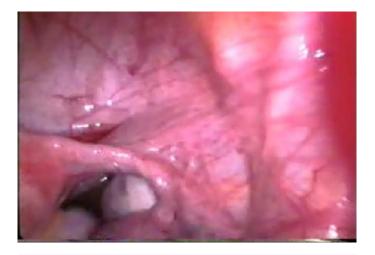

5.26: Showing blood in cul de sac

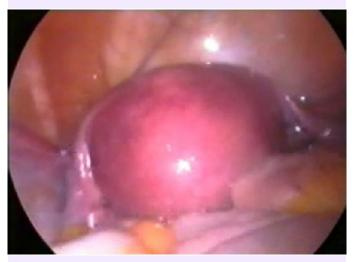

5.27: Showing gravid uterus

Chapter V Diagnostic Laparoscopy.doc

Chapter V Diagnostic Laparoscopy

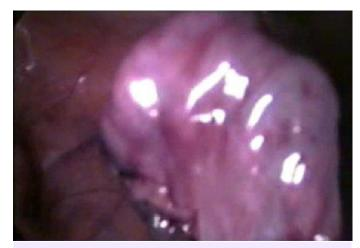

5.32: Showing contents o the cyst of previous picture

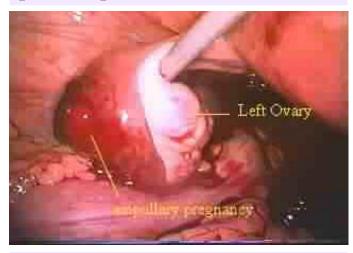

5.33: Showing Ruptured Ectopic tubal pregnancy

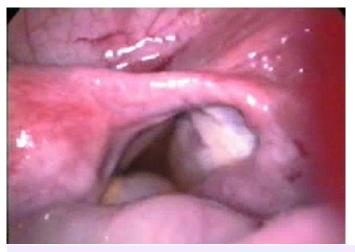

5.30: Showing right oviduct with large ovary

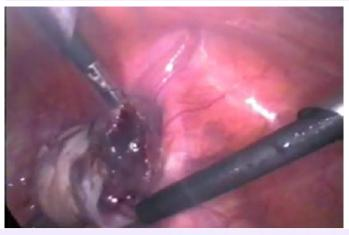

5.31: Showing Ruptured right ovarian follicular cyst (same patient of previous picture)

Chapter V Diagnostic Laparoscopy.doc

Chapter V Diagnostic Laparoscopy

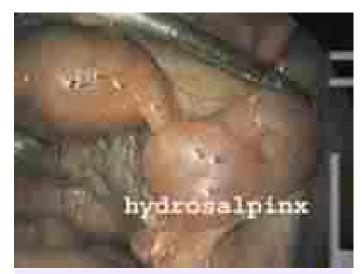

5.36: Showing right hydrosalpinx

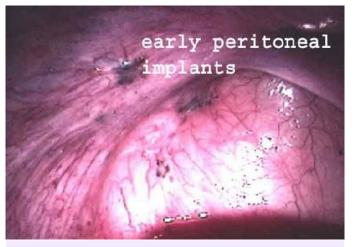

5.34: Showing Endometriosis in the peritoneum

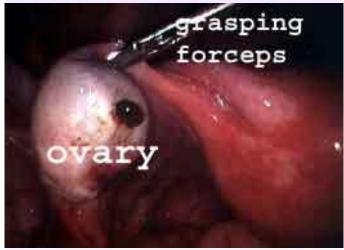

5.35: Showing Endometriosis on the left ovary

Chapter V Diagnostic Laparoscopy.doc

Chapter V Diagnostic Laparoscopy

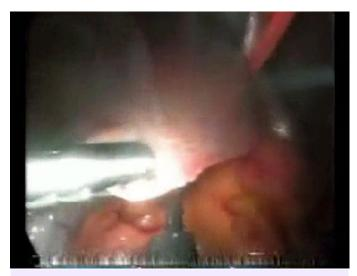

5.38: Showing taking biopsy by electrocautery from the liver



5.39: Showing biopsy sample from the liver

5.2: BIOPSY

Laparoscopy allows direct examination of large portions of the surface area of the liver, gallbladder , spleen, peritoneum, and pelvic organs.

The addition of directed biopsy increases diagnostic accuracy.. Despite the advent of newer

imaging techniques (e.g., computerized tomography, ultrasonography, magnetic resonance imaging), with Fine needle biopsy capability, laparoscopy remains a valuable tool when appropriately applied in a thoughtful diagnostic plan. When clinically indicated, even when body imaging methods are negative, laparoscopy can provide more accurate and definitive diagnostic and staging information.

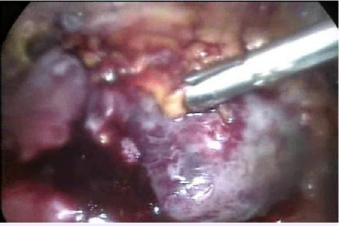

5.37: Showing taking pinch biopsy from a liver mass

Chapter V Diagnostic Laparoscopy

205

KEY REFERENCES

*. Lawrence K, McWhinnie D, Goodwin A, Doll H, Gordon A, Gray A, et al. Randomised controlled trial of laparoscopic versus open repair of inguinal hernia: early results. *BMJ* 1995; 311: 981-985.

*. Leibl B, Daubler P, Schwarz J, Ulrich M, Bittner R. Standardised laparoscopic (TAPP) versus Shouldice repair of inguinal hernia. Results from a prospective randomised and controlled trial. *Chirurg* 1995; 66: 895-898

*. Barkun JS, Wexler MJ, Hinchey EJ, Thibeault D, Meakins JL. Laparoscopic versus open inguinal herniorrhaphy: preliminary results of a randomised controlled trial. *Surgery* 1995; 118: 703-710.

*. Vogt DM, Curet MJ, Pitcher DE, Martin DT, Zucker KA. Preliminary results of a prospective randomised trial of laparoscopic only versus conventional inguinal herniorrhaphy. *Am J Surg* 1995; 169: 84-90.

*. Gallegos NC, Dawson J, Jarvis M, Hobsley M. Risk of strangulation in groin hernias. *Br J Surg* 1991;78: 1771-3.

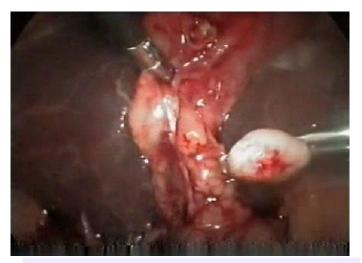

5.40: Showing taking Lymph node biopsy from porta hepatis

Colored Atlas of Laparoscopy

 $\mathsf{Chapter} \lor \mathsf{Diagnostic} \, \lfloor \mathsf{aparoscopy.doc}$

Chapter V Diagnostic Laparoscopy

*. Shulman AG, Amid PK, Lichtenstein IL. Returning to work after herniorrhaphy. *BMJ* 1994;309: 216-7.

*. B, Paterson C, Young D, O'Dwyer PJ. Pain from primary inguinal hernia and the effect of repair on pain. *Br J Surg* 2002;89: 1315-8.

*. Rasic Z, Bakula B, Zoricic I, Bevanda M, Kozomara D, Brekalo Z. Laparoscopic cholecystectomy in cirrhotic patients. *Acta Clin Croat*. 2002; 41:229-231

*. Shuto K, Kitano S, Yoshida T, Bandoh T, Mitarai Y, Kobayashi M. (1995) Haemodynamics and arterial blood gas changes during carbon dioxide and helium pneumoperitoneum in pigs. Surg Endosc. 9:1173-1178.

*. Jakimovicz J, Stultiens G, Smulders F. (1998). Laparoscopic insufflation of the abdomen reduces portal venous flow. Surg Endosc. 12:129-132

*. Kailash CS, Robert DB, Jeffrey MB, Lance DJ. (1996). Cardiopulmonary physiology and pathophysiology as a consequence of laparoscopic surgery. Chest 110:810-815

*. Tsubio S, Kitano S, Yoshida T, Bandoh T,

*. EU Hernia Trialists Collaboration. Mesh compared with non-mesh methods of open groin hernia repair: systematic review of randomized controlled trials. *Br J Surg* 2000;87: 854-9.

*. EU Hernia Trialists Collaboration Laparoscopic compared with open methods of groin hernia repair: systematic review of randomized trials *Br J Surg* 2000;87: 860-

*. Beattie PK, Foley RJE, Callam MJ Future of laparoscopic inguinal hernia surgery *Br J Surg* 2002;87: 1727-8.

*. Schoots IG, van Dijkman D, Butzelaar RMJM, van Geldere D, Simons MP Inguinal hernia repair in the Amsterdam Region 1994-1996 *Hernia* 2001;5: 37-40.

*. Bay-Nielsen M, Kehlet H, Strand L, Malmstrom J, Andersen FH, Wara P, et al Quality assessment of 26,304 herniorrhaphies in Denmark: a prospective nationwide study. *Lancet* 2001;358: 1124-8.

*. National Institute for Clinical Excellence. Guidance on the use of laparoscopic surgery for inguinal hernias: London: NICE, 2001. (Technology appraisal guidance No.18.) Chapter V Diganostic | aparoscopu.doc

Chapter V Diagnostic Laparoscopy

colectomy. Br J Anaesth 2001;87:774–777. 209

*. Schiff J, Misra M, Rendon G, Rothschild J, Schwaitzberg S. Laparoscopic cholecystectomy in cirrhotic patients. Surg Endosc (2005) 19: 1278-1281

*. Gelman S, Dillard E, Bradley EL. Hepatic circulation during surgical stress and anesthesia with halothane, isoflurane, or fentanyl. Anesth Analg 1987;66:936-43.

*. Garrison RN, Cryer HM, Howard DA, Polk HC. Clarification of the risk factors for abdominal operations in patients with hepatic cirrhosis. Ann Surg. 1984; 199:648-655.

*. Klopfenstein CE, Morel D.R, Clergue F, Pastor CM. Effects of abdominal CO2 insufflation and changes of position on hepatic blood flow in anesthetized pigs. Am J Physiol 1998;275:H900-H905

*. Friel CM, Stack J, Forse RA, Babineau TJ. Laparoscopic Cholecystectomy in Patients with Hepatic Cirrhosis: A Five-Year Experience. J Gastrointest Surg 1999;3:286-291.

*. Mahal A, Knauer C, Gregory P. Bleeding after liver biopsy. West J Med 1981; 134:11-14

Ninomiya K, Baatar D. Effects of carbon dioxide pneumoperitoneum on 2020 modynamics in cirrhotic rats. (2002). Surg Endosc. 16:1220-1225

*. Toens C, Schachtrupp A, Hoer J, Junge K, Klosterhalfen B, Schumpelick V. A porcine modelof the abdominal compartment syndrome. Shock 2002;18:316-321.

*. Gutt CN, Kim ZG, Schemmer P, Krahenbuhl L, Schmedt CG. Impact of laparoscopic and conventional surgery on Kupffer cells, tumor associated CD44 expression, and intrahepatic tumor spread. Arch Surg 2002;137:1408-1412.

*. Tan M, Xu FF, Peng JS, Li DM, Chen LH, Lv BJ, Zhao ZX, Huang C, Zheng CX. Changes in the level of serum liver enzymes after laparoscopic surgery. World J Gastroenterol 2003;9:364-367.

*. Saber AA, Laraja RD, Nalbandian HI, Pablos-Mendez A, Hanna K: Changes in liver function tests after laparoscopic cholecystectomy: Not so rare, not always ominous. Am. Surg 2000;66:699-702.

*. Kotake Y, Takeda J, Matsumoto M, Tagawa M, Kikuchi H: Subclinical hepatic dysfunction in laparoscopic cholecystectomy and laparoscopic

Colored Atlas of Laparoscopy

Chapter V Diagnostic Laparoscopy.doc

Chapter V Diagnostic Laparoscopy

laparoscopy in focal parenchymal disease of the liver. *Endoscopy*. 1992; 24:682-6

*.Jeffers LJ, Findor A, Thung SN et al. Minimizing sampling error with laparoscopic guided liver biopsy of the right and left lobes. *Gastrointest Endosc* 1991; 37: A266 *.Piccinino F, Sagnelli E, Pasquale G, Giusti G. Complications following percutaneous liver biopsy: multicenter retrospective study on 68,276 biopsies. *J Hepatol* 1986;2:165-73 *. Gaiani S, Gramantieri L, Venturoli N. What is the criterion for differentiating chronic hepatitis from compensated cirrhosis? A prospective study comparing ultrasonography and percutaneous liver biopsy. *J Hepatol*1997; 27: 979–985

*. Ferral H, Male R, Cardiel M, Munoz L, Ferrari FQ. Cirrhosis: diagnosis by liver surface analysis with high frequency ultrasound. *Gastrointest Radiol*. 1992; 17:74-8

*. Simonovski V. The diagnosis of cirrhosis by high resolution ultrasound of the liver surface. *Br J Radiol*.1999; 72:29-34

*. Colli A, Fraquelli M, Andreoletti M, Marino B, Zuccoli E, Conte D. Severe liver fibrosis or cirrhosis: Accuracy of US for detection- Analysis of 300 cases. *Radiology* 2003; 227:89-94

*. Needleman L, Kurtz AB, Rifkin MD, Cooper HS, Pasto ME, Goldberg BB. Sonography of diffuse benign liver disease: accuracy of pattern of recognition and grading. *AJR* 1986; 146:1011-5

*. Leuschner M, Leuschner U. Diagnostic

Chapter VI Laparocpic Procedures.doc

Chapter VI Laparoscopic Procedures

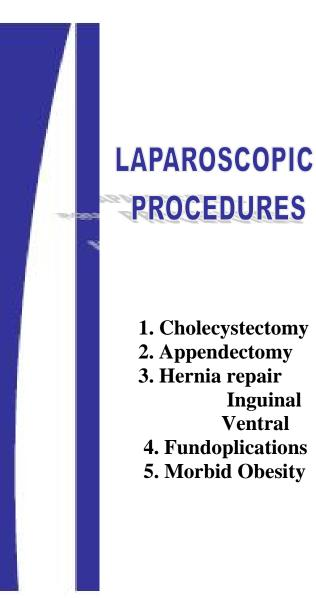

Chapter VI Laparoscopic Procedures

Laparoscopic cholecystectomy (LC) is the gold standard technique for symptomatic cholelithiasis and one of the most frequently performed procedures in surgery. LC has substituted traditional cholecystectomy due to a more comfortable postoperative period than the open approach . Many authors have evaluated the safety and the initial results of LC in the ambulatory setting. However, ambulatory LC remains controversial. In the USA, LC is regularly performed as a day care procedure in patients with uncomplicated gallstone disease.

The results of LC in day-care facilities are publications on ambulatory LC have focused on the need for selection criteria and in the safety of the ambulatory management. LC for symptomatic cholelithiasis is safe and feasible; it should be the first choice before resorting to open surgery. In patients with acute cholecystitis as compared to chronic choleystitis, there is an increased conversion rate, longer operation time, longer hospital stay, and higher incidence of gallbladder perforation without an increase in the incidence of bile duct injuries (BDI). Male

6.1.1: LAPAROSCOPIC COLECYSTECTOMY

Since Mouret performed the first laparoscopic cholecystectomy in 1989 in Lyon, France, this laparoscopic procedure has become the standard surgical treatment worldwide for biliary cholelithiasis. The new technique was used for many intra-abdominal benign lesions, including inguinal hernia repair, Nissen procedure, gastric banding for morbid obesity, splenectomy, living donor of kidney, spinal disease and in the gynecological fields. The first reported laparoscopic colorectal surgery for malignant colon lesions was done by Jacob in 1991, and these issues become of concern again and again. In 1994, Berends reported 21% port site metastasis afte rlaparoscopic surgery for colorectal cancer.2 Some surgeons Stopped doing the operation, but other vigorous enthusiastic

Chapter VI Laparocpic Procedures.doc

Chapter VI Laparoscopic Procedures

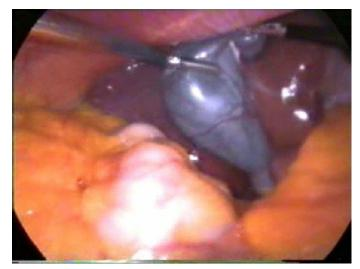

6.1.1.3: Grasping the body temporarily for better grasp of the Hartman's"

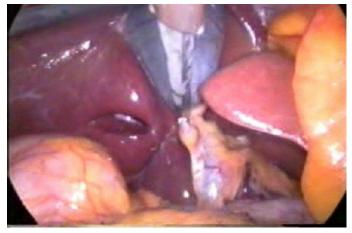

6.1.1.4: Grasping the Hartman's pouch

patients have a longer operation time and higher conversion rate than female patient

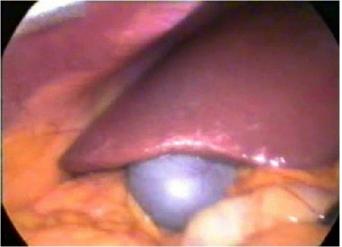

6.1.1.1; Showing laparoscopic view of liver and gallbladder

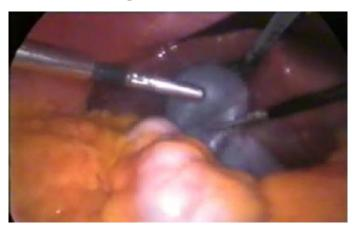

6.1.1.2: Grasping gallbladder in the fundus

Chapter VI Laparocpic Procedures.doc

Chapter VI Laparoscopic Procedures

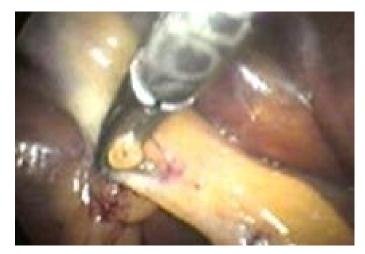

6.1.1.7: Making a window in the peritoneal covering at neck of the

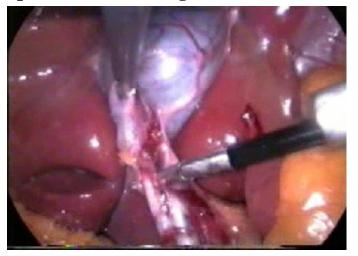

6.1.1.8: Exploration of the cystic duct

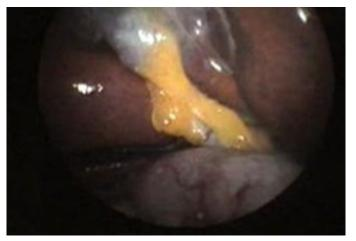

6.1.1.5: Showing hepatoduodenal ligament

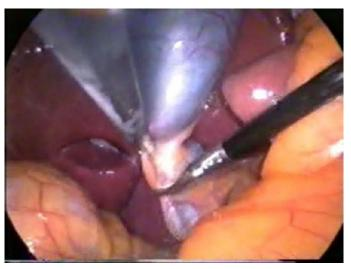

6.1.1.6; Dissection cystic duct

Chapter VI Laparocpic Procedures.doc

Chapter VI Laparoscopic Procedures

6.1.1.10: View of the cystic duct

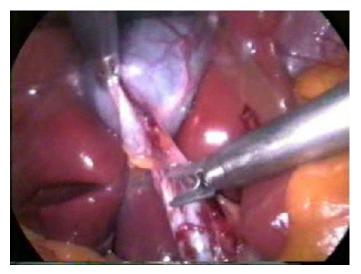

6.1.1.11: Adhesiolysis near cystic

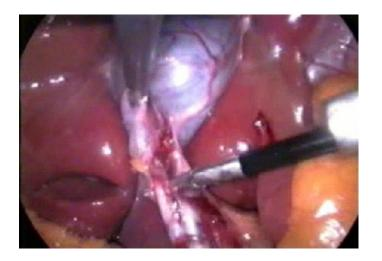

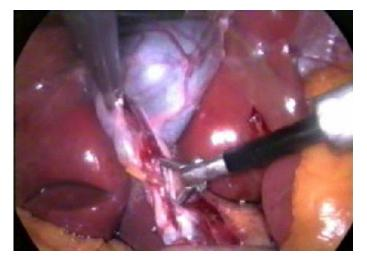

6.1.1.9: Exploration of the cystic duct

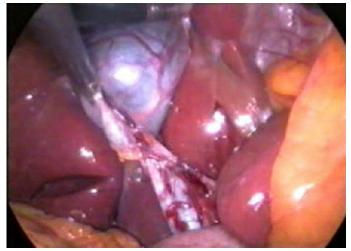

Color Atlas of Laparoscopy Chapter VI Laparocpic Procedures.doc Chapter VI Laparoscopic Procedures

6.1.1.14: Clipper is in

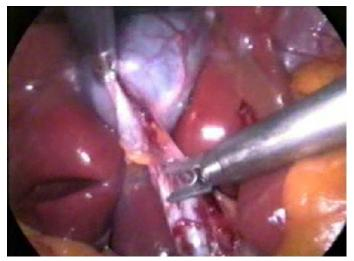

6.1.1.15: Clipping the cystic duct

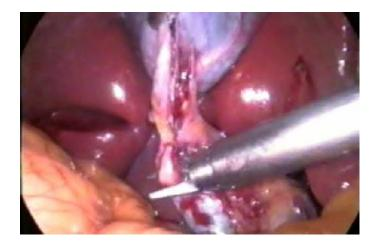

6.1.1.12: View of the dissected cystic

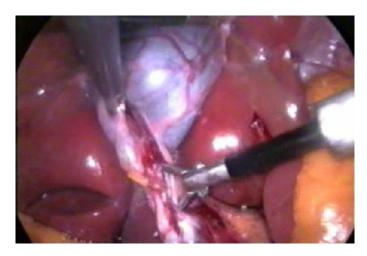

6.1.1.13: Dissecting the cystic duct

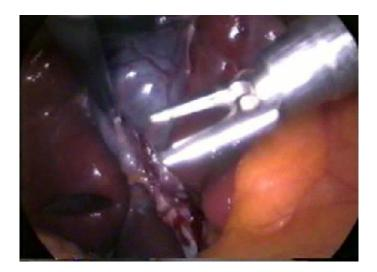

Chapter VI Laparocepic Procedures.doc Chapter VI Laparoscopic Procedures

6.1.1.18: Scissors is in

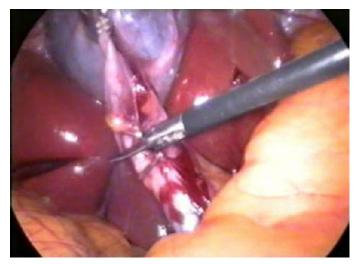

6.1.1.19: Cutting of the cystic duct between proximal and distal clips

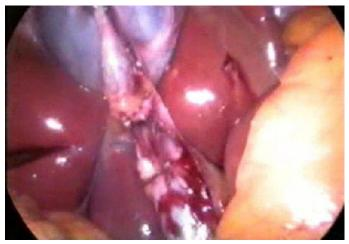

6.1.1.16: Clipper on the cystic duct for proximal clipping

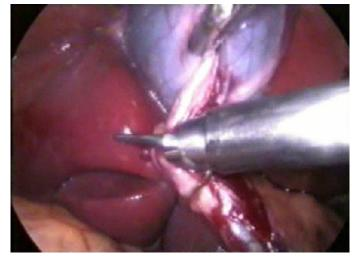

6.1.1.17: Clipper on the cystic duct for distal clipping

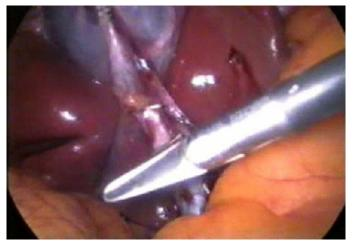

Color Atlas of Laparoscopy

Chapter VI Laparocepic Procedures.doc Chapter VI Laparoscopic Procedures

6.1.1.22: Fine dissection of the cystic artery by the hook

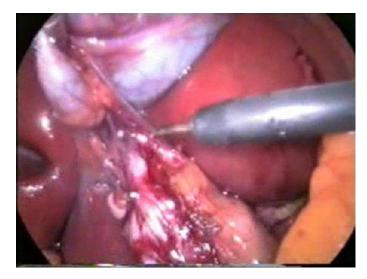

6.1.1.23: Control of the artery by clipping or by coagulation and cutting

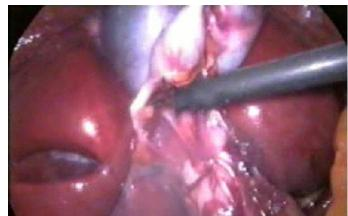

6.1.1.20: Showing cut ends of the cystic duct

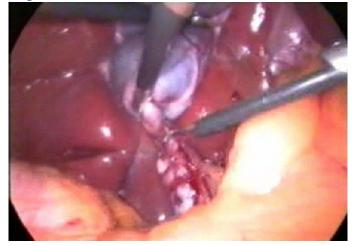

6.1.1.21: Diathermy hook is in

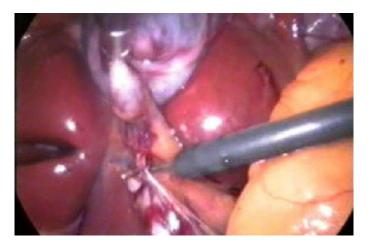

Chapter VI Laparoscopic Procedures

6.1.1.26: Start of removing the gallbladder from its bed by the

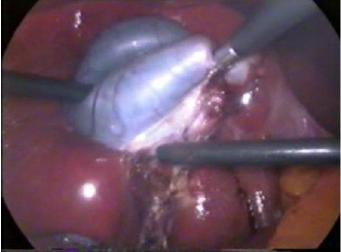

6.1.1.27: Removing the gallbladder from its bed by the hook from right

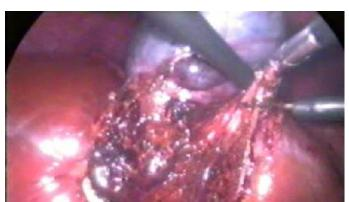

6.1.1.24: Cauterization of the artery in 2cm apart points then cutting in

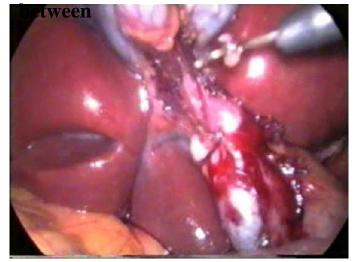

6.1.1.25: Cut ends of the artery

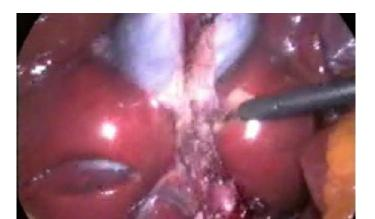

Chapter VI Laparocepic Procedures.doc Chapter VI Laparoscopic Procedures

6.1.1.30: End of removing the gallbladder from its bed by the

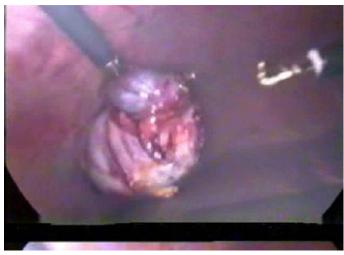

6.1.1.31: Free gallbladder

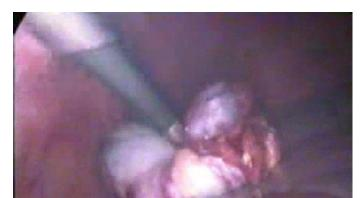

6.1.1.28: Removing the gallbladder from its bed by the hook from left

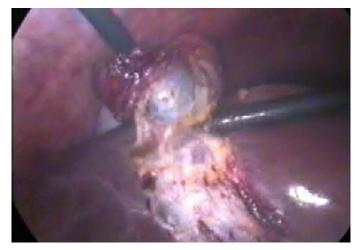

6.1.1.29: Removing the gallbladder from its bed by the hook

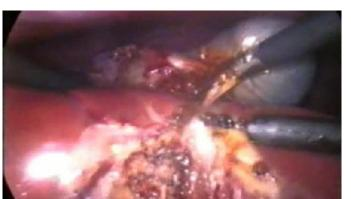

Chapter VI Laparocepic Procedures.doc Chapter VI Laparoscopic Procedures

6.1.1.34: Extraction of the gallbladder via 10mm trocar

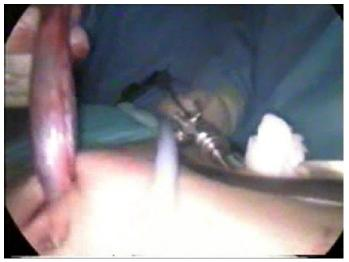

6.1.1.35: Gall bladder pulled out of the abdomen

6.1.1.32: Free gallbladder put on the liver

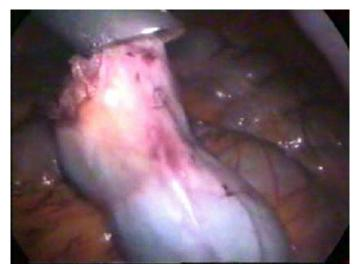

6.1.1.33: Extraction of the gallbladder, grasping cut cystic

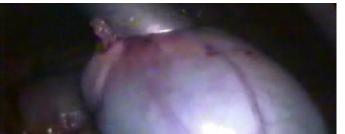

Chapter VI Laparocpic Procedures.doc Chapter VI Laparoscopic Procedures

6.1.2.1: The fundamental principle is to catch and remove the adherent omentum or fibrous band as near as possible to the gallbladder

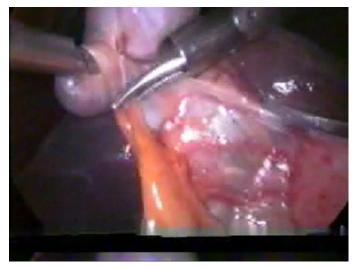

6.1.2.2: Catch and remove the adherent omentum or fibrous band as near as possible to the gallbladder

234 6.1.2: Adhesions during laparoscopy

Some time from previous operations or from chronic cholecystitis we will face different degrees of adhesions in the field, or of gallbladder to the surrounding which need patient and delicate dissection and adhesiolysis to make the field optimal for procedure

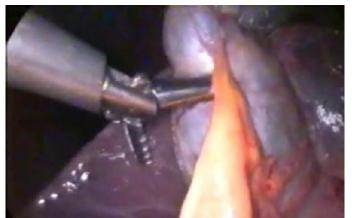



Chapter VI Laparoscopic Procedures

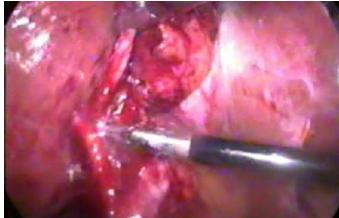

6.1.2.4: Adhesiolysis near cystic

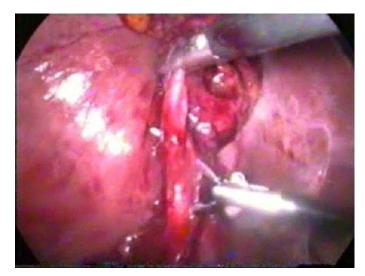

6.1.2.5: Dissecting cystic duct

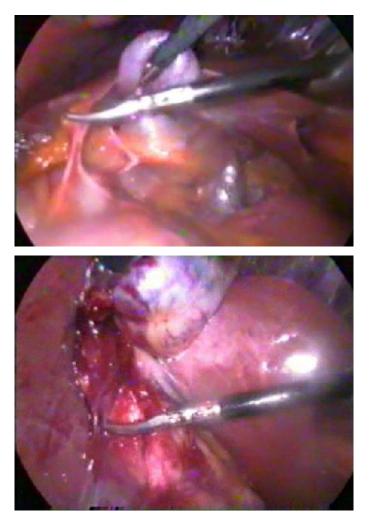

6.1.2.3: Continue the dissection in same manner

Chapter VI Laparocpic Procedures.doc

Chapter VI Laparoscopic Procedures

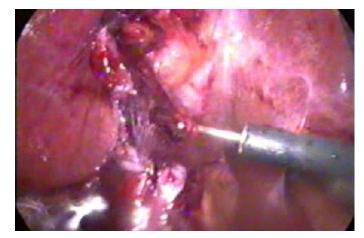

6.1.2.8: Cystic artery after adhesiolysis

239

6.1.3: LAPAROSCOPY For Acute Cholecystitis

* Under general anesthesia, the patient is placed in a supine position. Abdominal access and pneumoperitoneum are achieved using an open Hasson approach below the umbilicus.
* Pneumoperitoneum maintained with carbon dioxide gas at a pressure of 10 mmHg during the surgery.

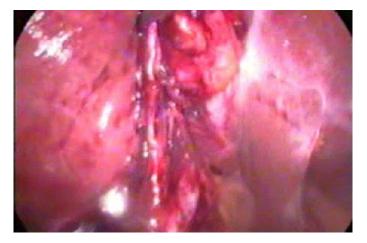

6.1.2.6: Callot triangle after adhesiolysis

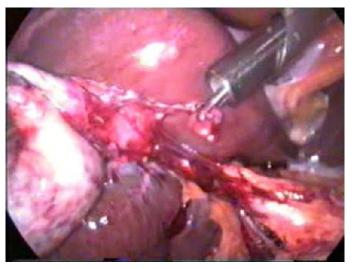

6.1.2.7: Lymph node excised, usually it is near the cystic artery

Chapter VI Laparocpic Procedures.doc

Chapter VI Laparoscopic Procedures

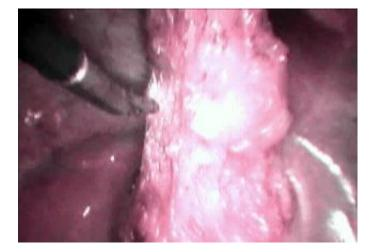

6.1.3.1: Adhesiolysis

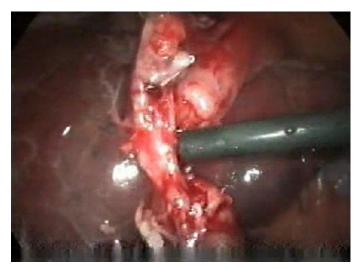

6.1.3.2: Dissection of the cystic artery after adhesiolysis

* Three additional trocars are inserted in the upper abdomen. The cystic duct and artery are ligated using metalic or absorbable clips.

* Intraoperative cholangiography must perform in selected patients in preoperative examination.

* Such as drip infusion cholangiography or magnetic resonance cholangiography, could not detect the bile duct clearly.

* After the gallbladder was freed by dissection, the specimen is extracted using a retrieval bag through the umbilical wound.

* A Penrose drain may be placed at the liver bed and the abdominal wall sutured.

* The operative times, intraoperative blood loss, intraoperative complications, rates of conversion to

open surgery and reoperation, hospital stay and morbidity and mortality are 240re in comparison to elective cholecystectomy.

* The intraoperative blood loss determined by weighing the aspirated blood and blood-soaked gauze.

.

Following groups are suitable for day case surgery

Criteria for day-only admission

Live within 30 min drive from hospital Access to private transport Responsible adult with patient for 24 h postoperatively American Society of Anesthesiologists classification of 3 or less Attendance at a preadmission clinic

Chapter VI Laparocpic Procedures.doc

Chapter VI Laparoscopic Procedures

6.1.3.4: Lymph Node on the cystic artery

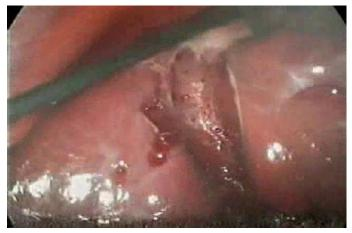

6.1.3.5: Peeling of gallbladder from its bed is easy

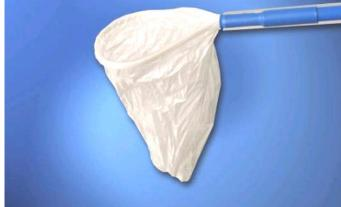

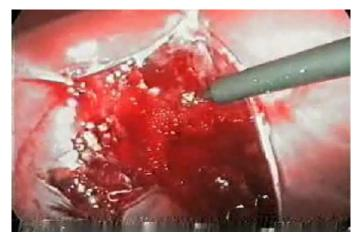

6.1.3.3: Haemostasis of the bed of gallbladder by coagulation

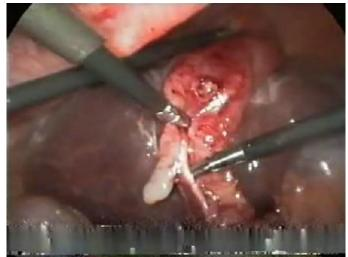

Color Atlas of Laparoscopy	Color Atlas of Laparoscopy	
Chapter VI Laparocpic Procedures.doc	Chapter VI Laparoscopic Procedures	
	no when Frank infected themes and in	_

٦, ١, ٣, ٦: For infected tissue and in case of suspected carcinoma tissue retrieval bag should be use

6.2: LAPAROSCOPIC APPENDECTOMY

The principles behind laparoscopic appendectomies are similar to those for other laparoscopic procedures

All patients should have an indwelling urinary catheter and nasogastric tube inserted prior to trocar insertion.

244

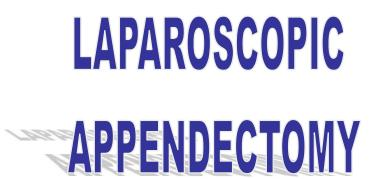

Chapter VI Laparocpic Procedures.doc

Chapter VI Laparoscopic Procedures

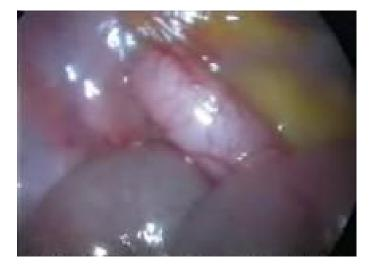

6.2.2: Showing Caecum and suppurative appendicitis

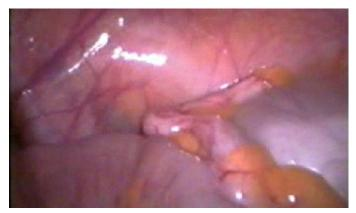

6.2.3: Showing Caecum and catarrhal appendicitis

The surgeon frequently stands to the patient's left with the video monitor at the foot of the table, or to the patient's right. **Pneumoperitoneum** is established and a 10-mm trocar cannula is inserted through the umbilicus.

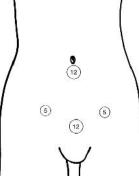

6.2.1: Showing Sites of the trocars A in lower abdominal laparoscopy

placed through the cannula and the peritoneal cavity is inspected.

Next, a 10-mm trochar is 4 introduced into the suprapubic region in the midline and additional 5-mm ports placed in either the right upper or lower quadrant.

Exposure is facilitated by placing the patient in the Trendelenburg position, right side up. Generally the cecum is easily visualized and the appendix easily identified. Chapter VI Laparocpic Procedures.doc Chapter VI Laparoscopic Procedures

6.2.5: Showing Cecum and catarrhal appendicitis

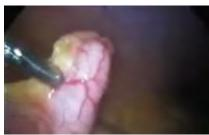

6.2.6: Grasping mesoappendix

The mesoappendix is divided with a stapling device or by using electrocautery for dissection and clips or a ligating loop to secure the appendiceal artery.

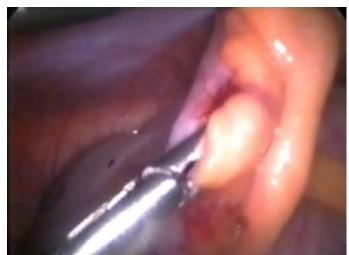

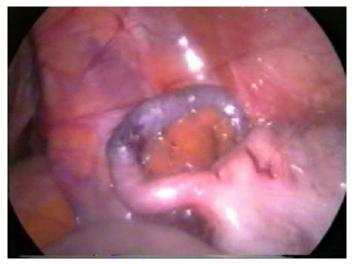

6.2.4: Showing gangrenous appendicitis

Gentle traction can be applied to the mesoappendix by retracting the tip of the appendix with an atraumatic grasper placed through the right upper quadrant trocar.

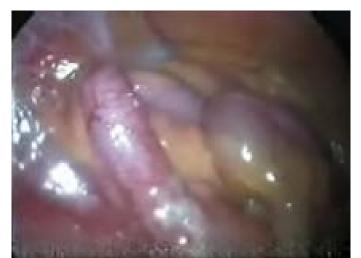

Chapter VI Laparoscopic Procedures

6.2.7: Showing Cauterization of the marginal appendicular artery

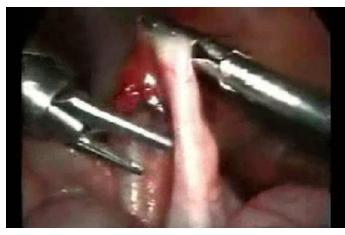

6.2.7: Clipping of the appendix near the base

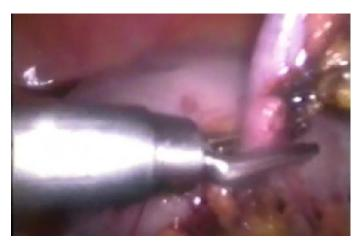

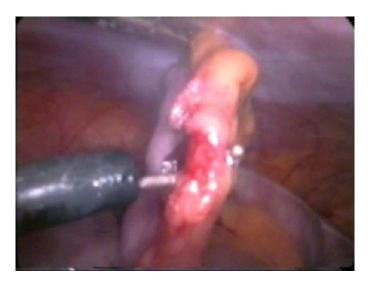

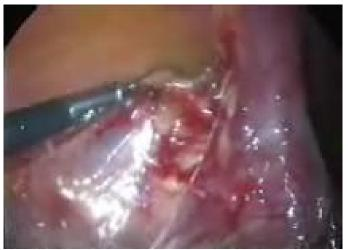

Chapter VI Laparocpic Procedures.doc Chapter VI Laparoscopic Procedures

Alternatively, the appendix could be divided using a stapling device.

6.2.10: Second option to ligate the appendix with endoloop

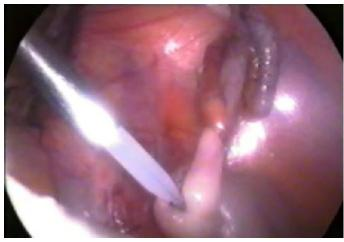

6.2.11: Secure the knot with the Knot tier of the endoloop

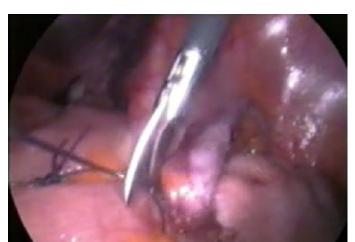

6.2.8: Second clip on the appendix

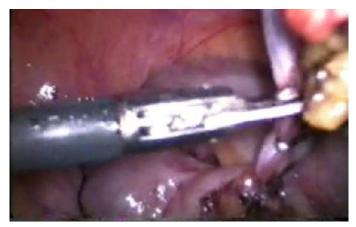

6.2.9: The appendix is divided with scissors or electrocauterization. **Invagination of the appendiceal** stump is not routinely performed.

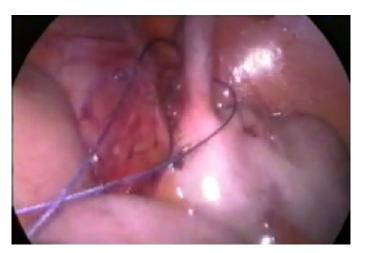

Chapter VI Laparocepic Procedures.doc Chapter VI Laparoscopic Procedures

6.2.14: Grasping the cut (Proximal) end of the appendix

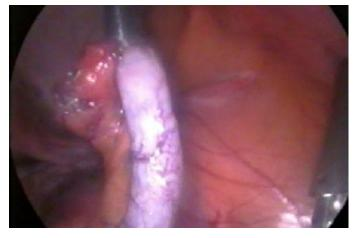

6.2.15: Removal of the appendix via umbilical trocar

255

6.2.12: Cutting the rest of the endoligature

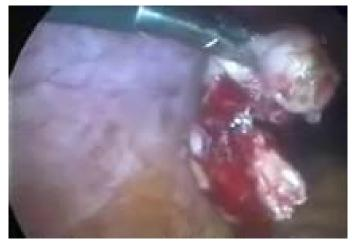

6.2.13: Freed appendix

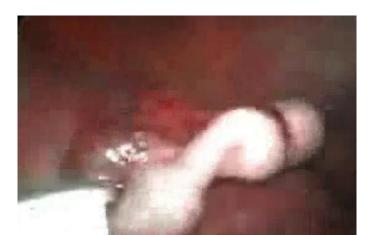

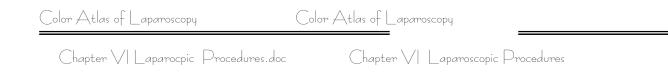

6.3: Hernia



Chapter VII aparocpic Procedures.doc Chapter VII aparoscopic Procedures

* Total extraperitoneal repair (TEP)

- The general anesthesia and • the pneumoperitoneum required as part of the laparoscopic procedure do increase the risk in certain groups of patients.
- The laparoscopic hernia repair may also be more difficult in patients who have had previous lower abdominal surgery.
- The elderly may also be at increased risk for • complications with general anaesthesia combined with pneumoperitoneum.

Trans-abdominal Pre-peritoneal repair of Inguinal Hernia

* After general anesthesia, putting nasogastric tube and Foley's catheter, the patient put in supine position, by putting the table head vo degree down. Pneumoperitoneum created in usual way

* Periumblical port vcm long, create for the telescope, later two incisions omm long done on right and left v w below ad medial to anterior superior iliac spine.

* Try to find following anatomical landmarks



6.3.1: Inguinal

2011 E.C.E. Hernia

258

6.3.1.1.Transabdominal preperitoneal mesh repair (TAPP)

Chapter VI Laparoscopic Procedures

- 1. Dissect the peritoneal flap towards the iliac vessels inferiorly and towards anterior abdominal wall superiorly.
- 2. Cooper's ligament, arch of transverses abdominus, conjoint tendon and Iliopubic tract should be seen.
- 3. Separate the elements of the spermatic cord from the peritoneal sac.

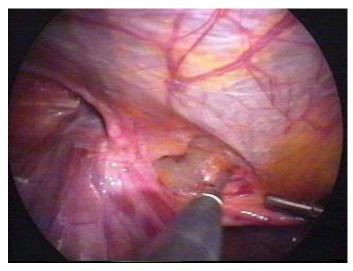

6.3.1.1.2: Dissection of pre peritoneal space

Epigastric vessels should be safe guarded

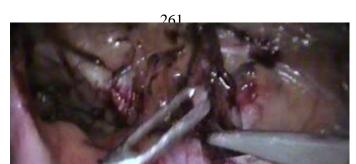

6.3.1.1.1:

- 1. Medial umbilical ligament,
- 2. Inferior Epigastric vessels,
- 3. Spermatic vessels,
- 4. Vas deferens,
- 5. External iliac vessels in "Triangle of Doom", Dissection should be avoided in the "triangle of doom" which is bounded medially by the vas deferens and laterally by the gonadal vessels.
 6. Indirect defect

Dissection of the pre-peritoneal space

Incision begins just above and 4 cm lateral to the outer margin of the deep $ring_{260}$

peritoneum incised medially almost up to the midline

Chapter VII aparocepic Procedures.doc Chapter VII aparoscopic Procedures

6.3.1.1.4: Dissection starts with opening the peritoneum lateral to the medial umbilical fold in order to identify Cooper's ligament

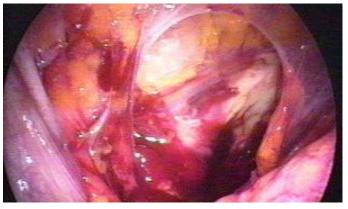

6.3.1.1.5: Cooper's ligament has been exposed from the pubic tubercle down to

femoral vessels and vas deference

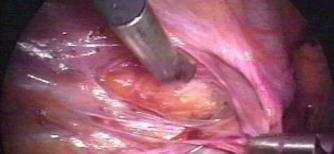

6.3.1.1.3: Dissection should be started with opening the peritoneum lateral to the medial umbilical fold in order to identify Cooper's ligament. Dissect the spermatic cord from the peritoneum by separating the elements of the spermatic cord from the peritoneum and peritoneal sac

The important landmarks of laparoscopic hernia repair are the pubic bone and inferior eipgastric vessels.

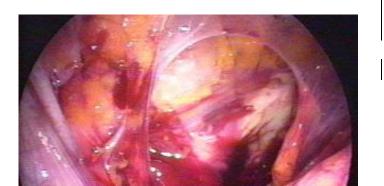

Chapter VI Laparoscopic Procedures

With stapling the mesh ,intraabdominal cov pressure must be reduced to smm Hg

al cor

6.3.1.1.8: An 8 by 12cm mesh patch inserted.

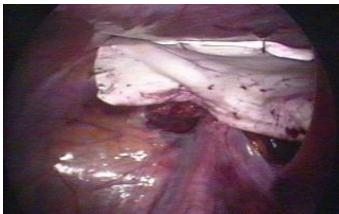

6.3.1.1.9: Put on the defect and sutured in place by stapler

6.3.1.1.6: The ileopubic tract lateral to the internal ring is exposed.

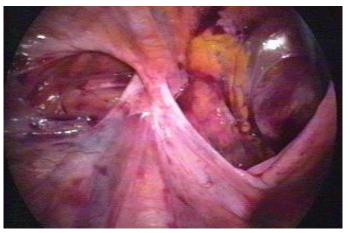

6.3.1.1.7: The dissection is complete .the sac left in place

264



Chapter VI Laparoscopic Procedures

6.3.1.2: Total extraperitoneal repair (TEP)

Approach to preperitoneal space.

Insertion of trocar

An wmm port is introduced without its sharp tip with a laparoscope in an angle of about r. degree. A small pre peritoneal pocket is created by manipulating laparoscope in sweeping manner

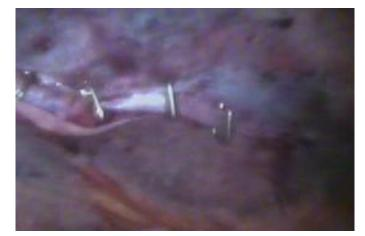

6.3.1.1.10: Peritoneum flap is replaced over the mesh and it is closed either by staple or suture

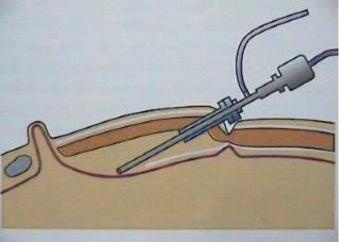

Chapter VI Laparoscopic Procedures

Dissection of preperitoneal space and cord structures in TEP.

I n totally extraperitoneal repair of hernia dissect the spermatic cord from the peritoneum by separating the elements of the spermatic cord from the peritoneum and peritoneal sac.

Dissection should be continu@@antil the peritoneum has reached the iliac vessels inferiorly. Mesh in appropriate size usually voXvo Cm is used.

Mesh should be rolled and load backward in one of the port. Mesh should be fixed by stapling first in its middle part three finger above the superior limit of the internal ring.

In totally extraperitoneal repair we do not need much staple because peritoneum in not breached and once the gas from pre-peritoneal space is removed it will place the mesh in its proper position.

ז,ד,ז,ז,ז: Sweeping movement of telescope

A balloon dissector should be introduced with telescope and balloon is **26** Mated for further dissection of the pre-peritoneal space.

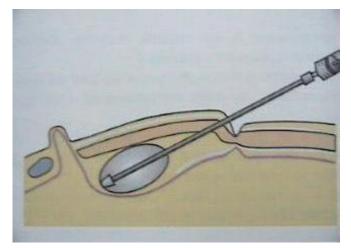

ז,ד,ז,ז,ז: Balloon dilatation is helpful in TE

Insert two additional ports on one \circ mm trocar on the midline at a midway distance between the umbilicus and symphysis pubis and another $1 \cdot \Box_{11}$ mm Trocar below and medial to the right anterior iliac spine.

Color Atlas of Laparoscopy	Color Atlas of Laparoscopy
Chapter VI Laparocpic Procedures.doc	Chapter VI Laparoscopic Procedures

6.3.2:Ventral

Hernia

269

6.3.2.1: Site of the ports and direction of the trocars

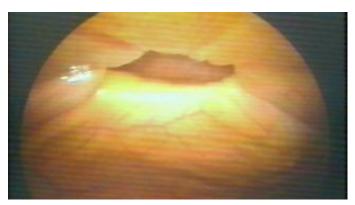

6.3.2.2: Showing laparoscopic view of a ventral hernia just to the left of the midline

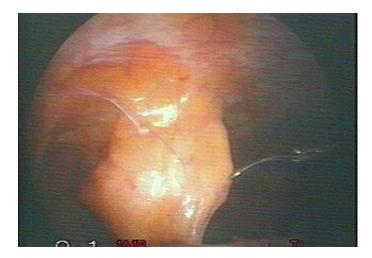

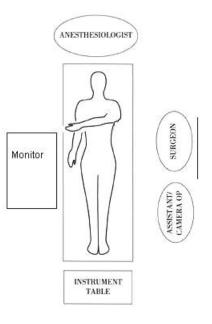

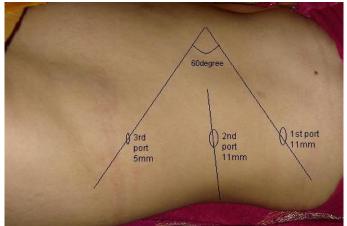

Chapter VI Laparocepic Procedures.doc Chapter VI Laparoscopic Procedures

6.3.2.5: The hernia sac is being inserted into a pleatman sac for removal

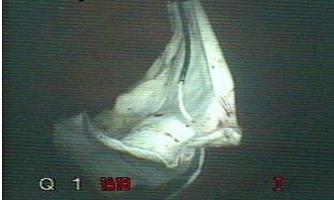

6.3.2.6: A Gore-Tex dual-mesh patch measuring 8 by 12 cm. in size is taken and prepared by tying sutures to all four corners

6.3.2.3: The sac is now being everted for excision.

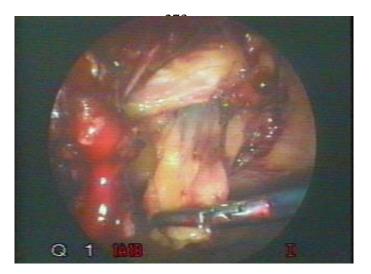

6.3.2.4The sac is now being excised

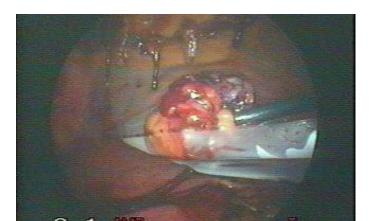

274

Chapter VI Laparocpic Procedures.doc Chapter VI Laparoscopic Procedures

6.3.2.8: The completed repair is shown

Recently a technique of using proline suture to fix the mesh with anterior abdominal wall is used with the help of suture passer or looping technique with the help of Veress needles canulla. The main idea of this method is to reduce the cost of surgery, but there is increased chance of infection and adhesion with this method. We also lack any long term randomized controlled trial to prove the outcome of this external suture technique to fix the mesh in ventral hernia repair.

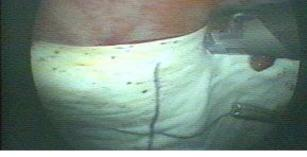

6.3.2.7: A hernia stapler is then used to secure the patch sides to the fascia.

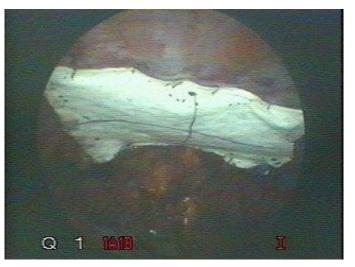

276

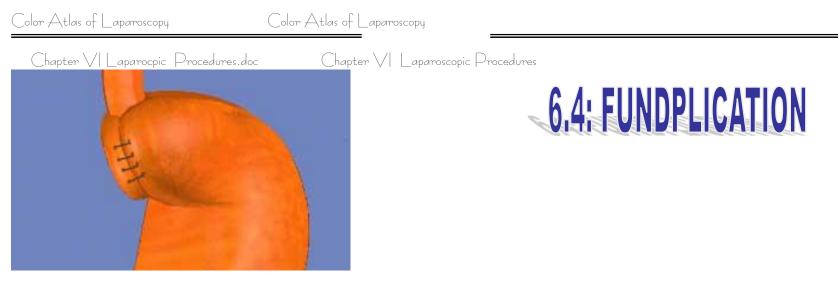

٦,٤,١: ٣٦٠ degree Nissen Fundoplication

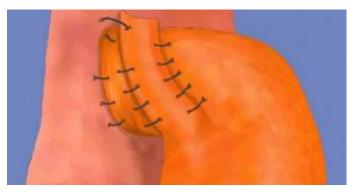

٦,٤,٢: ۲۷· degree Toupet Fundoplication

278

Although Nissen total fundoplication is the most commonly performed procedure, partial fundoplication, either anterior or posterior, is becoming more acceptable because of lower risk of long term complication. The rn. degrees Nissen Types of Fundoplication,77

The viv degrees Nissen fundoplication (NF) has been the standard operation for Gastro Esophageal Reflux, but is associated with substantial rates of, "gas bloat," gagging and dysphasia

Chapter VI Laparocpic Procedures.doc

Chapter VI Laparoscopic Procedures

5. A 5 mm port is positioned in the left mid clavicular line immediately below the costal margin. This port is mainly used for a forceps which will hold the tape encircling the oesophagus

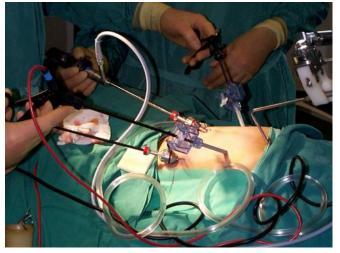

6.4.3: Formal diagnostic laparoscopy performed,

To make the procedure easy first we try to show you some pictures, showing main steps of the procedure, and then we will see the steps in real images

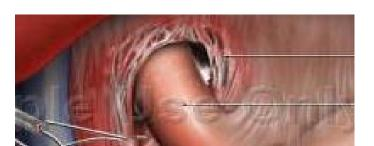

fundoplication (NF) has been the standard operation for Gastro Esophageal Reflux (GER), but is associated with substantial rates of recurrence, "gas bloat," gagging, and dysphagia. most surgeon believe that the Toupet fundoplication (TF), a vv· degrees posterior wrap originally described in conjunction with myotomy for achalasia, has fewer complications, and its long-term outcome in compared with Nissen Fundoplication is favorable both in children as well as adults.

PROCEDURE: Under general anesthesia, The patient is placed on the operating table with the legs in stirrups, the knees slightly bent and the hips flexed approximately 10°. The operating table is tilted head up by approximately 15 degree pneumoperitoneum created, ports inserted:

- 1. A 10mm camera port 5cm above the umbilicus.
- 2. A 5mm port in the right upper quadrant.
- 3. A port, with a variable 5-10 mm is in the left upper quadrant a mirror image of the one on the patient's right.
- Nathanson liver retractor is inserted through a 5 mm incision in the midline, extending from skin to the peritoneal cavity,

Chapter VI Laparocepic Procedures.doc Chapter VI Laparoscopic Procedures

6.4.6: The operation starts by dividing the gastrohepatic and phrenoesophageal ligaments exposing the GE junction

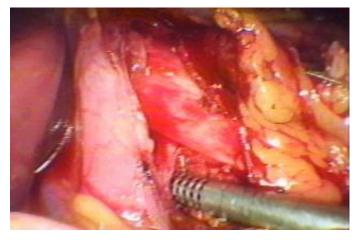

6.4.7: The right crura have been dissected free, & the esophagus is being recognized.

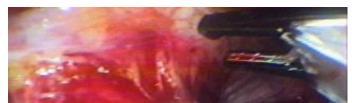

6.4.4: Suturing of the cruras

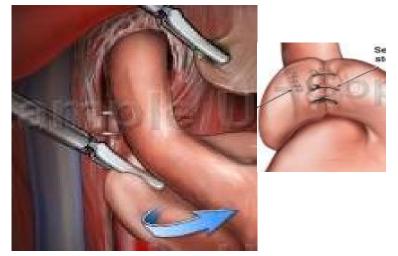

6.4.5: Wrapping of the esophagus with fundus and suturing of the fundal folds anterior to the esophagus



Color Atlas of Laparoscopy Color Atlas of Laparoscopy Chapter VI Laparocpic Procedures.doc Chapter VI Laparoscopic Procedures

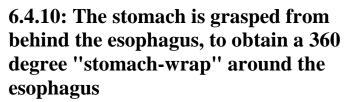

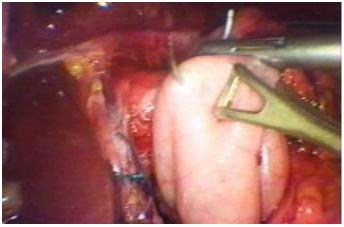

6.4.11: Number "0" Ethibond stitch is placed between both gastric flaps.

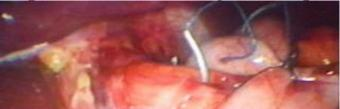

6.4.8: An arterial vessel is being divided between clips to allow better mobilization of the stomach

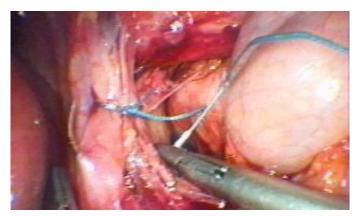

6.4.9: The right and left cruras are sutured with interrupted stitches to reduce the hiatus.

Chapter VI Laparocpic Procedures.doc Chapter VI Laparoscopic Procedures

6.4.14: Number "0" Ethibond stitch is placed between both gastric flaps.

Postoperatively a chest X-ray is obtained in the recovery room to exclude a pneumothorax. Patients are begun on clear liquids on the day of surgery and soft diet the following day. Average length of stay is 2 days. Intraoperative complications may include injury to visceral organs, bleeding, pneumothorax and vagal injury. Postoperative complications include wrap slippage,

6.4.12: The Nissen wrap is anchored to the esophagus to avoid

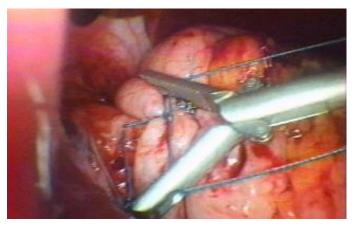

6.4.13: Stitches are tied off in an extra corporeal fashion using the "Knot Tier

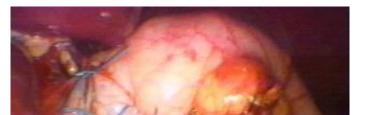

Chapter VI Laparocpic Procedures.doc Chapter VI Laparoscopic Procedures

Types of Operations for morbid obesity;

I. Gastric restrictive procedures *Lap. Vertical banded gastroplasty. *Lap. Adjustable gastric Banding II.Malabsorptive Procedure *Biliopancreatic diversion + duodenal switch, jejuno-ileal Bypass III.mixed procedure *R – Y Gastrojejunostomy

6.5: LAPAROSCOPIC

BARIATRIC SURGERY

Chapter VI Laparocpic Procedures.doc Chapter VI Laparoscopic Procedures

. . : Adjustable Gastric

Banding

- It is the least invasive surgical treatment of morbid obesity.

- Described in 1993 by Catona.
- It is purely restrictive procedure.
- In Europe, it is the bariatric procedure of choice.
- In U.S.A., FDA approval since June 2001.

-Techniques

Adjustable gastric banding involves placing a gastric band around the exterior of the stomach.

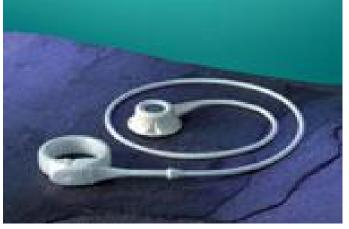

The band is attached to a reservoir that is implanted subcutaneously in the rectus sheath. Injecting the reservoir with saline alters the diameter of the gastric band; therefore, the rate limiting stoma in the stomach can be

. . : Laparoscopic **Vertical Banded Gastroplasty (VBG)**

In this procedure the stomach is segmented along its vertical axis. To create a durable reinforced and ratelimiting stoma at the distal end of the pouch, a plug of stomach is removed and a propylene collar is placed through this hole and then stapled to itself. Because the normal flow of food is preserved, metabolic complications are rare

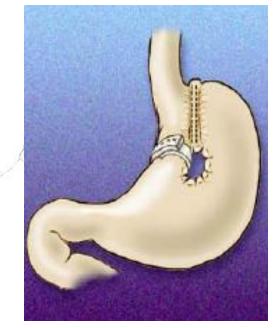

Chapter VI Laparocpic Procedures.doc

Chapter VI Laparoscopic Procedures

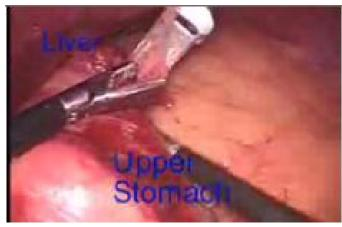

6.5.2.3: Passing of the guide via the window from right to left

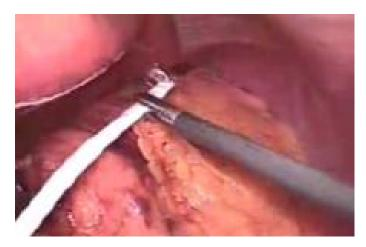

6.5.2.4: Putting the free end of the band on the guide

progressively narrowed to induce greater weight loss, or expanded if complications develop.

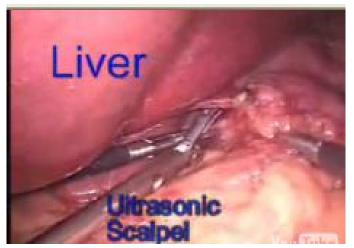

6.5.2.1: Making a window in hepatogastric ligament by harmonic sca

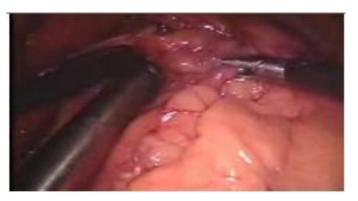

6.5.2.2: Continues

Chapter VI Laparocpic Procedures.doc

Chapter VI Laparoscopic Procedures

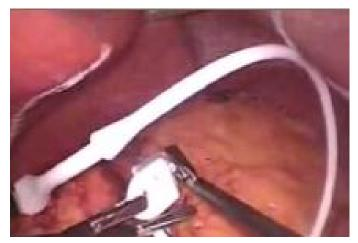

6.5.2.7: Engagement of the two ends of the band anteriorly

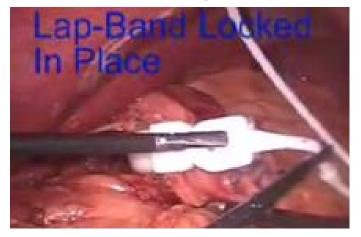

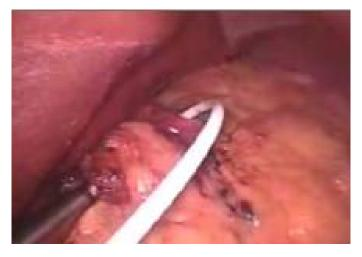

6.5.2.5: Pulling the guide with the band from left to right behind the upper stomach

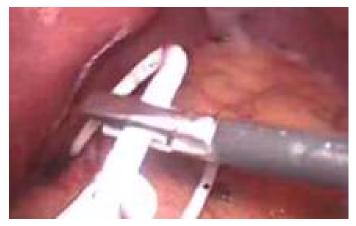

6.5.2.6: Continues

6.5.2.10: Wrapping is in continuous

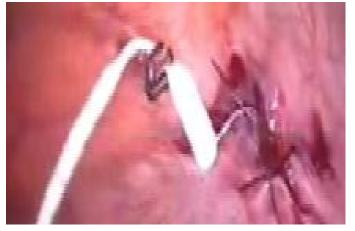

6.5.2.11: Taking the reservoir of the band to sub rectal space

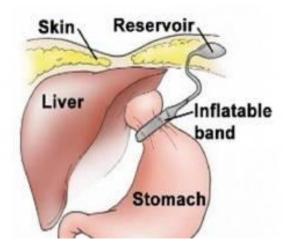

6.5.2.8: Lap band locked in place

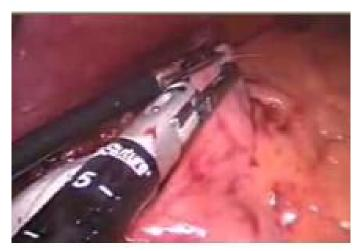

6.4.5.9: Approximation and suturing of the gastric fundus anterior to the band

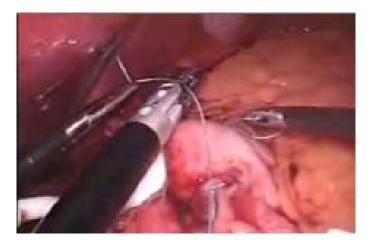



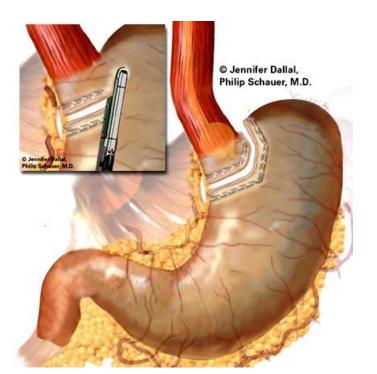

6.5.3.2: The stomach is sized to a small pouch by first identifying the esophago-gastric junction and then passing a Baker tube filled with 15 cc of saline solution. The Endo GIA stapler (US Surgical), 60 mm long with 4.8 mm staples is then fired three times **6.5.2.12:** Taking the reservoir of the band to sub rectal space

296

6.5.3 : Laparoscopic Roux-en-Y Gastric Bypass

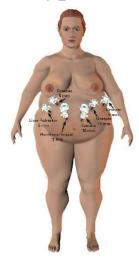

6.5.3.1: The patient is placed on the table and general anesthetics are administered. Trocars are placed as shown in this picture



299

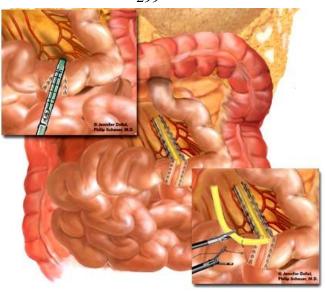

6.5.3.4: The jejunum is divided 15 cm beyond the ligament of Treitz ,by using an Endo GIA II stapler, 45 mm long with 3.5 mm staples. In addition the mesentery is also divided with a Endo GIA II stapler, but this time using the vascular load (45 mm length, 2.0 mm staples). A rubber drain is sutured

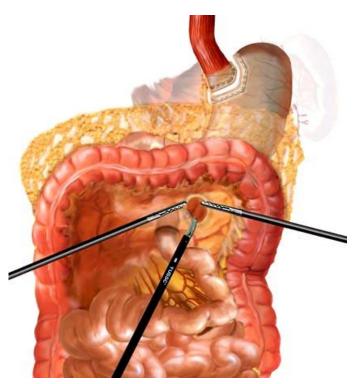

298

6.5.3.3: A retrogastric-retrocolic tunnel is performed in the mesocolon anterior and lateral to the ligament of Treitz. This ''window'' will facilitate the passage Color Atlas of Laparoscopy Chapter VI Laparocpic Procedures.doc Chapter VI Laparoscopic Procedures

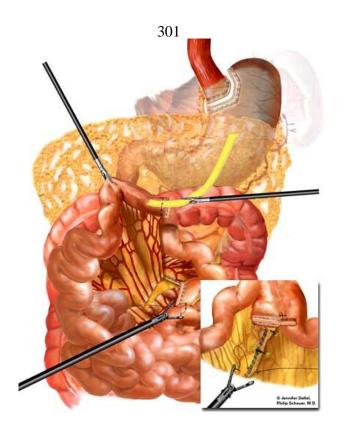

6.5.3.6: An end-to-side anastomosis between the proximal jejunum and the roux limb is created by firing two Endo GIA II staplers. The enterotomy is closed using another load of staples. The mesentery is also closed to prevent bowel entrapment (internal harming)

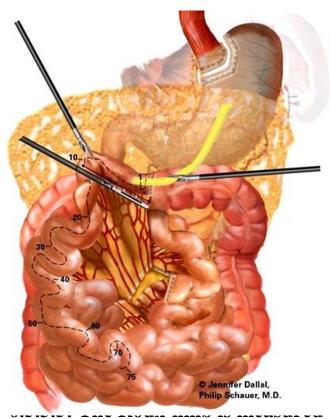

according to the patient BMI (Body Mass Index) and can range from 75 to 200 cm in length. Notice that the laparoscopic grasper is used as a rule

Chapter VI Laparocpic Procedures.doc

Chapter VI Laparoscopic Procedures

6.5.3.8: The Roux-limb is now advanced trough the mesocolic window

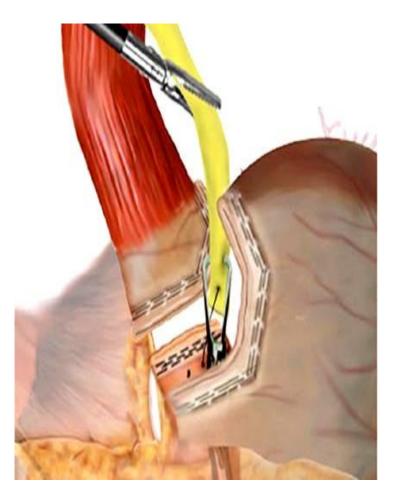

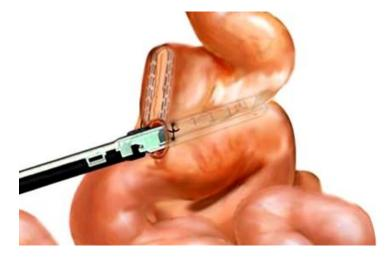

6.5.3.7: Close up view of the enteroenterostomy

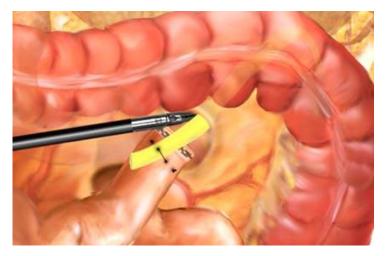

Color Atlas of Laparoscopy Chapter VI Laparocpic Procedures.doc Chapter VI Laparoscopic Procedures

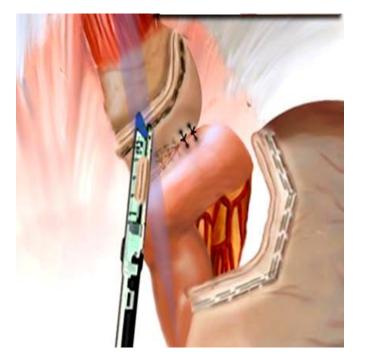

6.5.3.11: The enterotomy is stapled shut with another load of Endo GIA II. The anastomosis is secured by placing an extra row of stitches. The gastrojejunostomy and the enterotomy site are tested for leakage by applying insufflation through a nasogastric tube (or endoscope) and submerging the area in irrigation solution.

6.5.3.9: Using the rubber drain, the Rouxlimb is pulled to a retrogastric position

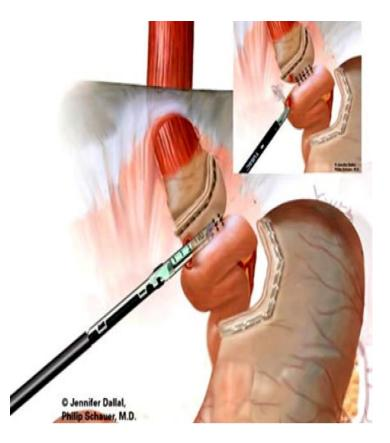

6.5.3.10: Following an enterotomy an anastomosis between the gastric pouch and the Roux-limb is created by firing an Endo GIA II Chapter VI Laparocepic Procedures.doc Chapter VI Laparoscopic Procedures

inbariatric surgery. Surgery of Obesity and Related Diseases 2005;1:67–8.

*. Nelson LG, Murr M. Operative treatment of clinically significant obesity. Board review series. Hospital Physician 2005;8:2–12.

307

*. AGastrogastric fistula: a possible complication of Roux-en-Y gastric bypass. AJ Filho, W Kondo, LS Nassif ,,,,, JSLS, July 1, 2006; 10(3): 326-31.

*. Intussusception after Roux-en-Y gastric bypass MA Edwards, R Grinbaum,,,,Surg Obes Relat Dis, July 1, 2006; 2(4): 483-9

*. Superior mesenteric artery syndrome, D Goitein, DJ Gagne, Obes Surg, August 1, 2004; 14(7): 1008-11.

*. Bypass Leak Complications, J. Stephen Marshall, MD; Anil Srivastava, *Arch Surg.* 2003;138:520-524.

*. Complications of Laparoscopic Roux-en-Y Gastric Bypass Surgery: Clinical and Imaging Findings, Arye Blachar, MD, Michael P. University of Pittsburgh Medical Center, 1 From the Department of Radiology (A.B., M.P.F., K.M.P.) and the Center for Minimally Invasive Surgery 306

KEY REFERENCES

*. Fobi MA, Fleming AW. Vertical banded gastroplasty vs. gastric bypass in the treatment of obesity. *J Natl Med Assoc* 1988;78(11):1091-98

*. TEC Assessment: Laparoscopic Gastric Bypass Surgery for Morbid Obesity, 2005; BlueCross BlueShield Association Technology Evaluation Center 12/12/06)

*. Rutledge R. The mini-gastric bypass: experience with the first 1,274 cases. *Obes Surg* 2001;11(3):276-8

*. Brechner RJ, Farris C, Harrison S, et al. A graded, evidence-based summary of evidence for bariatricsurgery. Surgery of Obesity and Related Diseases2005;1:430–1.

*. Oria HE, Carrasquilla C, Cunningham P, et al.Guidelines for weight calculations and follow-up

Chapter VI Laparocpic Procedures.doc

Chapter VI Laparoscopic Procedures

*. Kolanowski J. Gastroplasty for morbid obesity: The internist's view. *Int J Obesity* 1995;19(suppl 3):S61-S65

*. Melissas J, Christodoulakis M, Spyridakis et al. Disorders associated with clinically severe obesity: significant improvement after surgical weight loss. *South Med J* 1998;91(12):1143-48

*. Hall JC, Watts JMB09'Brien PE, et al. Gastric surgery for morbid obesity. The Adelaide Study. *Ann Surg* 1990;211(4):419-27

*. Sugarman HJ, Starkey JV, Birkenhauer R. A randomized prospective trial of gastric bypass versus vertical banded gastroplasty for morbid obesity and their effects on sweets versus non sweets eaters. *Ann Surg* 1987;205(6):618-24

*. Balsiger BM, Poggio JL, Mai J et al. Ten and more years after vertical banded gastroplasty as primary operation for morbid obesity. *J Gastrointest Surg* 2000;4(6):598-605

*. Arribas del Amos D, Diez M, Gueda M, Diago V. Vertical banded gastroplasty:is it a durable operation for morbid obesity? *Obesity Surg* 2004;14:536-538

*. Griffen WO. Gastric bypass. In: Griffen WO, Printen KJ eds. Surgical management of morbid *.complications are not increased in super-super obese, DS Tichansky, EJ DeMaria, Surg Endosc, July 1, 2005; 19(7): 939-41.

*. Omental wrap: a simple technique for reinforcement, Department of Surgery, Michigan State University, Kalamazoo Center for Medical Studies,

308

*. Enteric hyperoxaluria, nephrolithiasis, and oxalate nephropathy: potentially serious and unappreciated complications of Roux-en-Y gastric BYPASS WK Nelson, SG Houghton, Surg Obes Relat Dis, September 1, 2005; 1(5): 481-5.

*. Successful endoscopic management of gastrojejunal anastomotic strictures after Roux-en-Y gastric bypass, KJ Peifer, AJ Shiels, Gastrointest Endosc, August 1, 2007; 66(2): 248-52.

*. Orogastric tube complications, BS Sanchez, BY Safad ,,,,,,,,iObes Surg, April 1, 2006; 16(4): 443-7.

*.Willbanks OL. Long term results of silicone elastomer ring vertical gastroplasty for the treatment of morbid obesity. *Surgery* 1987;101(5):606-10

*. Brolin RE. Results of obesity surgery. Gastroentrol Clin North Am 1987;16:317-35

Chapter VI Laparocpic Procedures.doc

Chapter VI Laparoscopic Procedures

*. Effects of Obesity Surgery on the Metabolic Syndrome Wei-Jei Lee, MD, PhD; Ming-Te Huang, MD *Arch Surg.* 2004;139:1088-1092.

*. Trocar Site Hernia, Hitoshi Tonouchi, MD, PhD; Yukinari Ohmori, MD, *Arch Surg.* 2004;139:1248-26 --True Fractional

311

Calcium Absorption is Decreased After Roux-En-Y Gastric Bypass Surgery , Claudia S. Rie

. Population-based Study of Trends, Costs, and Complications of Weight Loss Surgeries from 1990 to 2002, Chetna Mehrotra, Mary Serdula

*.Dominick Artuso, MD; Michael Wayne, *Arch Surg.* 2005;140:289-292.

*. Paul E. O'Brien, MD, FRACS; John B. Dixon A Rational Approach to Cholelithiasis in Bariatric Surgery, *Arch Surg.* 2003;138:908-912.

*. Scott A. Shikora, MD, FACS, Julie J. Kim, MD. Nutrition and Gastrointestinal Complications of Bariatric Surgery, *Obesity Consult Center*, *Center for Minimally Invasive Obesity Surgery*, *Tufts–New England Medical Center*, *Boston*, *Massachusetts* *obesity*. New York, NY. Marcel Dekker, Inc, 1987:27-45

*. Pories WJ, Swanson MS, MacDonald Kg et al. Who would have thought it? An operation proves to be the most effective therapy for adult onset diabetes mellitus. *Ann Surg* 1995; 222(3):339-52

310 *. Flickinger EG, Sinar DR, Swanson M. Gastric bypass. *Gastroenterol Clin North Am* 1987; 16(2):283-92

*. Sugarman HJ, Kellum JM, DeMaria EJ. Conversion of proximal to distal gastric bypass for failed gastric bypass for superobesity. *J Gastrointest Surg* 1997;1:517-25

*. Joseph R. Berger, MD *Arch Neurol.* 2004;61:1185-11Obesity currently ranks as the seventh leading cause of death in the United States.89.

*. Robert W. O'Rourke, MD; Jason Andrus Perioperative Morbidity Associated With Bariatric Surgery *Arch Surg.* 2006;141:262-268.

*. Wei Jiang, M.D., Jane P. Gagliardi, M.D, Acute Psychotic Disorder After Gastric Bypass Am J Psychiatry 163:15-19, January 2006

Chapter VI Laparocpic Procedures.doc

Chapter VI Laparoscopic Procedures

* MT Miller and PF Rovito, An approach to venous thromboembolism prophylaxis in laparoscopic Rouxen-Ygastricbypass surgery., Obes Surg, June 1, 2004; 14(6): 731-7.

*. E Chousleb, S Szomstein, D Podkameni, F Soto, E Lomenzo, G Higa, C Kennedy, A Villares, F Arias, P Antozzi, N Zundel, and R Rosenthal Routine abdominal drains after laparoscopicRoux-en-Y gastricbypass: a retrospective review of 593 patients. Obes Surg, October 1, 2004; 14(9): 1203-7.

313

*. Kauer WK, Peters JH, DeMeester TR, Heimbucher J, Irel and AP, Bremner CG. A tailored approach to antireflux surgery . *J Thorac Cardiovasc Surg.* 1995;110:141-147

* .Spechler SJ. Comparison of medical and surgical therapy for complicated gastroesophageal reflux disease in veterans. *N Engl J Med.* 1992;326:786-792

*. Rattner DW, Brooks DC. Patient satisfaction following laparoscopic and open antireflux surgery . *Arch Surg.* 1995;130:289-294

*. DeMeester TR, Bonavina L, Albertucci M. Nissen fundoplication for gastroesophageal reflux disease: evaluation of primary repair in 100 consecutive patients. *Ann Surg.* 1986;204:9-20. *. Suraj A. Reddy1, Caroline Yang1,Diagnosis of Transmesocolic Internal Hernia as a Complication of Retrocolic Gastric Bypass: CT Imaging Criteria,Department of Radiology, Baylor University Medical Center, 3500 Gaston Ave., Dallas, TX 75231

312

*. Endoscopy after Roux-en-Ygastricbypass: a community hospital experience. BJ Marano Jr Obes Surg, March 1, 2005; 15(3): 342-5

* . AK Madan, SJ Kuykendall 4th, CA Ternovits, and DS Tichansky Mallory-Weiss tear after laparoscopic Roux-en-Ygastricbypass. Surg Obes Relat Dis, September 1, 2005; 1(5): 500-2

*. A Mehran, S Szomstein, N Zundel, and R Rosenthal Management of acute bleeding after laparoscopic Roux-en-Ygastricbypass. Obes Surg, December 1, 2003; 13(6): 842-7.

*. F Serafini, W Anderson, P Ghassemi, J Poklepovic, and MM Murr ,The utility of contrast studies and drains in the management of patients after Roux-en-Ygastricbypass., Obes Surg, February 1, 2002; 12(1): 34-8.

Chapter VII aparocepic Procedures.doc Chapter VII aparoscopic Procedures

successful antireflux surgery : comparison of 24-hour pH profiles in patients undergoing floppy fundoplication or Roux-en-Y duodenal diversion. J Gastrointest Surg. 1997;1:494-498

*. Peters JH, Heimbucher J, Kauer WK, Incarbone R, Bremner CG, DeMeester TR, Clinical and physiologic comparison of laparoscopic and open Nissen fundoplication (see "Comments"). J Am Coll Surg. 1995;180:385-393

315

*.omparison of Long-term Outcome of Laparoscopic and Conventional Nissen Fundoplication. Annals of *Surgery* 246(2)

*.Omura, Nobuo (2007) Gastric Ulcer After Laparoscopic Fundoplication for Gastroesophageal Reflux Disease: Significance of the Eradication of Helicobacter pylori. Surgical Laparoscopy Endoscopy & Percutaneous Techniques 17(3)

*.Violette, A. (2007) Quality of life convergence of laparoscopic and open anti-reflux surgery for gastroesophageal reflux disease. Diseases of the *Esophagus* 0(0)

*. Frantzides CT, Carlson MA. Laparoscopic versus conventional fundoplication. J Laparosc Surg. 1995:3:137-143

*. Luostarinen M, Isolauri J, Laitinen J, et al. Fate of Nissen fundoplication after 20 years: a clinical, endoscopical, and functional analysis. Gut. 1993;34:1015-1020.7.

* Richards KF, Fisher KS, Flores JH, Christensen BJ. Laparoscopic Nissen fundoplication: cost, morbidity, and outcome compared with open surgery. Surg Laparosc Endosc. 1996;6:140-143.

314

*. Richards KF, Fisher KS, Flores JH, Christensen BJ. Laparoscopic Nissen fundoplication: cost, morbidity, and outcome compared with open surgery. Surg Laparosc Endosc. 1996;6:140-143.

*. Hunter JG, Trus TL, Branum GD, Waring JP, Wood WC. A physiologic approach to laparoscopic fundoplication for gastroesophageal reflux disease. Ann Surg. 1996;223:673-687

*.DeMeester TR, Johnson LF, Joseph GJ, Toscano MS, Hall AW, Skinner DB. Patterns of gastroesophageal reflux in health and disease. Ann Surg. 1976;184:459-470

*. Salminen JT, Salo JA, Tuominen J, Rämö OJ, Färkkilä M, Mattila S. pH-metric analysis after

Chapter VII aparocepic Procedures.doc Chapter VII aparoscopic Procedures

paraoesophageal hernia. Surg Endosc 1998;12:1259-63.

*.Booth MI Jones L. Results of laparoscopic Nissen fundoplication at 2-8 years after surgery. Bri J of Surg 2002;89:476-81.

*. Monabe N. Hazurro K. The increasing incidence of reflux oesophagitis during the past 20 years in Japan. Gastroenterology 1999;166:A244.

*. Walsh JB, et al. Patient outcomes and dysphagia after laparoscopic anti-reflux surgery performed without use of intra-op esophageal dilators. Am Surg 2003;69(3):219

* Lawrence K, McWhinnie D, Goodwin A, Doll H, Gordon A, Gray A, et al. Randomised controlled trial

317

of laparoscopic versus open repair of inguinal hernia: early results. BMJ 1995;311:981-5. (14 October.) [Abstract/Free Full Text]

* Stoker DL, Spiegelhalter DJ, Singh R, Wellwood J. Laparoscopic versus open inguinal hernia repair: randomised prospective trial. Lancet 1994;343:1243-5.

* Ara Darzi, professor of surgery and head of department, Recent advances in minimal access surgery Sean Mackay, BMJ 2002;324:31-34 *.Omura, N. (2007) Prediction of recurrence after laparoscopic fundoplication for erosive reflux esophagitis based on anatomy-function-pathology (AFP) classification. Surgical Endoscopy 21(3)

*.Nissen R: Eine ainfache operation zur beeinflussung der refluxoesophagitis. Schweiz Med Wochenschr. 1956;86-:590-2.

*.Dallemagne B, Weerts JM, Jehaes C, et al. Laparoscopic Nissen fundoplication: Preliminary report. Surg Laparosc Endosc 1991;1(3):138-43.

*.Cuschieri A, Hunter J, Wolfe B, et al. Multicentre prospective evaluation of laparoscopic antireflux

surgery: Preliminary report Surg Endosc 1993;7:505-10.

*.Coller D, Cadiere GB. Conversions and complications of laparoscopic treatment of gastroesophageal reflux disease. Am J Surg 1995;169:622-6.

*.Dallamagne B, WeertsJM, Jeahaes C, et al. Results of laparoscopic Nissen fundoplication. Hepatogastroenterology 1998;45:1338-43.

*.Edye M, Salky B, Posner A, et al. Sac excision is essential to adequate laparoscopic repair of

Chapter VI Laparocpic Procedures.doc

Chapter VI | aparoscopic Procedures

*. Ruta DA, Abdalla MI, Garratt AM, Coutts A, Russell IT. SF-36 health survey questionnaire. I. Reliability in two patient based studies. *Qual Health Care* 1994; 3: 180-185.

*. Garratt AM, Ruta DA, Abdalla MI, Russell IT. SF-36 health survey questionnaire. II. Responsiveness to changes in health status in four common clinical conditions. *Qual Health Care* 1994; 3: 186-192*, Cox DR. Regression models and life-tables. *J Roy Stat Soc B* 1972; 34: 187-202.

*. McCullagh P. Regression models for ordinal data. *J Roy Stat Soc B* 1980; 43: 109-142.

*. Fenn P, McGuire A, Backhouse M, Jones D. Modelling programme 319costs in economic evaluation. *J Health Economics* 1996; 15: 115-125[Medline].

*.Kaplan E, Meier P. Non-parametric estimation from incomplete observations. *J Am Stat Assoc* 1958; 53: 457-481.

*. SAS. SAS/STAT user's guide. Version 6. Cary, North Carolina: SAS Institute , 1989.

*. Maddern GJ, Rudkin G, Bessell JR, Devitt P, Ponte L. A comparison of laparoscopic and open hernia repair as a day surgical procedure. *Surg Endosc* 1994; 8: 1404-1408[Medline]. Maloney GE, Gill WG, Barclay RC. Operations technique of nylon darn. Lancet —for hernia 1948; ii: 45-48.

*. Corbitt JB. Transabdominal preperitoneal herniorrhaphy. *Surg Laparosc Endosc* 1993; 3: 328-332[Medline].

*. Stoker DL, Spiegelhalter DJ, Wellwood JM. Laparoscopic versus open inguinal hernia repair: randomised prospective trial. *Lancet* 1994; 343: 1243-1245

*. Lichtenstein IL, Shulman AG, Amid PK, Monttlor MM. The tension-free hernioplasty. *Am J Surg* 1989; 157: 188-193[Medline].

318

*. Jenkinson C, Coulter A, Wright L. Short form 36 (SF-36) health survey questionnaire: normative data for adults of working age. *BMJ* 1993; 306: 1437-1440[Medline].

*. Garratt AM, Ruta DA, Abdalla MI, Buckingham JK, Russell IT. The SF-36 health survey questionnaire: an outcome measure suitable for routine use within the NHS? *BMJ* 1993; 306: 1440-1444[Medline].

*. Jenkinson C, Wright L, Coulter A. Criterion validity and reliability of the SF-36 in a population sample. *Qual Life Res* 1994; 3: 7-12

Chapter VI Laparocpic Procedures.doc

Chapter VI Laparoscopic Procedures

*. Nakajima T, Harashima S, Hirata M, Kajitani T. Prognostic

and therapeutic values of peritoneal cytology in gastric cancer. *Acta Cytol.* 1978; **22**: 225–9.

*. Tseng LNL, Berends FJ, Wittich Ph *et al.* Port-site metastasis: impact of local tissue trauma and gas leakage. *Surg. Endosc.* 1998; **12**: 1377–80.

*. Reymond MA, Wittekind Ch, Jung A, Hohenberger W, Kirchner Th, Kockerling F. The incidence of portsite metastasis might be reduced. *Surg. Endosc.* 1997; **11**: 902–6.

*. Kunieda K, Saji S, Tsuji K, Kashizuka T, Asano M, Sugiyama Y. Evaluation of intraoperative peritoneal lavage cytologyjim patients with gastric cancer: with special reference to relationship to area and gross findings of serosal invasion. *Nippon Rinsho* 1993; **54**: 1167–72.

*. Tseng LNL, Berends FJ, Wittich Ph *et al.* Port-site metastasis: impact of local tissue trauma and gas leakage. *Surg. Endosc.* 1998; **12**: 1377–80.

*. Reymond MA, Wittekind Ch, Jung A, Hohenberger W,Kirchner Th, Kockerling F. The incidence of portsite metastasis might be reduced. *Surg. Endosc.* 1997; **11**: 902–6. *. Terry R. Risks of needle biopsy of the liver. *Br Med J* 1952; 1:1102-1105

*. Thaler H. Uber vorteil und risiko der leberbiopsiemethode nach Menghini. *Wien Kin Woschenschr*1964.;76:533-538

*. Kapiteijn E, Kranenbarg EK, Steup WH *et al.* Total mesorectal excision (TME) with or without preoperative LAPAROSCOPIC SURGERY FOR COLORECTAL CANCERS 197 radiotherapy in the treatment of primary rectal cancer: prospective randomized trial with standard operative and histopathological technique: Dutch Colorectal Cancer Group. *Eur. J. Surg.* 1999; **165**: 410–20.

*. Alexander RJT, Jaques BC, Mitchell KG. Laparoscopically assisted colectomy and wound recurrence. *Lancet* 1993; **321**:249.

*. Paik PS, Beart RW. Laparoscopic colectomy. *Surg. Clin. North Am.* 1997; **77**: 1–13.

*. Allardyce RA, Morreau P, Bagshaw PF. Operative factors affecting tumor cell distribution following laparoscopic colectomy in a porcine model. *Dis. Colon Rectum* 1997; **40**: 939–45.

*. Hase K, Ueno H, Kuranaga N, Utsunomiya K, Kanabe S, Mochizuki H. Intraperitoneal exfoliated cancer cells in patients with colorectal cancer. *Dis. Colon Rectum* 1998; **41**: 9, 1134–40.

Chapter VI Laparocepic Procedures.doc Chapter VI Laparoscopic Procedures

for colorectal carcinoma. *Ann. Surg.* 2000; **232**: 181–6.

*. Hazebroek EJ. COLOR A randomized clinical trial comparing laparoscopic and open resection for colon cancer. *Surg. Endosc.* 2002; **16**: 949–53.

*. Franklin ME, Rosenthal D, Norem RF. Prospective evaluation of laparoscopic colon resection versus open colon resection for adenocarcinoma. *Surg. Endosc.* 1995; **9**: 811–16.

*. Franklin ME, Kazantsev GB, Abrego D, Diaz EJA, Balli J, Glass JL. Laparoscopic surgery for stage III colon cancer. *Surg. Endosc.* 2000; **14**: 612–16.

*. Lacy AM, Garcia-Valdecasas JC, Delgado S *et al.* Laparoscopic- assisted colectomy versus open colectomy for treatment <u>32</u> non-metastatic colon cancer: a randomized trial. *Lancet* 2002; **359**: 2224–9.

*. Bressler M, Whelan RL, Holversan A, Treat MR, Nwygrod R. Is immune function better preserved after laparoscopic vs open colon resections? *Surg. Endosc.* 1994; **8**: 881–3.

*. Kuntz C, Wunsch F, Windeler J, Glaser F, Herfarth C. Prospective randomized study of stress and immune response after laparoscopy vs conventional colonic resections. *Surg. Endosc.* 1998; **7**: 963–7.

*. Reymond MA, Schneider C, Sigrid K, Hobenberger W, Kockerling F. The pathogenesis of port-site recurrences. *J. Gastrointest. Surg.* 1998; **2**: 406–14.

*. Stocchi L, Nelson H. Wound recurrences following laparoscopic- assisted colectomy for cancer. *Arch. Surg.* 2000; **135**: 948–57.

*. Wexner SD, Cohen SM. Port site metastases after laparoscopic colorectal cancer for cure of malignancy. *Br. J. Surg.* 1995; **82**: 295–8.

*. Silecchia G, Perrotta N, Giraudo G *et al.* Abdominal wall recurrence after colorectal resection for cancer: results of the Italian registry of laparoscopic colorectal surgery. *Dis. Colon Rectum* 2002; **45**: 1172–7.

*. Wexner SD. Trocar Sites Recurrences: Myth of Real Concern? Postgraduate Course. Laparoscopy in the Management of Malignancy. Annual meeting of the Society of American Gastrointestinal Endoscopic Surgeons (SAGES), Atlanta, GA, USA, 2000.

*. Hida J, Yasutomi M, Shindoh K. Second-look operation for recurrent colorectal cancer based on carcinoembryonic antigen and imaging technique. *Dis. Colon Rectum* 1996; **39**: 74–9.

*. Hartley JE, Mehigan BJ, MacDonald AW, Lee PWR, Monson JRT. Patterns of recurrence and survival after laparoscopic and conventional resection

Chapter VI Laparocpic Procedures.doc

Chapter VI Laparoscopic Procedures

*. Lacy AM, Garcia-Valdecasas JC, Pinque JM *et al.* Shortterm outcome analysis of a randomized study comparinglaparoscopic vs open colectomy for colon cancer. *Surg.Endosc.* 1995; **9**: 1101–5.

*. Feliciotto F, Guerrieri M, Paganini AM *et al.* Longterm results of laparoscopic vs open resections for rectal cancer 124 unselected patients. *Surg. Endosc.* 2003; **17**: 1530–5.

*. Lumley J, Stitz R, Stevenson A, Fielding G, Luck A. Laparoscopic colorectal surgery for cancer: intermediate to long-term outcomes. *Dis. Colon Rectum* 2002; **45**: 867–72.

*. Santoro E, Carlini M, Carboni F, Feroce A. Colorectal carcinoma: laparoscopic versus traditional

open surgery. A clinical trial. *Hepatogastroenterology* 1999; **46**: 900. 325

*. Kockerling F, Schneider C, Reymond MA *et al.* Early results of a prospective multicenter study on 500 consecutive cases of laparoscopic colorectal surgery. *Surg. Endosc.* 1998; **12**: 37–41.

*. Berggren U, Gordh T, Grama D, Haglund U, Rastad J, Arvidsson D. Laparoscopic versus open cholecystectomy: hospitalization, sick leave, analgesia and trauma responses. Br J Surg 1994;81:1362–5. *. Lezoche E, Feliciotto F, Paganini AM *et al.* Laparoscopic vsopen hemicolectomy for colon cancer. *Surg. Endosc.* 2002; **16**: 596–602.

*. Scheidbach H, Schneider C, Kockerling F *et al.* Oncological quality and preliminary long-term results in laparoscopic colorectal surgery. *Surg. Endosc.* 2003; **17**: 903–10.

*. Fielding GA, Lumley J, Nathanson L, Hewitt P, Rhodes M, Stitz R. Laparoscopic colectomy. *Surg. Endosc.* 1997; **11**: 745–9.

*. Anthuber M, Fuerst A, Elser F, Berger R, Jauch K-W. Outcome of laparoscopic surgery for rectal cancers in 101 patients. *DCR* 2003; **46**: 1047–53.

*. Khalili TM, Fleshner PR, Hiatt JR *et al.* Colorectal cancer Comparison of laparoscopic with open approaches. *Dis. Colon Rectum* 1998; **41**: 832–8.

*. Baker R, White EE, Titu L, Duthie GS, Lee WR, Monson JRT. Does laparoscopic abdominoperineal resection of the rectum compromise long-term survival? *Dis. Colon Rectum* 2002; **45**: 1481–5.

*. Yamamoto S, Watanabe M, Hasegawa H, Kitajima M. Prospective evaluation of laparoscopic surgery for rectosigmoidal and rectal carcinoma. *Dis. Colon Rectum* 2002; **45**: 1648–54.

Chapter VI Laparocpic Procedures.doc

Chapter VI Laparoscopic Procedures

* Lam D, Miranda R, Hom SJ. Laparoscopic cholecystectomy as an outpatient procedure. J Am Coll Surg 1997;185:152–5.

* Prasad A, Foley RJ. Day case laparoscopic cholecystectomy: a safe and cost effective procedure. Eur J Surg 1996;162:43–6.

*. Mraovic B. Intraperitoneal bupivacaine for analgesia after laparoscopic cholecystectomy. Acta Anaesthesiol Scand 1997;41:193–6.

*. Voyles CR, Berch BR. Selection criteria for laparoscopic cholecystectomy in an ambulatory care setting. Surg Endosc 1997;11:1145–6.

*. Lau H, Brooks D. Predictive factors for unanticipated admission 32after ambulatory laparoscopic cholecystectomy. Arch Surg 2001;136:1150–3.

*.Robinson T, Biffl W, Moore E, Heimbach J, Calkins C, Burch J. Predicting failure of outpatient laparoscopic cholecystectomy. Am J Surg 2002;184:515–9.

*. Keulemans Y, Eshuis J, de Haes H, de Wit LT, Gouma DJ. Laparoscopic cholecystectomy: day-care versus clinical observation. Ann Surg 1998;228:734– 40. *. Trondsen E, Reiertsen O, Andersen OK, Kjaersgaard P. Laparoscopic and open cholecystectomy. A prospective, randomized study. Eur J Surg 1993;159:217–21.

*. Serralta A, Bueno J, Sanhauja A, Garcia R, Arnal C, Guillemot M, et al. Learning curve in ambulatory laparoscopic cholecystectomy. Surg Laparosc Endosc Percutan Techn 2002;12:320–4.

*. Planells M, Sanchez A, Sanahuja A, Bueno J, Serralta A, Garcia R. Total quality management in laparoscopic cholecystectomy. Perceived and clinical quality in ambulatory laparoscopic cholecystectomy. Rev Esp Enferm Dig 2002;94:319– 25.

*. Arregui ME, Davis CJ, Agkush A, Nagan RF. In selected patients laparoscopic cholecystectomy is safe and significantly reduces hospitalization charges. Surg Laparosc Endosc 1991;1:240–5.

*. Voitk AJ. Routine outpatient laparoscopic cholecystectomy. Can J Surg 1995;84:262–5.

* Serralta A, Garcia R, Martinez P, Hoyas L, Planells M. Four years experience in outpatient laparoscopic cholecystectomy. Rev Esp Enferm Dig 2001;93:207–10.

Chapter VI Laparocpic Procedures.doc Chapter VI Laparoscopic Procedures

*. Simpson JP, Savarise MT, Moore J. Outpatient laparoscopic cholecystectomy: what predicts the need for admission? Am Surg 1999;65:525-8.

*. Saunders CJ, Leary BF, Wolfe BM. Is outpatient laparoscopic cholecystectomy wise? Surg Endosc 1995;9:1263-8.

*. Fiorillo MA, Davidson PG, Fiorillo M, D'Anna JA, Sithian N, Silich RJ. 149 ambulatory laparoscopic cholecystectomies. Surg Endosc 1996;10:52-6.

*. Richardson WS, Fuhrman GS, Burch E, Bolton JS, Bowen JC. Outpatient laparoscopic cholecystectomy. Outcomes of 847 planned procedures. Surg Endosc 2001;15:193-5.

*. Escourrou J, Cordova JA, Lazorthes F, Frexinos J, Ribet A. Early and late *complications* after endoscopic sphincterotomy for biliary lithiasis, with and without the gallbladder 'in situ'. Gut 1984; 25:598-602.

*. Tanaka M, Ikeda S, Yoshimoto H, Matsumoto S. The long-term fate of the gallbladder after endoscopic sphincterotomy. Am J Surg 1987;154:505-509.

*. Davidson BR, Neoptolemos JP, Carr-Locke DL. Endoscopic sphincterotomy for common bile duct calculi in patients with gallbladder in situ considered unfit for surgery. Gut 1988;29: 114-120.

*. Jansen S, Jorgensen J, Caplehorn J, Hunt D. Preoperative ultrasound to predict conversion in laparoscopic cholecystectomy. Surg Laparosc Endosc 1997;7:121–3.

*. Alponat A, Kum CK, Koh BC, Rajnakova A, Goh PM. Predictive factors for conversion of laparoscopic cholecystectomy. World J Surg 1997;21:629-33.

*. Sikora SS, Kumar A, Saxena R, Kapoor VK, Kaushik SP. Laparoscopic cholecystectomy, can conversion be predicted? World J Surgdkjdot 1995;19:858-60.

*. Planells M, Garc´ýa R, AAaya P, Lopez C, Ballester C, Serralta A, et al. Factors predicting technically difficult laparoscopic cholecystectomy. Cir Esp 1999;65:48–53.

* Fatas JA, Blanco FJ, Ara JR, Dobon MA. Criterios para la realizaci´on de colecistectom´ýa laparosc´opica dentro de un programa de cirug´ýa mayor ambulatoria. Cirug ya Mayor Ambulatoria 2000;5:25-8.

*. Reddick E, Olsen DO. Outpatient laparoscopic laser cholecystectomy. Am J Surg 1990;160:485-7.

Chapter VI Laparocpic Procedures.doc

Chapter VI Laparoscopic Procedures

of endoscopic sphincterotomy with gallbladder left in situ versus open surgery for common bile duct calculi in high-risk patients. Lancet 1996;347:926–929.

*. Cuschieri A, Lezoche E, Morino M, Croce E, Lacey A, Toouli J, Faggioni A, Ribeiro VM, Jakimowicz J, Visa J, Hanna GB. EAES multicenter prospective randomised trial comparing two-stage versus single-stage management of patients with gallstone disease and ductal calculi. Surg Endosc 1999;13:952–957.

*. Boerma D, Rauws EA, Keulemans Y, Janssen I, Bolweck CJ, Timmer R, Boerma EJ, Obertop H, Huibregtse K, Gouma DJ. Wait-and-see policy or laparoscopic cholecystectomy after endoscopic sphincterotomy for bile duct stones: a randomised trial. Lancet 2002;360:761–765.

*. Lau JYW, Leow C-K, Fung TMK, Suen B-Y, Yu L-M, Lai PBS, Lam Y-13/2Ng EKW, Lau WY, Chung SSC, Sung JJY, Cholecystectomy or gallbladder in situ after endoscopic sphincterotomy and bile duct stone removal in Chinese patients. Gastroenterology 2006;130: 96–103.

*. Misra M, Schiff J, Rendon G, Rothschild J, Schwaitzberg S. Laparoscopic cholecystectomy after the learning curve: what should we expect? Surg Endosc 2005;19:1266–1271. *. Siegel JH, Safrany L, Ben-Zvi JS, Pullano WE, Cooperman A, Stenzel M, Ramsey WH. Duodenoscopic sphincterotomy in patients with gallbladders in situ: reports of a series of 1272 patients. Am J Gastroenterol 1988;83:1255– 1258.

*. Hill J, Martin F, Tweeddle DEF. Risk of leaving the gallbladder in situ after endoscopic sphincterotomy for bile duct stones. Br J Surg 1991;78:554–557.

*. Neoptolemos JP, Carr-Locke DL, Fossard DP. Prospective randomized study of preoperative endoscopic sphincterotomy versus surgery alone for common bile duct stones. Br Med J 1987;294: 470– 474.

*. Stiegmann GV, Goff JS, Mansour A, Pearlman N, Reveille RM. Prechole Attectomy endoscopic cholangiography and stone removal is not superior to cholecystectomy, cholangiography, and common duct exploration. Am J Surg 1992;163:227–230.

*. Hammarstrom LE, Holmin T, Stridbeck H, Ihse I. Long-term follow- up of a prospective randomised study of endoscopic versus surgical treatment of bile duct calculi in patients with gallbladder in situ. Br J Surg 1995;82:1516–1521.

*. Targarona EM, Ayuso RM, Bordas JM, Ros E, Pros I, Martinez J, Teres J, Trias M. Randomised trial

Chapter VI Laparocpic Procedures.doc

Chapter VI Laparoscopic Procedures

laparoscopic cholecystectomy. Am J Surg 1991;161:385-7.

*.Schirmer BD, Edge SB, Dix J, Hyser MJ, Hanks JB, Jones RS. Laparoscopic cholecystectomy. Treatment of choice for symptomatic cholelithiasis. Ann Surg 1991;213:665-77.

*.Scheitroma M, Carlei F, Ciuca B, Risetti A, Iannucci D, Leardi S, et al. Video laparoscopic cholecystectomy in acute cholecystitis: when, how and why? Minerva Chir 1997;52:515-22.

*.Eldar S, Sabo E, Nash E, Abrahamson J, Matter I. Laparoscopic cholecystectomy for acute cholecystitis: prospective trial. World J Surg 1997;21:540-5.

*.Assaf Y, Matter I, Sabo E, Mogilder JG, Nash E, Abrahson J, et al. Laparoscopic cholecystectomy for

acute cholecystitis and the consequence of gallbladder perforation, bile spillage3293d "loss" of stones. Eur J Surg 1998;164:425-31.

*.Eldar S, Sabo E, Nash E, Abrahamson J, Matter I. Laparoscopic versus open cholecystectomy in acute cholecystitis. Surg Laparosc Endosc 1997;7:407-14.

*.Eldar S, Sabo E, Nash E, Abrahamson J, Matter I. Laparoscopic cholecystectomy for the various types *. Lau H, Brooks DC. Contemporary outcomes of ambulatory laparoscopic cholecystectomy in a major teaching hospital. World J Surg 2002;26:1117–1121.

*.Dubois F, Icard P, Berthelot G, Levard H. Coelioscopic

cholecystectomy: preliminary report of 36 cases. Ann Surg 1990;211:60-2.

*.Reddick EJ, Olsen DO. Laparoscopic laser cholecystectomy: a comparison with minilap cholecystectomy. Surg Endosc 1989;131-3.

*.Hannan EL, Imperato PJ, Nemer RP, Starr H. Laparoscopic and open cholecystectomy in New York State. Mortality, complications and choice of procedure. Surgery 1999;125:223-31.

*.Vecchio R, MacFayden BV Jr, Latteri S. Laparoscopic cholecystector an analysis on 114,005 cases of United States series. Int Surg 1998;83:215-9.

*.Begos DG, Modlin IM. Laparoscopic cholecystectomy: from gimmick to gold standard. J Clin Gastroenterol 1994;19:325-30.

*.Cuschieri A, Dubois F, Mouiel J, Mouret P, Becker H, Buess G, et al. The European experience with

Color Atlas of Laparoscopy

Chapter VI Laparocpic Procedures.doc

Chapter VI Laparoscopic Procedures

*.Fontes PR, Nectoux M, Eilers RJ, Chem EM, Edison Riedner C. Is acute cholecystitis a contraindication for laparoscopic chole-cystectomy? Int Surg 1998;83;28-30.

*. Carbajo Caballero MA, Martin del Olmo JC, Blanco Alvarez JI, Cuesta de la Llave C, Atienza Sanchez R, Inglada Galiana L, et al. Surgical treatment of acute cholecystitis in the laparoscopic age: a comparative study. Laparoscopy against laparotomy. Rev Esp Enferm Dig 1998;90:788-93.

*. El Madani A, Badawy A, Henry C, Nicolet J, Vons C, Smadja C, et al. Laparoscopic cholecystectomy in acute cholecystitis. Chirurgie 1999;124:171-5.

*. Chachin F, Elias N, Paramesh A, Saba A, Godziachvili V, Silva YJ. The efficacy of laparoscopy in acute cholecystitis. JSLS 199;3:121-5.

*. Koperna T, Kisser M, Schulz F. Laparoscopic versus open treatment of patients with acute cholecystitis. Hepatogastroenterology 1999;46: 753-7.

*. Colonval P, Navez B, Cambier E, Richir C, de Pierport B, Scohy JJ, et al 315 laparoscopic cholecystectomy effective and reliable in acute cholecystitis? Result of a prospective study of 221 pathologically documented cases. Ann Chir 1997;51:689-96.

*. Kum CK, Eypasch E, Lefering R, Paul A, Neugebauer E, Troidl H. Laparoscopic of gallbladder inflammation: a prospective trial. Surg Laparosc Endosc 1998;8:200-7.

*.Garver SM, Korman J, Cosgrove JM, Cohen JR. Early laparoscopic cholecystectomy for acute cholecystitis. Surg Endosc 1997;11:347-50.

*.Jacobs M, Verdeja JC, Goldstein HS. Laparoscopic cholecystectomy in acute cholecystitis. J Laparoendosc Surg 1191;1:175-7.

*.Cox MR, Wilson TG, Luck AJ, Jeans PL, Padbury RTA, Tooli J. Laparoscopic cholecystitis for acute inflammation of the gallbladder. Ann Surg 1993;218:630-4.

*.Rattner DW, Ferguson C, Warshaw AL. Factors associated with successful laparoscopic cholecystectomy for acute cholecystitis. Ann Surg 1993;217:233-6.

*.Kum CK, Goh PMY, Isaac JR, Tekant Y, Ngoi SS. Laparoscopic cholecystector 44 for acute cholecystitis. Br J Surg 1994;81:1651-4.

*.Lujan JA, Parrilla P, Robles R, Torralba JA, Garcia Ayllon J, Liron R, et al. Laparoscopic cholecystectomy in the treatment of acute cholecystitis. J Am Coll Surg 1995;181:75-7.

Chapter VII aparocepic Procedures.doc Chapter VII aparoscopic Procedures

*. McDonald MP, Munson JL, Sanders L, Tsao J, Buyske J. Consequence of lost gallstone. Surg Endosc 1997;11:774-7.

*. Schafer M, Suter C, Klaiber CH, Wehrli H, Frei E, Krahenbuhl L. Spilled gallstone after laparoscopic cholecystectomies: a relevant problem? A retrospective analysis of 10,174 laparoscopic cholecystectomies. Surg Endosc 1998;12:305-9.

*. Zamir G, Lyass S, Pertsemlidis D, Katz B. The fate of the dropped gallstones during laparoscopic cholecystectomy. Surg Endosc 1999; 13:68-70.

*. Chin PT, Boland S, Percy JP. "Gallstone hip" and other sequelae of retained gallstone. HPB Surg 1997;10:165-8.

*. Ong EGP, Watkins RM. Delayed presentation of spilled gallstone. Laparoendosc Adv Surg Tech 1999:9:445-7.

*. Memon MA, Deeik R 1/2,7 Maffi TR, Fitzgibbons RJ Jr. The outcome of unretrieved gallstones in the peritoneal cavity during laparoscopic cholecystectomy. Surg Endosc 1999;13:848-57.

*. Petit F, Vons C, Tahrat M, Coulomb-L'Hermine A, Capron F, Franco D. Jaundice following laparoscopic

cholecystectomy for acute cholecystitis: is it really safe? World J Surg 1996;20:43-9.

*. Wilson RG, MacIntyre IM, Nixon SJ, Saunders JH, Varma JS, King PM. Laparoscopic cholecystectomy as a safe and effective treatment for severe acute cholecystitis. BMJ 1992;305:394-6.

*. Shapiro AJ, Costello C, Harkabus M, North JH Jr . Predicting conversion of laparoscopic cholecystectomy for acute cholecystitis. JSLS 1999;3:127-30.

*. Bender JS, Zenilman ME. Immediate laparoscopic cholecystectomy as definitive therapy for acute cholecystitis. Surg Endosc 1995;9: 1081-4.

*. Zisman A, Gold-Deutch R, Zisman E, Negri M, Halpern Z, Lin G, et al. Is male gender a risk factor for conversion of laparoscopic into open cholecystectomy? Surg Endosc 1996;10:892-4.

*. Collet D. Laparoscopic & Stolecystectomy in 1994. Result of a prospective survey conducted by SFCERO on 4,626 cases. Surg Endosc 1997;11:56-63.

*. Dexter SPL, Martin IG, Marton J, McMahon MJ. Long operation and the risk of complications from laparoscopic cholecystectomy. Br J Surg 1997;84:464-6.

Chapter VI Laparocpic Procedures.doc

Chapter VI Laparoscopic Procedures

cholecystectomy in Switzerland: a prospective 3-year study of 10,174 patients. Swiss Association of Laparoscopic and Thoracoscopic Surgery. Surg Endosc 1998;12: 1303-10.

*. Gal I, Szivos J, Jaberansari MT, Szabo Z. Laparoscopic cholecystectomy. Risk of missed pathology of other organs. Surg Endosc 1998;12:8257.

*. Junger W, Junger WG, Hutter J, Miller K, Mortiz E. Delayed diagnosis of malignant tumor missed at laparoscopic cholecystectomy. Surg Endosc 1997;11:1010-1.

*. Schmauss AK, Ehrhardt U. Cholelithiasischolecystectomy and colonic cancer. Zentralbl Chir 1983;108:449-56.

*. Deziel DJ, Millikah KW, Economou SG, Doolas A, Ko ST, Airan MC. Complications of laparoscopic cholecystectomy: a national survey of 4,293 hospitals and an analysis of 77,604 cases. Am J Surg 1993;165:9-14.

*. The Southern Surgeons Glub. A prospective analysis of 1518 laparoscopic cholecystectomies. N Engl J Med 1991;324:1073-8.

cholecystectomy: an unusual complication of spilled stones. Surg Endosc 1998;12:450-1.

*. Chitre VV, Studley GN. Audit of methods of laparoscopic cholecystectomy. Br J Surg 1999;86:185-8.

*. MacFayden BV Jr, Vennichio R, Ricardo AE, Mathis CR. Bile duct injury after laparoscopic cholecystectomy. The United States experience. Surg Endosc 1998;12:315-21.

*. Targarona EM, Marco C, Balaque C, Rodriguez J, Cugat E, Hoyuela C, et al. How, when, and why bile duct injury occurs. A comparison between open and laparoscopic cholecystectomy. Surg Endosc 1998; 12:322-6.

*. Russel JC, Walsh SJ, Mattie AS, Lynch JT. Bile duct injuries, 1989- 1993: a statewide experience. Connecticut Laparoscopic Cholecystectomy Registry. Arch Surg 1996;131:382-8.

*. McMahon AJ, Fullarton₃G₈Baxter JN, O'Dwyer PJ. Bile duct injury and bile leakage in laparoscopic cholecystectomy. Br J Surg 1995; 82:307-13.

*. Z'graggen K, Wehrli H, Metzger A, Buehler M, Frei E, Klaiber C. Complications of laparoscopic Chapter VI Laparocpic Procedures.doc

Chapter VI Laparoscopic Procedures

*.Thistle JL, Cleary PA, Lachin JM, Tyor MP, Hersh T. The natural history of cholelithiasis: the national cooperative gallstone study.*Ann. Intern. Med.* 1984;**101**: 171–5.

*.McSherry CK, Ferstenberg H, Calhoun WF, Lahman E, Virshup M. The natural history of diagnosed gallstone disease in symptomatic and asymptomatic patients. *Ann. Surg.* 1985;**202**: 59–63.

*.Diehl AK. Epidemiology and natural history of gallstone disease.*Gastroenterol. Clin. North Am*.1991;**20**: 1–19.

*.Friedman GD. Natural history of asymptomatic and symptomatic gallstones.*Am. J. Surg.*1993;**165**: 399–4

*.Zubler J, Markowski G, Yale S, Graham R, Rosenthal TC.Natural history of asymptomatic gallstones in family practice office practices.*Arch. Fam. Med.*1998;7: 230–3.

*. Peters JH, Gibbons The Southern Surgeons Club. A prospective analysis of 1518 laparoscopic cholecystectomy.*N. Eng. J. Med.*1991;**324**: 1073–8.

*. GD, Innes JT*et al* Complications of laparoscopiccholecystec**3**gmy.*Surgery* 1991;**110**: 769–78.

*. Crist DW, Cadacz TR. Complications of laparoscopic surgery. Surg Clin North Am 1993;73:265-89.

*. Russell JC, Walsh SJ, Reed-Fourquet L, Mattie A, Lynch J. Symptomatic cholelithiasis: a different disease in men? Ann Surg 1998;227:195-200.

*. Muhe E. Long-term follow-up after laparoscopic cholecystectomy. *Endoscopy*, 1992;**24**: 754–8.

*. Staritz M, Ewe K, Meyer zum Buschenfelde KH. Endoscopic papillary dilation for the treatment of common bile duct stones and papillary stenosis.*Endoscopy*,1983;12-15 May GR, Cotton PB,

*.Edmonds SJ, Chong W. Removal of stones from the bile duct at ERCP without sphincterotomy. *Gastrointest. Endosc*.1993;**39**: 749–54.

*.MacMathuna P, White P, Clarke E, Lennon J, Crowe J. Endoscopic sphincteroplasty: a novel and safe alternative to papillotomy in the management of bile duct stones.*Gut*1994;**35**: 127–9.

*.Barker DJP, Gardner MJ, Power C, Hutt MSR. Prevalence of gallstones at necropsy in nine British

towns: a collaborative study3Br. Med. J.1979;2: 1389–92.

Chapter VI Laparocpic Procedures.doc

Chapter VI Laparoscopic Procedures

*.Gracie WA, Ransohoff DF. The natural history of silent gallstones. *N Engl. J. Med.* 1982; **307**: 798–800.

*.Saade C, Bernard D, Morgan S, Tasse D, Rabbat A, Nadeau N. Should cholecystectomy be done en passant for asymptomatic cholelithiasis? *Can. J. Surg.* 1987; **30**: 350–3.

*. Lund J. Surgical indications in cholelithiais: prophylactic cholecystectomy elucidated on the basis of long-term follow up on 526 nonoperated cases. *Ann. Surg.* 1960; **151**: 153–62.

*. Glenn F. Silent gallstones. *Ann. Surg.* 1981; **193**: 251–2.

*. Pickleman J. Controversies in biliary tract surgery. *Can. J. Surg.* 1986; **29**: 429–33.

*. Schwesinger WH, Diehl AK. Changing indications for laparoscopic cholecystectomy. Stones without symptoms and symptoms without stones. *Surg. Clin. North Am.* 1996; **76**: :493–504.

*. Coelho JCU, Vizzoto AO, Salvalaggio PRO, Tolazzi ARD. Laparoscopic cholecystectomy to treat

patients with asymptomatic gallstones. *Dig. Surg.* 2000; **17**: 344–7. 333

*.Soper NJ, Stockmann PT, Dunnegan DL. Laparoscopic cholecystectomy—The new 'Gold standard'? *Arch. Surg*.1992; **127**: 917–23.

*.Yamakawa T. Complications of laparoscopic cholecystectomy —How to prevent bile duct injury— A review of the literature. *Dig. Endosc.* 1994; **6**: 129– 35.

*.MacFadyen BV Jr, Vecchio R, Ricardo AE, Mathis CR. Bile duct injury after laparoscopic cholecystectomy. The United States experience. *Surg. Endosc.* 1998; **12**: 315–21.

*.Patino JF, Quintero GA. Asymptomatic clolelithiasis revisited. *World J. Surg.* 1998; **22**: 1119–24.

*.Hasson HM. Modified instrument and method for laparoscopy. *Am. J. Obstet. Gynecol.* 1971; **110**: 886– 7.

*.Yano H, Okada K, Kinuta M *et al.* Efficacy of absorbable clips compared with metal clips for cystic duct ligation in laparoscopic cholecystectomy. *Surg. Today* 2003; **33**: 18–23.

*.Mouret P. Celioscopic suggery. Evolution or revolution. *Chirurgie* 1990; **116**: 829–33.

Chapter VI Laparocpic Procedures.doc

Chapter VI Laparoscopic Procedures

*. Lowenfels A, Walker A, Althaus D *et al.* Gallstone growth, size and risk of gallbladder cancer: An interracial study. *Int. J. Epidemiol.* 1989; **18**: 50–4.

*. Polk H. Carcinoma and the calcified gallbladder. *Gastroenterology* 1966; **50**: 582–5.

*. Reddick EJ, Olsen DO. Laparoscopic laser cholecystectomy. A comparison with minilap cholecystectomy. *Surg. Endosc.* 1989; **3**: 131–3.

*. Fiorillo MA, Davidson PG, Fiorillo M, D'Anna JA, Sithian Jr N, Silich RJ. 149 laparoscopic cholecystectomies. *Surg. Endosc.* 1996; **10**: 52–6.

*. Narain PK, DeMaria EJ. Initial results of a prospective trial of outpatient laparoscopic cholecystectomy. *Surg. Endosc.* 1997; **11**: 1091–4.

*. Farha GJ, Green BP, Beamer RL. Laparoscopic cholecystectomy in a freestanding outpatient surgery center. *J. Laparoendosc. Surg.* 1994; **4**: 291–4.

*. Zegarra II RF, Saba AK, Peschiera JL. Outpatient laparoscopic cholecystectomy: Safe and cost effective? *Surg. Laparosc. Endosc.* 1997; **7**: 487–90.

*. Mjaland O, Raeder J, Aasboe V, Trondsen E, Buanes T. Outpatient laparoscopic cholecystectomy. *Br. J. Surg.* 1997; **84**: 958–61.

*. Barlett DL, Fong Y, Fortner JG, Brennan MF, Blumgart LH. Long-term results after resection for gallbladder cancer. *Ann. Surg.* 1996; **224**: 639–46.

*. Box JC, Edge SB. Laparoscopic cholecystectomy and unsuspected gallbladder carcinoma. *Semi Surg. Oncol.* 1999; **16**: 327–31.

*. Gagner M, Rossi RL. Radical operations for carcinoma of the gallbladder: present status in North America. *World J. Surg.* 1991; **15**: 344–7.

*. Copher JC, Roger JJ, Dalton ML. Trocar-site metastasis following laparoscopic cholecystectomy for unsuspected carcinoma of the gallbladder. *Surg. Endosc.* 1995; **9**: 348–50.

*. Piehler JM, Crichlow RW. Primary carcinoma of the gallbladder. *Surg. Gynecol. Obstet.* 1978; **147**: 929–42.

*. Barie P, Fischer E. Acute acalculous cholecystitis. *J. Am. Coll. Surg.* 1995; **180**: 232–44.

*. Diehl AK. Gallstone size and the risk of gallbladder cancer. *JAMA* 1983; **250**: 2323–6.

Chapter VI Laparocpic Procedures.doc

Chapter VI Laparoscopic Procedures

*. Saunders CJ, Leary BF, Wolfe BM. Is outpatient laparoscopic cholecystectomy wise? *Surg. Endosc.* 1995; **9**: 1263–8.

*. Michaloliakou C, Chung F, Sharma S. Preoperative multimodal analgesia facilitates recovery after ambulatory laparoscopic cholecystectomy. *Anesth. Analg.* 1996; **82**: 44–51.

*. Randel GI, Levy L, Kothary SP, Pandit SK. Propofol versus thiamylal-enflurane anesthesia for outpatient laparoscopy. *J. Clin. Anesth.* 1992; **4**: 185– 9.

*. Ding Y, Fredman B, White PF. Recovery following outpatient anesthesia: Use of enflurane versus propofol. *J. Clin. Anesth.* 1993; **5**: 447–50.

*. Snellen FT, Vanacker B, Van Aken H. Propofolnitrous oxide versus thiopental sodium-isofluranenitrous oxide for strabismus surgery in children. *J. Clin. Anesth.* 1993; **5**: 37–41.

*. Prasad A, Foley RJE. Day case laparoscopic cholecystectomy: A safe and cost effective procedure. *Eur. J. Surg.* 1996; **162**: 43–6.

*. Commonwealth Department of Health and Aged Care. *Report on the National Hospital Cost Data Collection on the Public and Private Sectors, Round 4* (1999–2000). Canberra: Commonwealth,Department of Health and Aged Care in conjunction with the States and Territories, 2001. *. Willsher PC, Urbach G, Cole D, Schumacher S, Litwin DEM. Outpatient laparoscopic surgery. *Aust. N.Z. J. Surg.* 1998; **68**: 769–73.

*. Voitk AJ. Outpatient cholecystectomy. *J* .*Laparoendosc. Surg.* 1996; **6**: 79–81.

*. Smith R, Kolyn D, Pace R. Outpatient laparoscopic cholecystectomy. *HPB Surg.* 1994; **7**: 261–4.

*. Stephenson BM, Callander C, Sage M, Vellacott KD. Feasibility of 'day case' laparoscopic cholecystectomy. *Ann. R. Coll. Surg. Engl.* 1993; **75**: 249–51.

*. Arregui ME, Davis CJ, Arkush A, Nagan RF. In selected patients outpatient laparoscopic cholecystectomy is safe and significantly reduces

hospitalization charges. *Surg. Laparosc. Endosc.* 1991; **1**: 240–5.

*. Taylor E, Gaw F, Kennedy C. Outpatient laparoscopic cholecystectomy feasibility. *J. Laparoendosc. Surg.* 1996; **6**: 73–7.

*. Lam D, Miranda R, Hom SJ. Laparoscopic cholecystectomy as an outpatient procedure. *J. Am. Coll. Surg.* 1997; **185**: 152–5.

Color Atlas of Laparoscopy

Color Atlas of Laparoscopy

Chapter VI Laparocpic Procedures.doc

Chapter VI Laparoscopic Procedures

10. Lai PBS, Kwong KH, Leung KL *et al.* Randomised trial of early versus delayed laparoscopic cholecystectomy for acute cholecystitis.*Br. J. Surg.* 1998 **,85**: 764–7.

*. Lo CM, Liu CL, Fan ST, Lai ECS, Wong J. Prospective randomized study of early versus delayed laparoscopic cholecystectomy for acute cholecystitis. *Ann. Surg.* 1998;**227**: 461–7.

*. Cuschieri A, Dunois F, Mouiel J *et al.*,The European experience with laparascopic cholecystectomy. *Am. J. Surg*.1991;**161**385–7.

*. Bender JS, Zenilman ME. Immediate laparoscopic cholecystectomy as definitive therapy for acute cholecystitis. *Surg. Endosc*.1995;**9**: 1081–4.

*. Eldar S, Sabo E, Nash E, Abrahamson J, Matter I. Laparoscopic cholecystectomy for acute cholecystitis: prospective trial. *WorldJ. Surg*. 1997;**21**: 540–5.

*. Pellegrini CA. Surgery for gallstone pancreatitis. *Am. J. Surg.*1993;**165**: 515–18.

*. Boyce HW. Laparoscopy. In: Schiff L, Schiff ER, editors. Diseases of the liver. Philadelphia: JB Lippincott 1982; 333- 48.

*. Berci G, Cuschieri A. Practical laparoscopy. London: Bailliere Tindall; 1986. *. Friedman GD. Natural history of asymptomatic and symptomatic gallstones.,*Am. J. Surg.* 1993;**165**: 399–404.

*. Fowkes FG, Gunn AA. The management of acute cholecystitis and its hospital cost.*Br. J. Surg*.1980;**67**: 613–17.

*. Kiviluoto T, Sirén J, Luukkonen P, Kivilaakso E. Randomised trial of laparoscopic versus open cholecystectomy for acute and gangrenous cholecystitis.*Lancet*,1998;**351**: 321–5.

*. Kennedy C, Gaw F, Brown C, Taylor E. The impact of state approval requirements on elective cholecystectomy patients. *Am.Surg*.1995;**61**: 865–7.

*. Cheruvu CV, Eyre-Brook IA. Consequences of prolonged wait before gallbladder surgery.*Ann. R. Coll. Surg. Engl.*2002;**84**:202.

*. Nordberg M, Keskimani I, Emminki E. Is there a relation between waiting-list length and surgery rate? *Int. J. HealthPlann. Manage*.1994;,**9** 259–65.8.

*.Burnett W. The management of acute cholecystitis. *Aust. N. Z. J.Surg.*1973;**41**: 25–30.

*. du Plessis DJ, Jerskey J. The management of acute cholecystitis.*Surg. Clin. North Am.*1973;**53**: 1071–7.

Chapter VII aparocepic Procedures.doc Chapter VII aparoscopic Procedures

*. Stell DA, Carter CR, Stewart I, Anderson J. Prospective comparison of laparoscopy, ultrasonography and computed tomography in the staging of gastric cancer. Br J Surg 1996;83:126-62.

*. Reddy KR, Levi J, Livingstone A, Jeffers L, Molina E, Kligerman S, et al. Experience with staging laparoscopy inpancreatic cancer. Gastrointest Endosc 1999;49:498-503.

*. Nord HJ. Biopsy diagnosis of cirrhosis: blind percutaneous versus guided direct vision techniques-a review. Gastrointest Endosc 1982:28:102-4.

*. Poniachik J, Bernstein DE, Reddy KR, Jeffers LJ, Coelho-Little ME, Civantos F, et al. The role of laparoscopy in the diagnosis of cirrhosis. Gastrointest Endosc 1996;43:568-71.

*. Reddy KR, DiPrima RE, Raskin JB, Jeffers LJ, Phillips RS, Manten HD, et al. Tuberculous peritonitis: laparoscopic diagnosis of an uncommon disease in the United States. Gastrointest Endosc 1988;34:422-6.

*. Henning H. Value of laparoscopy in investigating fever of unexplained origin. Endoscopy 1992;24:687-8.

*. Mansi D, Savarino V, Picciotto A, Testa R, Canepa A, Dodero M, et al. Comparison between laparoscopy, ultrasonography and computed tomography in widespread and localized liver disease. Gastrointest Endosc 1982;28:83-5.

*. Gandolfi L, Rossi A, Leo P, Solmi L, Muratori R. Indications for laparoscopy before and after the introduction of ultrasonography. Gastrointest Endosc 1985;31:1-3.

*. Nord HJ, Brady PG. Endoscopic diagnosis and therapy of hepatocellular carcinoma. Endoscopy 1993:25:126-30.

*. Brady PG, Goldschmid S, Chappel G, Slone FL, Boyd WP. A comparison of biopsy techniques on suspected focal liver disease. Gastrointest Endosc 1987;33:289-92.

*. Ido K, Nakazawa Y, Isoda N, Kawamoto C, Nagamine N, Ono K, et al. The role of laparoscopic US and laparoscopic USguided aspiration biopsy in the diagnosis of multicentric hepatocellular carcinoma. Gastrointest Endosc 1999;5:523-6.

*. Van Dijkum EJM, de Wit LTH, van Delden OM, Rauws EA, van Lanschot JJ, Obertop H, et al. The efficacy of laparoscopic staging in patients with upper gastrointestinal tumors. Cancer 1997;79:1315-9.

Color Atlas of Laparoscopy	Color Atlas of Laparoscopy
Chapter VI Laparocpic Procedures.doc	Chapter VI Laparoscopic Procedures

*. Jeffers LJ, Alzate J, Reddy RK, et al. Laparoscopic findings in AIDS and ARC patients. Gastrointest Endosc 1991;37:267.

Chapter VII Complicaions.doc

Chapter VII Complicaions.doc

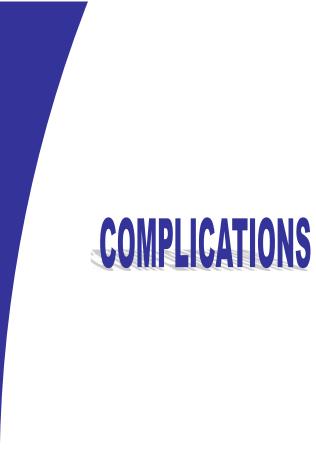

Chapter VII Complicaions.doc

Chapter VII Complicaions.doc

7.1.3: Biliary

A study of misadventure data relating to laparoscopic surgery shows that the injury most frequently associated with the procedure is damage to the con**345**n bile duct, followed by perforation of the small bowel and perforation of

the colon. Injuries occur most often during gall bladder operations, with exploratory laparoscopy coming second. The data are contained in a report from the Physicians Insurers Association of America, which draws on information from 19 medical insurance companies, including the Medical Defence Union, under a data sharing project. Fifteen companies are from the United States and four are from Canada, the United Kingdom, and the Republic of Ireland.

Failure to identify the injury once it occurred was a key factor in the severity of the outcome. In over two thirds of the incidents examined, the injury was not identified until some time after the conclusion of the procedure. In some cases that delay led to serious complications, such as peritonitis and sepsis.

Cholecystectomy injuries were not recognised before the conclusion of the surgery in 83% of claims. Injuries that were recognised tended to be vascular in nature, whereas visceral injuries causing complications were more likely to remain unrecognised until after the end of surgery. Laparoscopy inexperienced hand has no significant complications

7.1; INTRAOPERATIVE COMPLICATIONS

7.1.1; Cardiovasular

* . Hypotension

From decreased venous return, could be avoided by maintaining intraabdominal pressure during the procedure below 15mmHg

* .Arrhythmias ; occur in quarter to half of the patients, could be avoided by maintaining intraabdominal pressure during the procedure below 15mmHg

7.1.2: Pulmonary

* Hypoxemia

Occur in procedures need head down and extra insufflation of the peritoneum

* Hypercarbia

Due to ventilation-perfusion mismatch absorption of CO_2 , could be avoided by monitoring partial pressure of CO_2 in the blood and respiratory gas of the patient by capnogram

* Aspiration

Could be avoided by cuffed endotracheal tube

Chapter VII Complicaions.doc

Chapter VII Complicaions.doc

duct anatomy, and recognition of injury may be delayed

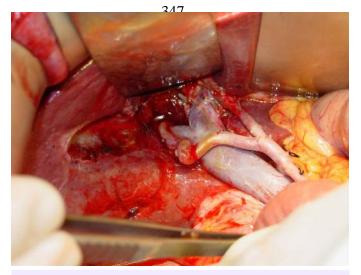

7.1: Repaired right hepatic duct

Classification of the biliary tract injuries, during. laparoscopic

Types A–E injuries are illustrated. Type E injuries are subdivided according to the Bismuth classification.21 Type A injuries originate from small bile ducts that are entered in the liver bed or from the cystic duct. Difficulty in visualising the anatomical structures during laparoscopic surgery was a contributing factor to these types of adverse incident. Trocars were the most common type of device causing injury. 346

Early reports indicated that the laparoscopic bile duct injury rate could be substantially higher than that seen with open cholecystectomy. Later reports, however, recorded improvements, most bile duct injury rates now being comparable to that expected with open cholecystectomy. Vascular and bowel injury can occur during placement of gas insufflation needles or access ports. Death or severe morbidity may result from the subsequent blood loss, gas embolism, or sepsis. The incidence of vascular and bowel injuries and gas embolisation can be minimised by techniques avoiding needle placement in the direction of major vascular structures and by the use of open port introduction techniques such as Hasson's cannula.

7.1.3.1: Common Bile Duct Injury

Ranges from 0.3-0.5%, the true incidence is probably higher . injury usually occurs during early experience of the operator ,risk of injury increases if the is difficulty in identifying the bile Chapter VII Complicaions.doc

Chapter VII Complicaions.doc

Types B and C injuries almost always involve aberrant right hepatic ducts. Types A, C, D and some type E injuries may cause bilomas or fistulas.

Type B and other type E injuites occlude the biliary tree and bilomas do not occur. (After Strasberg et al.,1 with permission.)

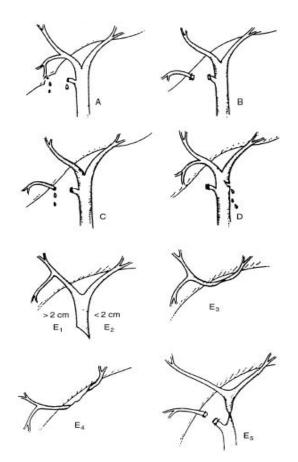

Incidence of Iatrogenic **GBD** injury is ., \\. and .,.o./. during open and laparoscopic cholecystectomy respectively

* Visual psychological studies has shown that laparoscopic surgeon works on snap interpretation by brain and success or disaster depends on whether snaps are right or wrong

* Snap interpretation will be wrong if there is:

- *1*. Eye ball degradation
- 2. Lack of Initial identification and memory of key structure to the point of absolute certainty.
- 3. Most important technical error is hilar bleeding and frantic attempts are made to control bleeding by electrosurgery.

To avoid injuries we must follow golden rules of cholecystectomy, one of these is exploration of Callots triangle before cutting any tissue >

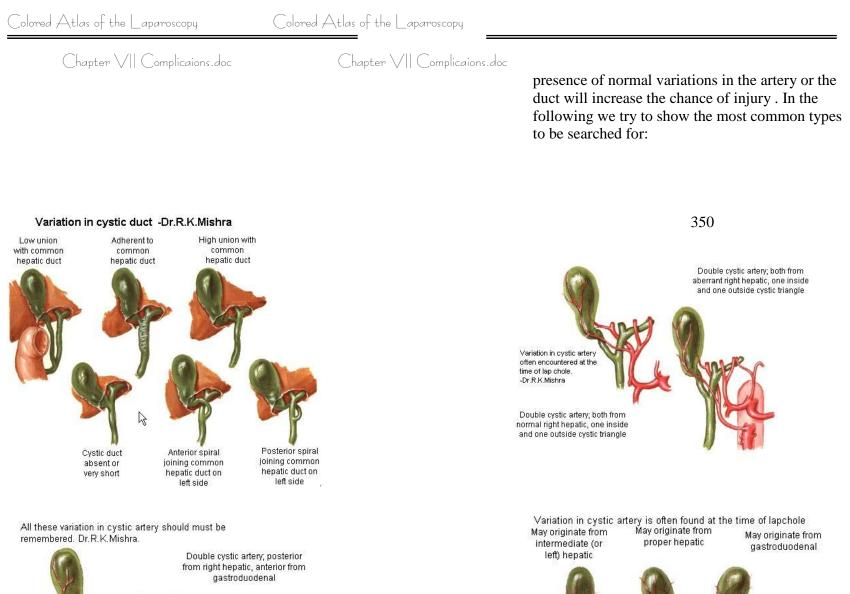

Double cystic artery; both

from normal right hepatic

in cystic triangle

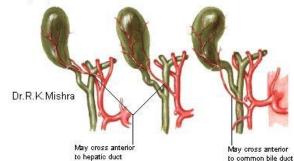

$\mathsf{Chapter} \bigvee || \mathsf{Complications.doc}$

Chapter VII Complicaions.doc

during LC. Whenever possible all spilled gallstones should be retrieved. However, if this is not possible, irrigation of the surgical area together with a short course of oral antibiotics seems to be effective in preventing potential complications.

7.1.4: Others³⁵³

* Subcutaneous Emphysema Avoided by right insertion of Veress needle

* Bilateral eye hemorrhage

To our knowledge, this is the first case reporting a bilateral eye hemorrhage. This fact seems to confirm that the main cause involved is an increase in venous blood pressure due to carbon dioxide insufflation. The other causes such as hypercarbia (during peritoneal

resorption), sevoflurane (which reduces intraocular pressure known to increase the risk of intraocular Vascular rupture) are probably of a lesser importance. This postoperative complication is probably underestimated,

because only a macular obstruction is symptomatic. The recovery is frequently complete from a few days to a few months .

7.1.3.2: Fall of gall stones

During difficult operations, the gallbladder may be inadvertently entered and stones spilled into the peritoneal cavity. Once gallbladder puncture has occurred and stones are lost then some are usually irretrievable, but it may be better to extract all the remaining stones into a bag before proceeding. In order to reduce the missing of stones. Stones left in the abdomen usually give no trouble.

Gallbladder perforation during laparoscopic cholecystectomy (LC) occurs in up to 40% of patients. Gallbladder perforation may result in spillage of bile and gallstones. If the spilled gallstones cannot be cleared from the peritoneal cavity, excessive effort to find and retrieve the stone or conversion to the open approach is not recommended because many clinical and experimental studies have shown minimal or no harm

Gallbladder perforation with spillage of bile and gallstones is to be expected in some patients

Chapter VII Complicaions.doc

Chapter VII Complicaions.doc

7.2.3: Wound infection

The incidence of surgical infections after laparoscopic cholecystectomy is reported to be <2%, because of the minimal trauma due to this approach.

355

7.2: POST-OPERATIVE **COMPLICATIONS**

7.2.1: Port site hernia

There reported cases specially when the periumbilical port site overstretched in help of gallbladder extraction

The fascial defect of 10mm trocar not needs closure. on theoretical grounds alone we cannot see the closure of 1 cm defect 354

7.2.2: Ecchymoses of the abdominal wall

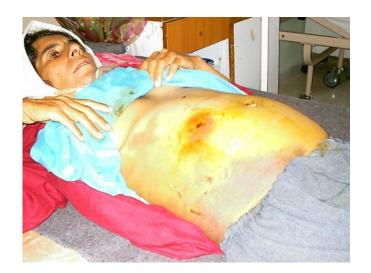

Colored Atlas of the Laparoscopy

Chapter VII Complicaions.doc

Chapter VII Complicaions.doc

relevant problem? A retrospective analysis of 10174 laparoscopic cholecystectomies. Surg Endosc 1998;12:305–309.

*. Memon MA, Deeik RK, Maffi RT, et al. The outcome of unretrieved gallstones in the peritoneal cavity during laparoscopic cholecystectomy. Surg Endosc 1999;13:848–857.

* Sarac AM, Cingi A, Yegen C, et al. Laparoskopik kolesistektomi sirasinda karin icinde kalan taslar. Endoskopik Laparoskopik ve Minimal

Invaziv Cerrahi Dergisi 1296;3:139-143

*. Welch N, Hinder RA, Fitzgibbons RJ, et al. Gallstones in the peritoneal cavity. A clinical and experimental study. Surg Laparosc Endosc 1991;1:246 –247.

*. Gretschel S, Engelman C, Estevez-Schwartz L, et al. Wolf in sheep's clothing: Spilled gallstones can cause severe complications after endoscopic surgery. Surg Endosc 2001;15:98.

*. Galizia G, Lieto E, Castellano P, et al. Retroperitoneal abscess after retained gallstones during laparoscopic cholecystectomy. Surg Laparosc Endosc Percutan Tech 2000;10:93–98.

KEY REFFERE[%]CES

*. Stow PJ. Retinal haemorrhage following laparoscopy. *Anaesthesia* 1986: **41**: 965–966.

*. Robert YCA, Dekker PW, Battig U, Kochli OR, Alon E. Measurement of intraocular pressure during laparoscopy and its relationship to central venous pressure. *J Am Assoc Gynecol Laparosc* 1998: **5**: 125–128.

*. Bolder PM, Norton ML. Retinal hemorrhage following anesthesia. *Anesthesiology* 1984: **61**: 595–597.

*. Schafer M, Suter C, Klaiber CH, et al. Spilled gallstones after laparoscopic cholecystectomy: A

Chapter VII Complicaions.doc cholecystectomy. J. Am. Coll. Surg. 1995; 180: 101-25.

*. Bernard HR, Hartman TW. Complications after laparoscopic cholecystectomy. Am. J. Surg. 1993; **165**: 533–5.

*. Orlando III R, Russell JC, Lynch J, Mattie A. Laparoscopic cholecystectomy. Arch. Surg. 1993; **128**: 494–9.

*. Shea JA, Healey MJ, Berlin JA et al. Mortality and complications associated with laparoscopic cholecystectomy. Ann. Surg. 1996;224: 609-20.

*. Fletcher DR, Hobbs MSG, Tan P et al. Complications of cholecystectomy: Risks of the laparoscopic approach and protective effects of operative cholangiography. Ann. Surg. 1999;229:449-57.

*. The Southern Surgeons Club. A prospective analysis of 1518 laparoscopic cholecystectomies. N. Engl. J. Med. 1991; 324: 1073-8.

*. Fletcher DR. Biliary injury at laparoscopic cholecystectomy: Recognition and prevention. Aust. N.Z. J. Surg. 1993; 63: 673-7.

*. Steerman PH. Delayed peritoneal-cutaneous sinus from unretrieved gallstones. Surg Laparosc Endosc 1994;4:452-453.

*. Huynh T, Mercer D. Early postoperative small bowel obstruction caused by spilled gallstones during laparoscopic cholecystectomy. Surgery 1996;119:352-353.

*. Csendes A, Burdiles P, Maluenda F, et al. Simultaneous bacteriologic assessment of bile from gallbladder and common bile duct in control subjects and patients with gallstones and common duct stones. Arch Surg 1996;13:389 - 394.

*. Zamir G, Lyass S, Pertsemtigis D, et al. The fate of the droppedgallstones during laparoscopic cholecystectomy. Surg Endosc 1999;13:68-70.

*. Brockmann JG, Kocher T, Senniger NJ, et al. Complications due to gallstones lost during laparoscopic cholecystectomy. Surg Endosc 2002;16:1226-1232.

*. Agalar F, Sayek I, Agalar C, et al. Factors that may increase morbidity in a model of intraabdominal contamination caused by gallstones lost in the peritoneal cavity. Eur J Surg 1997;163:909-914.

*. Strasberg SM, Hertl M, Soper NJ. An analysis of the problem of biliary injury during laparoscopic

Chapter VII Complicaions.doc

Chapter VII Complicaions.doc Chapter VII Complicaions.doc

*. Woods MS, Traverso LW, Kozarek RA et al. Biliary tract complications of laparoscopic cholecystectomy are detected more frequently with routine intraoperative cholangiography. Surg. Endosc. 1995; **9**: 1076–80.

*. Cuschieri A, Shimi S, Banting S et al. Intraoperative cholangiography during laparoscopic cholecystectomy. Surg. Endosc. 1994; 8: 302-5.

*. Blumgart LH, Kelley CJ, Benjamin IS. Benign bile duct stricture following cholecystectomy: Critical factors in management. Br. J. Surg. 1984; 71: 836–43.

*. Beaty D. The Naked Pilot. The Human Factor in Aircraft Accidents. Shrewsbury: Airlife Publishing, 1995.

*. Reason J. Human error: Models and management. BMJ 2000; 320: 768-70.

*. Hugh TB, Kelly MD, Mekisic A. Rouviere's sulcus: A useful landmark in laparoscopic cholecystectomy. Br. J. Surg. 1997; 84: 1253-4.

*. Bismuth H. Postoperative Strictures. In: Blumgart LH (ed.) The biliary tract V. Edinburgh: Churchill Livingstone, 1982; 209-218.

*. Hunter JG. Avoidance of bile duct injury during laparoscopic cholecystectomy. Am. J. Surg. 1991; **162**: 71–3.

*. Richardson AJ, Brancatisano R, Avramovic J et al. Injuries to thebile duct resulting from laparoscopic cholecystectomy. Aust. N.Z. J. Surg. 1993; 63: 684-9.

*. Andren-Sandberg A, Alinder G, Bengmark S. Accidental lesions of the common bile duct at cholecystectomy. Ann. Surg. 1985; 201: 328-32.

*. Barkun JS, Fried GM, Barkun AN et al. Cholecystectomy without operative cholangiography. Ann. Surg. 1993; 218: 371-9.

*. Taylor OM, Sedman PC, Mancey Jones B et al. Laparoscopic cholecystectomy without operative cholangiogram: 2038 cases over a 5-year period in two district general hospitals. Ann. R. Coll. Surg. 1997; **79**: 376–80.

*. Wright KD, Wellwood JM. Bile duct injury during laparoscopic cholecystectomy without operative cholangiography. Br. J. Surg. 1998; 85: 191-4.

*. Carroll BJ, Friedman RL, Liberman MA, Phillips EH. Routine cholangiography reduces sequelae of common bile duct injuries. Surg. Endosc. 1996; 10: 1194–7.

Colored Atlas of the Laparoscopy Colored Atlas of the Laparoscopy

Chapter VII Complicaions.doc

Chapter VII Complicaions.doc

*. National Institutes of Health. Consensus development statement on gallstones and la paroscopic cholecystectomy. Am J Surg 1993;165:390-6.

*. Grimaldi CH, Nelson RG, Pettitt DJ, Sampliner RE, Bennett PH, Knowler WC. Increased mortality with gallstone disease: results of a 10 year population based survey in Prima Indians. Ann Intern Med 1993;118:185-90

*. Hanis CL, Hewett-Emmett D, Kubrusly LF, Maklad MN, Douglas TC, Mueller WH, et al. An ultrasound survey of gall bladder disease among Mexican Americans in Starr County, Texas: frequencies and risk factors. Ethn dis 1993;3:32-43.

*. Etspuler HK, Asper R3 Wild JA, Hardmeier T. Analysis and epidemiology of gallstones in deceased and autopsied patients of the Thurgau canton. Ther Umsch 1993;50:535-40.

*. Schibamoto Y, Shibata K, Tsukie E. Etiology of cholelithiasis. Nippon Rinsho 1993;51:1731-6.

*. Mets TF. The disease pattern of elderly patients in Rwanda. J Trop Med Hyg 1993;96:291-300.

*. Honda A, Yoshida T, Tanaka N, Matsuzaki Y, He B, Osuga T, et al. Hepatic cholestrol and bile acid

*. Thudicum JLW . Part 1: historical introduction. In: Robinson JO, ed. Silvergirl's surgery: biliary tract. Austin, Texas: Silvergirl, 1985:4-13.

*. Gordon-Taylor G. On gallstones and their sufferers. Br J Surg 1937;25:241-51.

*. Petit JL. On tumours formed by bile retained in the gallbladder which have often been mistaken for abscesses in the liver. Memoires de l'Academie Royale de Chirurgie 1743;1:155-87.

*. Thorwald J. The triumph of surgery. London: Thames and Hudson, 1960:152.

*. Thudicum JLW . On the pathology and treatment of gallstones. Br Med 1859;ii:935.

*. Bobbs JS. Case of lithotomy of the gall-bladder. Transactions of the Indiana State Medical Society 1868;18:10.

*. Langenbuch C. A case of extirpation of the gallbladder for chronic cholecystitis. Cure. Berlin Klinische Wochenschrift 1882;19:725.

*. Heaton KW, Braddon FEM, Mountford RA, Hughes AO, Ernrnett PM. Symptomatic and silent stones in the community. Gut 1991;32:316-20.

Chapter VII Complicaions.doc

Chapter VII Complicaions.doc

*. Ahmed AF, Osman AK, Bustami AB, Aldirwish S, Bashir S. A pilot study of diet and gallstone formation in young Saudi women. Journal of the Royal Society of Health 1993;113:57-9.

*. Moermam CJ, Lagerwaard FJ, Bueno-de-Mesquita HB, Van Dalen A, Van Leeuwen MS, Schrover PA. Gallstone size and the risk of gallbladder cancer. Scand J Gastroenterol 1993;28:482-6.

*. Everhart JE. Contributions of obesity and weight loss to gallstone disease. Ann Intern Med 1993;119:1029-35.

*. Shiftman ML, Shamburek RD, Schwartz CC, Sugerman HJ, Kellum JM, Moore EW. Gallbladder mucin, arachidonic acid, and bile lipids in patients

who develop gallstones during weight reduction. Gastroenterology 1993; **1565** 1200-8.

*. Little JM, Avramovic J. Gallstone formation after major abdominal surgery. Lancet 1991;337:1135-7.

*. Heaton KW, Emmett PM, Symes CL, Braddon FE. An explanation for gallstones in normal weight women: slow intestinal transit. Lancet 1993;341:8-10.

*. Carey MC. Pathogenesis of gallstones. Am J Surg 1993;165:410-9. [Medline] 30. Gibney EJ. Asymptomatic gallstones. Br J Surg 1990;77:368-72.

synthesis in Japanese patients with cholesterol gallstones. Gastroenterol Jpn 1993;28:406-14.

*. Carey MC. Pathogenesis of gallstones. Am J Surg 1993;165:410-9

*. Hatsushika S, Tazuma S, Kajiyama G. Nucleation time and fatty acid composition of lecithin in human gallbladder bile. Scand J Gastroenterol 1993;28:131-6.

*. Ohya T, Schwazendrube J, Busch N, Gresky S, Chandler K, Takabayashi A, et al. Isolation of human glycoprotein inhibitor of cholesterol crystallisation. Gastroenterology 1993;104:527-38.

*. Simon JA. Ascorbic acid and cholesterol gallstones. Med Hypotheses 1993;40:81-4.

*. Chijiiwa K, Hirota I, Noshiro H. High vesicular cholesterol and protein in bile appassociated with formation of cholesterol but not pigment gallstones. Dig Dis Sci 1993;38:161-6.

*. Upadhya GA, Harvey PR, Strasgerg SM. Effect of human immunoglobulins on the nucleation of cholesterol. J Biol Chem 1993;268:5193-200.

*. Sasaki H, Tazuma S, Kajiyama G. Effects of 16, 16-dimethyl prostaglandin E2 on biliary mucous glycoprotein and gallstone formation in guinea pigs. Scand J Gastroenterol 1993;28:495-9.

Colored Atlas of the Laparoscopy

Chapter VII Complicaions.doc

Chapter VII Complicaions.doc *. Mori T, Shimono K, Moriyama S, Ikeda T, Umegae S, Nagata N. The efficacy of extracorporeal shock wave lithotripsy on single dense calcified gallstones according to computed tomography. Surg Today 1993;23:387-9.

*. Vellar ID, Desmond PV, Pritchard CP, Banting SW, Salomon KL, Vellar D, et al. Extracorporeal shock wave lithotripsy combined with litholytic therapy in the treatment of patients with symptomatic gallstones--the Melbourne experience. Med J Aust 1993;158:94-7.

*. Moody FG. Lithotripsy in the treatment of biliary stones. Am J Surg 1993;165:479-82.

*. Nahrwold DL. Gallstone lithotripsy. Am J Surg 1993;165:431-4. [Medline] 42. Goldschmid S, Brady PG. Approaches to the management of cholelithiasis for the medical consultant. Med Clin North Am 1993;77:413-26.

*. Ranshoff DF, Gracie WA. Treatment of gallstones. Ann Intern Med 1993;119:606-19. 44. Aucott JN, Cooper GS, Bloom AD, Aaron DC. Management of gallstones in diabetic patients. Arch Intern Med 1993;153:1053-8.

*. Friedman GD. The natural history of asymptomatic and symptomatic gallstones. Am J Surg 1993:165:399-404.

*. Lund J. Surgical indications in cholelithiasis: prophylactic cholecystectomy elucidated on the basis of long term follow up on 526 non-operated cases. Ann Surg 1960;151:153-62.

*. Neoptolemos JP, Bouchier IAD. Cholecystitis and choledocholithiasis. In: Bouchier IAD, Allan RN, Hodgson NJF, Keighly MRB, eds. Gastroenterology: clinical science and practice. London: W B Saunders, 1993:1732-64.

*.Swobodik W. Does drug induced litholysis still have a place in treatment of gallstones? Ther Umsch 1993;50:564-9.35.

*.choenfield LJ, Marks JW. Oral and contact dissolution of gallstones. Am J Surg 1993;165:427-30.

*. Agarwal DK, Choudhuri G, Kumar J. Chemical nature and distribution of calcium compounds in radiolucent gallstones. Scand J Gastroenterol 1993;28:613-6.

*. Fu XB. Computed X ray tomography in predicting the efficacy of oral cholelitholysis with bile acids. Chin Med J Engl 1993;106:734-8.

Colored Atlas of the Laparoscopy Colored Atlas of the Laparoscopy

Chapter VII Complications.doc

Chapter VII Complicaions.doc

cancer and anomalous union of the pancreaticobiliary ductal system. Hepatogastroenterology 1993;40:56-60.

*. Heuer GJ. The factors leading to death in operations upon the gallbladder and bile ducts. Ann Surg 1934;99:881.

*. McSherry CK, Glenn F. The incidence and causes of death following surgery for non- malignant biliary tract disease. Ann Surg 1980;191:271-5.

*. McSherry CK. Cholecystectomy: the gold standard. Am J Surg 1989;158:174-8.

*. Neoptolemos JP, Carr-Locke DL, London NJ, Bailey IA, James D, Fossard DP. Controlled trial of urgent endoscopic retrograde

cholangiopancreatographgand endoscopic sphincterotomy versus conservative treatment for acute pancreatitis due to gallstones. Lancet 1988;ii:979-83.

*.55. Johnson CD. Timing of intervention in acute pancreatitis. Postgrad Med J 1993;69:509-15.

*. Runzi M, Saluja A, Lerch MM, Dawra R, Nishino H, Steer ML. Early ductal decompression prevents the progression of biliary pancreatitis: an experimental

*. Lowell JA, Sratta RJ, Taylor RJ, Bynon JS, Larsen JL, Nelson NL. Cholelithiasis in pancreas and kidney transplant recipients with diabetes. Surgery 1993;114:858-63.

*. Delorio T, Thompson A, Larson GM, Bentley FR, Miller F. Laparoscopic surgery in transplant patients. Surg Endosc 1993;7:404-7.

*. Duarte I, Llanos O, Domke H, Harz C, Valdivesco V. Metaplasia and precursor lesions of gallbladder carcinoma. Frequency, distribution, and probability of detection in routine histologic samples. Cancer 1993;72:1878-84.

*. Funabiki T, Matsumoto S, Tsukada N, Kimura T,

Yoshizaki S, Horibe Y. A patients with early gallbladder cancer derived from a Rokitansky-Aschoff sinus. Surg Today 1993;23:350-5.

*. Cjijiiwa K, Ichimiya H, Kuroki S, Koga A, Nakayama F. Late development of cholangiocarcinoma after the treatment of hepatolithiasis. Surg Gynecol Obstet 1993;177:279-82.

*. Mori K, Nagakawa T, Ohta T, Nakano T, Kayahara M, Kanno M, et al. Association between gallbladder

Chapter VII Complicaions.doc

Chapter VII Complicaions.doc

*. Teratola SO, Lillemoe KD, Malloy PC, Osterman FA Jr. Percutaneous removal of "dropped" gallstones after laparoscopic cholecystectomy. Radiology 1993;188:419-21.

*. Stewart J, Cuschieri A. Adverse consequences of cystic duct closure by clips. Minimally Invasive Therapy 1994;3:153-7. 66.

*.Clair DG, Lautz DB, Brooks DC. Rapid development of umbilical metastases after laparoscopic cholecystectomy for unsuspected gallbladder carcinoma. Surgery 1993;113:355-8.

*. Nally C, Preshaw RM. Tumour implantation at umbilicus after laparoscopic cholecystectomy for unsuspected gallbladder carcinoma. Can J Surg 1994;37:243-4.

*. Diehi AK, Westwick 371 Badgett RG, Sugarek NJ, Todd KH. Clinical and sociocultural determinants of gallstone treatment. Am J Med Sci 1993;305:383-6.

*. Valdivieso V, Covarrubias C, Siegel F, Cruz F. Pregnancy and cholelithiasis: pathogenesis and natural course of gallstones diagnosed in early puerperium. Hepatology 1993;17:1-4.

*. Giangrande M, Russo F, Coviello A, Trentadue R, Dimasi M, Guerra V, DiLeo A, Calculi and sludge in

study in the opossum. Gastroenterology 1993;105:157-64.

*. Andren-Sandberg A, Alinder G, Bengmark S. Accidental lesions of the common bile duct at cholecystectomy. Pre and postoperative factors of importance. Ann Surg 1985;201:2328-32.

*. Hermann RE. A plea for a safer technique of cholecystectomy. Surgery 1976;79:609-11.

*. Strasberg SM, Clavien PA. Overview of therapeutic modalities for gallstone diseases. Am J Surg 1993;165:420-6.

*. Suc B, Fontes-Dislaire I, Fourtanier G, Escat J. 3606 Cholecystectomies under celioscopy. The register of the French Society of Digestive Surgery. Ann Chir 1992;46:219-26.

*. Hardy KJ, Miller H, Fletcher **37R**, Jones RM, Shulkes A, McNeil JJ. An evaluation of laparoscopic versus open cholecystectomy. Med J Aust 1994;160:58-62.

*. Tursi JP, Reddy UM, Huggins G. Cholelithiasis of the ovary. Obstet Gynecol 1993;82(pt 2, suppl):653-4. 63. Downie GH, Robbins MK, Souza JJ, Paradowski LJ. Cholelithoptysis. A complication following laparoscopic cholecystectomy. Chest 1993;103:616-7. Chapter VII Complicaions.doc

Chapter VII Complicaions.doc

the gallbladder during pregnancy. Minerva Ginecol 1993;45:159-63.

* I.c. Funnell,P.C. Bornman,Complete common bile duct division at laparoscopic cholecystectomy ; management by percutaneus drainage and endoscopic stenting ,Br. J. Surg,1993,vol.80,1053-1054

* P.R.Guy,D.S. Watkin, Late discharge of stones after laparoscopic cholecystectomy , Br.J. Surg. 1993, vol . 80 1052

*.Jenkins TNP,the burt wound ; a mechanical approach br.J.Sug. 1976;63:873-6

372

Index

Color Atlas of Laparoscopy

ndex

INDEX

INDEA			
Subject	Page number		
adhesions	241,235–239, 193–194		
anesthesia	141,142,151		
antireflux surgery	278-287		
Appendectomy, laparoscopic	245-257		
Appendicitis, diagnostic laparoscopy	195,196		
approach	288–294		
Arrhythmia, diagnostic laparoscopy	143,150		
Ascites, diagnostic laparoscopy	188		
Bile duct injury, leak, laparoscopic	347–352		
camera	34,35		
cholangiography,	113,114		
cholecystectomy	215-234,240-244		
cholecystectomy, complications	245-250		
clip applicators	97,98, 223,225		
complication of peptic ulcer disease	191–193		
complications	243-256,149,150		
creating fundoplication	181		
crural closure	281,283		
diagnostic laparoscopy	183–212		
electrocautery	41,89–96		
endoscopic scissors	83–88		
equipment	34		
fundic mobilization	284		
fundoplication	277–286		
Future developments	125		
Gallbladder	123,190,217,218,233		
Gangrenous Appendix	196		

INDEX	
Subject	Page number
Graspers	68–78
Graspers, endoscopic	68-78
Groin hernia repair, laparoscopic	257-270
Groin, transabdominal preperitoneal	259
Hasson incision, diagnostic	175
Hernia	257–276
Hernioplasty, ventral/incisional,	271–276
Hiatal	281-286
historical perspective	1-30
wound infection	355
inguinal, totally extraperitoneal	67-69
instrumentation	45–46,166
insufflators	45
Irrigation devices	47,48
laparoscopic cholecystectomy	215,240
Laparoscopic hernioplasty	257
laparoscopic instruments	49
laparoscopic technique	161-176,213-306
learning curve	115-125
light source	36
mseh	265,275,276
mobilization of appendix	249-251
monitor	38-40
Nissen fundoplication	277–286
operating instruments	49
operating table	143
patient positioning	143,164,165
patient preparation	143,144,162,163

ndex

Index

INDEX

Subject	Page number
pneumoperitoneum	166–170
preoperative evaluation	162,163,143,144
preperitoneal fascias, anatomy of	260
removing appendix	254,255
Ruptured corpus luteum cyst	199-200
staplers	111
surgical technique	213-306
telescope	37,38,174
trocar placement	170–174
trocar site hernia	354,355
trocars	55-57
using clips	233,234
video equipment	33-36